COMPU. PATHOLOGY • ALLERGY TESTING     DIGITAL WHOLE BODY X-RAYS     DIGITAL 3D SONOGRAPHY     DIGITAL 3D SONOGRAPHY     DIGITAL WHOLE BODY COLOUR DOPPLER     DIGITAL 2-D ECHO WITH COLOUR DOPPLER     E.C.G. • LUNG FUNCTION TEST     MAMMOGRAPHY & BONE MINERAL DENSITOMETRY	COMPUTERISED STRESS TEST     DENTAL     ADVANCED DENTISTRY     PHYSIOTHERAPY     AUDIOMETRY & SPEECH THERAPY     FULL BODY HEALTH CHECK-UPS     CORPORATE HEALTH CHECKUPS	HEALTHCARE
	EP SHETH	Lab No. : LFB7299 *LFB7299*
Referred By Dr : MEDIW Sex : MALE	HEEL Age: 21 Years	Reg. Date : 01-Jun-2024 8:58 am Report Date : 01-Jun-2024 6:04 pm
Collected At : THAKU	R VILLAGE MAIN BRANCH	Print Date : 03-Jun-2024 7:19 pm

#### BIOCHEMISTRY

TEST	RESULT	UNITS	NORMAL VALUES	
Bilirubin Total	0.5	mg %	Upto 1.0mg %	
Blood Urea Nitrogen (BUN)	10.00		5 - 20 mg/dl	
CREATININE	1.14	mg/dl	0.7 - 1.3 mg/dl	
S.G.P.T.	15.0	U/L	Up to 45 U / L	
Bilirubin Direct	0.31	mg %	Upto 0.4 mg %	
Age of the Patient	21	-		
Bilirubin Indirect	0.19	mg %	UPTO 0.8 mg %	
eGFR	86.19	ml/min	-	
eCEP calculation based on MDPD quideli	no 2012			

eGFR calculation based on MDRD guideline 2012 More than 90 ml / min /1.73 Sqm - Normal eGFR

60-89 ml / min / 1.73 Sqm - Mild decrease in eGFR is common in 30% healthy adults .

Suggest reapt testing in 6 to 12 months.

Exclude kidney disease in those at high risk (Diabetes & Hypertension

30-59 ml / min /1.73 Sqm - consistent with modrate chronic kidney disease if confirmed over

three month

Consider nephrology referral if progressive deterioration of more than 20 % for Egfr or creatinine.

15 - 29 ml / min / 1.73 Sqm - Consistent with severe chronic kidney disease . Consider nephrology referral

----- End of Report ------

Printed By : RIYA

Checked By

DILIP

GORAI CENTRE

BORIVALI CENTRE 1ST FLR., YOGI AVENUE, YOGI NAGAR, BORIVALI (W), MUMBAI - 400092. • TEL.: 2899 6565 / 2899 1376 • MOB.: 90222 39301 KANDIVALI CENTRE MAHAVIR SURYADARSHAN SOC., SATYANAGAR RD., MAHAVIR NAGAR, KANDIVALI (W), MUMBAI - 67. • TEL.: 2868 0090 / 6522 6565 / 2869 7808 • MOB.: 90220 54458 KANDIVALI CENTRE SHOP NO. 44/49, EMP 71, EVERSHINE MILLENNIUM PARADISE, THAKUR VILLAGE, 120 FEET ROAD, KANDIVALI (E) MUMBAI • 400101. • TE .: 2885 7171 / 89288 41541 DAHISAR CENTRE NILANGI APARTMENT, KANDERPADA JUNCTION, DAHISAR (W), MUMBAI - 400068. • TEL.: 2893 3427 • MOB.: 90220 58504 VICTORY HEIGHTS, GORAI MAIN ROAD, OPP. SUVIDYA SCHOOL, BORIVALI (W), MUMBAI - 400092. • TEL.: 2869 6556 • MOB.: 90224 88354 / 72080 02565 GOREGAON CENTRE M.G. ROAD, NEAR JAIN MANDIR, GOREGAON (W), MUMBAI - 400062. • Tel.: 2873 3030 / 2873 3131 • MOB.: 93213 83806

> Website : www.healthcarediag.com · E-mail : healthcare.medicals@gmail.com "Home Visit Facility Call On 76667 66307"

DR. BHAVINI KAMDAR MD (PATH) MUM

COMPU. PATHOLOGY • ALLERGY TESTING DIGITAL WHOLE BODY X-RAYS DIGITAL 3D SONOGRAPHY DIGITAL WHOLE BODY COLOUR DOPPLER DIGITAL 2-D ECHO WITH COLOUR DOPPLER E.C.G. • LUNG FUNCTION TEST MAMMOGRAPHY & BONE MINERAL DENSITOMETRY	COMPUTERISED STRESS TEST     DENTAL     ADVANCED DENTISTRY     PHYSIOTHERAPY     AUDIOMETRY & SPEECH THERAPY     FULL BODY HEALTH CHECK-UPS     CORPORATE HEALTH CHECKUPS	HEALTHCARE Medical CENTRE & DIAGNOSTICS
Patient's Name : MR DE	EP SHETH	Lab No. : LFB7299 *LFB7299*
Referred By Dr : MEDIW	HEEL	Reg. Date : 01-Jun-2024 8:58 am
Sex : MALE	Age: 21 Years	Report Date : 01-Jun-2024 7:21 pm
Collected At : THAKU	IR VILLAGE MAIN BRANCH	Print Date : 03-Jun-2024 7:19 pm

#### **BLOOD GROUP**

TESTRESULTBlood Group'A'Rh FactorPositive

----- End of Report ------



Bosite : www.healthcarediag.com • E-mail : healthcare.medicals@gmail.c "Home Visit Facility Call On 76667 66307"

COMPU. PATHOLOGY • ALLERGY TESTING     DIGITAL WHOLE BODY X-RAYS     DIGITAL 3D SONOGRAPHY     DIGITAL WHOLE BODY COLOUR DOPPLER     DIGITAL 2-D ECHO WITH COLOUR DOPPLER     E.C.G. • LUNG FUNCTION TEST     MAMMOGRAPHY & BONE MINERAL DENSITOMETRY	COMPUTERISED STRESS TEST     DENTAL     ADVANCED DENTISTRY     PHYSIOTHERAPY     AUDIOMETRY & SPEECH THERAPY     FULL BODY HEALTH CHECK-UPS     CORPORATE HEALTH CHECKUPS	HEALTHCARE MEDICAL CENTRE & DIAGNOSTICS
Patient's Name : MR DE	EP SHETH	Lab No. : LFB7299 *LFB7299*
Referred By Dr : MEDIW	HEEL	Reg. Date : 01-Jun-2024 8:58 am
Sex : MALE	Age: 21 Years	Report Date : 01-Jun-2024 6:04 pm
Collected At : THAKU	IR VILLAGE MAIN BRANCH	Print Date : 03-Jun-2024 7:19 pm

#### **BLOOD SUGAR REPORT**

TEST	RESULT	UNITS	NORMAL VALUES
BLOOD SUGAR FASTING	81.8	mg/dL	Normal: 70-110 mg/dL Impaired Fasting Glucose(IFG): 110 -125 Diabetes mellitus: >= 126 (on more than one occassion)
BLOOD SUGAR (Post prandial)	88.5	mg/dl	Normal: 70-140 mg/dL Impaired Tolerance: 140-199 Diabetes mellitus: >= 200 (on more than one occassion)

Method: GOD - POD Enzymatic on Erba EM 200 Random access analyser

Comment:

Blood suagr values are known to be affected by several factors like food, stress and medication. So all discrepant results should be confirmed with repeat sample collection.

----- End of Report ------

Printed By : RIYA

Checked By

DILIP

DR. BHAVINI KAMDAR MD (PATH) MUM

BORIVALI CENTRE	1ST FLR., YOGI AVENUE, YOGI NAGAR, BORIVALI (W), MUMBAI - 400092. • TEL.: 2899 6565 / 2899 1376 • MOB.: 90222 39301
KANDIVALI CENTRE	MAHAVIR SURYADARSHAN SOC., SATYANAGAR RD., MAHAVIR NAGAR, KANDIVALI (W), MUMBAI - 67. • TEL.: 2868 0090 / 6522 6565 / 2869 7808 • MOB.: 90220 54458
KANDIVALI CENTRE	SHOP NO. 44/49, EMP 71, EVERSHINE MILLENNIUM PARADISE, THAKUR VILLAGE, 120 FEET ROAD, KANDIVALI (E) MUMBAI • 400101. • TE.: 2885 7171 / 89288 41541
DAHISAR CENTRE	NILANGI APARTMENT, KANDERPADA JUNCTION, DAHISAR (W), MUMBAI - 400068. • TEL.: 2893 3427 • MOB.: 90220 58504
GORAI CENTRE	VICTORY HEIGHTS, GORAI MAIN ROAD, OPP. SUVIDYA SCHOOL, BORIVALI (W), MUMBAI - 400092. • TEL.: 2669 6556 • MOB.: 90224 60354 / 72080 02565
GOREGAON CENTRE	M.G. ROAD, NEAR JAIN MANDIR, GOREGAON (W), MUMBAI - 400062. • Tel.: 2873 3030 / 2873 3131 • MOB.: 93213 83806
	Website : www.healthcarediag.com • E-mail : healthcare.medicals@gmail.com

"Home Visit Facility Call On 76667 66307"

COMPU. PATHOLOGY • ALLERGY TESTING     DIGITAL WHOLE BODY X-RAYS     DIGITAL 3D SONOGRAPHY     DIGITAL 3D SONOGRAPHY     DIGITAL WHOLE BODY COLOUR DOPPLER     DIGITAL 2-D ECHO WITH COLOUR DOPPLER     E.C.G. • LUNG FUNCTION TEST     MAMMOGRAPHY & BONE MINERAL DENSITOMETRY	COMPUTERISED STRESS TEST     DENTAL     ADVANCED DENTISTRY     PHYSIOTHERAPY     AUDIOMETRY & SPEECH THERAPY     FULL BODY HEALTH CHECK-UPS     CORPORATE HEALTH CHECKUPS	HEALTHCARE
Patient's Name : MR DE	EP SHETH	Lab No. : LFB7299 *LFB7299*
Referred By Dr : MEDIW	HEEL	Reg. Date : 01-Jun-2024 8:58 am
Sex : MALE	Age: 21 Years	Report Date : 01-Jun-2024 6:05 pm
Collected At : THAKU	R VILLAGE MAIN BRANCH	Print Date : 03-Jun-2024 7:19 pm

HAEMOGRAM (CBC)

TEST	RESULT	UNITS	NORMAL VALUES		
Haemoglobin	14.1	gm %	Male : 13 - 17.0 gm%		
Erythrocytes ( Total RBCs)	5.1	Mill. / cmm	3.8 - 5.8		
PCV	44.3	%	37.0 - 47.0		
MCV	86.80	fl	83 - 99		
MCH	27.60	pg	27.0 - 32.0		
MCHC	31.80	gm %	31.5 - 35.0		
RDW	13.6	%	12- 14.5		
TOTAL WBC COUNT					
TOTAL WBC COUNT	5280	/ CUMM	4,000 - 11,000		
DIFFERENTIAL COUNT					
Neutrophils	43	%	40 - 75		
Lymphocytes	47	%	20 - 40 %		
Eosinophils	05	%	0 - 6		
Monocytes	05	%	02- 08		
Platelet count	262000	lacs / cmm	150000 - 450000 Lacs / cmm		
PERIPHERAL SMEAR					
RBC Morphology	Normocytic Normochromic				
WBC Morphology	Normal				
Platelets	Adequate				
ESR (WESTERGREEN'S	10	mm/hr	M: 0 -10 mm		
METHOD)			F: 0 - 20 mm		

----- End of Report ------

Printed By : RIYA

Checked By

DILIP

DR. BHAVINI KAMDAR MD (PATH) MUM

GORAI CENTRE

BORIVALI CENTRE 1ST FLR., YOGI AVENUE, YOGI NAGAR, BORIVALI (W), MUMBAI - 400092. - TEL.: 2899 6565 / 2899 1376 - MOB.: 90222 39301 KANDIVALI CENTRE MAHAVIR SURYADARSHAN SOC., SATYANAGAR RD., MAHAVIR NAGAR, KANDIVALI (W), MUMBAI - 67. • TEL.: 2868 0090 / 6522 6565 / 2869 7808 • MOB.: 90220 54458 KANDIVALI CENTRE SHOP NO. 44/49, EMP 71, EVERSHINE MILLENNIUM PARADISE, THAKUR VILLAGE, 120 FEET ROAD, KANDIVALI (E) MUMBAI - 400101. • TE.: 2885 7171 / 89288 41541 DAHISAR CENTRE NILANGI APARTMENT, KANDERPADA JUNCTION, DAHISAR (W), MUMBAI - 400068. • TEL.: 2893 3427 • MOB.: 90220 58504 VICTORY HEIGHTS, GORAI MAIN ROAD, OPP. SUVIDYA SCHOOL, BORIVALI (W), MUMBAI - 400092. • TEL.: 2869 6556 • MOB.: 90224 88354 / 72080 02565 GOREGAON CENTRE M.G. ROAD, NEAR JAIN MANDIR, GOREGAON (W), MUMBAI - 400052. • Tel.: 2873 3030 / 2873 3131 • MOB.: 93213 83806

> Website : www.healthcarediag.com • E-mail : healthcare.medicals@gmail.com "Home Visit Facility Call On 76667 66307"

DIGITAL WHOLE BODY X-RAYS     DIGITAL 3D SONOGRAPHY     DIGITAL 3D SONOGRAPHY     DIGITAL WHOLE BODY COLOUR DOPPLER     DIGITAL 2-D ECHO WITH COLOUR DOPPLER     E.C.G. + LUNG FUNCTION TEST     FI	COMPUTERISED STRESS TEST DENTAL ADVANCED DENTISTRY PHYSIOTHERAPY AUDIOMETRY & SPEECH THERAPY FULL BODY HEALTH CHECK-UPS CORPORATE HEALTH CHECKUPS	MEDICAL CENTRE & DIAGNOSTICS
Patient's Name : MR DEEP S	SHETH	Lab No. : LFB7299 *LFB7299*
Referred By Dr : MEDIWHEE	EL	Reg. Date : 01-Jun-2024 8:58 am
Sex : MALE	Age: 21 Years	Report Date : 01-Jun-2024 3:28 pm
Collected At : THAKUR V	VILLAGE MAIN BRANCH	Print Date : 03-Jun-2024 7:19 pm

#### **URINE ROUTINE & MICROSCOPY**

TEST	RESULT	
PHYSICAL EXAMINATION		
Quantity	15 ml	
Colour	Pale yellow	
Appearance	clear	
Deposit	Absent	
рН	Acidic (5.0)	
Specific Gravity	1.010	
CHEMICAL EXAMINATION		
Proteins	Absent	
Sugar	Absent	
Ketone	Absent	
Occult Blood	Absent	
Bile Pigment	Absent	
Bile Salts	Absent	
Urobilinogen	Normal	
MICROSCOPIC EXAMINATION OF CENTRIFU	JGED DEPOSIT	
Red Blood Cells	Absent	
Pus Cells	Occasional	/hpf
Epithelial Cells	Occasional	/hpf
Casts	Not seen	
Crystals	Not seen	/hpf
Yeast	Not seen	
Bacteria	Absent	

----- End of Report ------

Printed By : RIYA

Checked By
DILIP

Website : www.healthcarediag.com • E-mail : healthcare.medicals@gmail.com "Home Visit Facility Call On 76667 66307"



Gender

Male

## Health Check up Booking Request(36E1328)

2 messages

Mediwheel <wellness@mediwheel.in> Fri, May 31, 2024 at 4:11 PM To: healthcare.medicals@gmail.com Cc: customercare@mediwheel.in lediwheel 011-41195959 Your wellness partner Dear Healthcare Medical Centre and Diagnostic We have received a booking request with the following details. Provide your confirmation by clicking on the Yes button. You confirm this booking? Yes No Name : Deep Sheth **Contact Details** : 9920825709 **Hospital Package** : Pre-employment Health Checkup H Name NO-15, SHOP NO. 78, VENUS CHS, EVERSHINE MILLENIUM, opp. Location : TW GARDENS, Phase 1, Thakur Village, Kandivali East, Mumbai, Maharashtra 400101 **Appointment Date** : 01-06-2024 Member Information Booked Member Name

Age

NEO P. TARL Card

21 year

### Tests included in this Package

- Urine analysis
- Creatinine

Deep Sheth

- **Bilirubin Total**
- CBC
- Blood Group ABO RH Typing .
- Blood Glucose (Post Prandial) .
- SGPT •
- BUN
- ESR
- Blood Glucose (Fasting) Chest X-ray
- ECG
- Eye Check-up consultation
- General Physician Consultation

Thanks, Mediwheel Team Please Download Mediwheel App



Deep Sheth Dr. NUPUR RAI MBBS, DIPLOMA CARDIOLOGY (PGDCC) Reg. No.: 2018115643

ून कार्ब के खोने/पाने पर इत्यम गुनिस करें/कोटाएं: अध्यम पैन सेना इकाई, एन एव बी एक धाँमें मंकेटा, मंधे म्टोर्डिंग, 'सॉट ने. 341, खर्च नं. 997/8, मॉडल कालोनी, दीय मंगला चीक के पास, पुले - 411 016.

If this card is lost / someone's lost card is found, please inform / return to ;

Income Tax PAN Services Unit, NSDL 4th Floor, Mantri Sterling, Plot No. 341, Survey No. 99778, Model Chiary, Near Deep Bungalow Chowk, Pune - 411 016.

Tel: 91-20-2721 2020. Faz: 91-20-2721 3081 e-mail: minifogradLexin



HEALTHCARE MEDICAL CENTRE & DIAGNOSTICS Shop No.78, Venus CHS, Evershine Millenlum Ko.15 / Phase 1, Opp. TW Gardens, Thakur Village, Kandivali (E), Mumbai - 101 Mob.: 89288 41541 / 2885 7171

- COMPU. PATHOLOGY ALLERGY TESTING
- DIGITAL WHOLE BODY X-RAYS
- DIGITAL 3D SONOGRAPHY
- DIGITAL WHOLE BODY COLOUR DOPPLER
- DIGITAL 2-D ECHO WITH COLOUR DOPPLER
- E.C.G. LUNG FUNCTION TEST
- MAMMOGRAPHY & BONE MINERAL DENSITOMETRY

COMPUTERISED STRESS TEST
 DENTAL

ADVANCED DENTISTRY
 PHYSIOTHERAPY
 AUDIOMETRY & SPEECH THERAPY
 FULL BODY HEALTH CHECK-UPS

• CORPORATE HEALTH CHECKUPS





NAME MR DEEP SHETH			DATE	01/06/2024
HEIGHT: 177 CM	M WEIGH	IT:92.5 KG	AGE	21 YRS
REFERRED BY		as, inc. Peratosita required for rep	SEX	MALE
PRESENT COMPL	AINT : NONE	Deep	and because of the second second	
CURRENT MEDIC	ATION: NONE	Manao	**	
PAST HISTORY :	NONE	A Stemes	vyold Reidomastold	
ALLERGY: NONE	APPETI	TE : GOOD H	ABITS : NO	NE
BLADDER: NAD	BOW	EL: NAD	SLEEP : SO	UND
FAMILY HISTORY	: NONE		External oblique	e (840)
Parentis torgat				
	CA IN		TO.	
GENERAL EXAMI	NATION:	ADVICE-	A .	
P - 75/MIN BI	P: 110/70 MMHC	i At	for	emphyon
PALLOR: NIL IC	TERUS: NIL		, 0	
OEDEMA: NIL O	THERS: NAD	Exeler	tse der	u)M
RS: NAD C	NS : NAD			<u> </u>
	Enorcer dependence longua			
PA: SOFT,NAD			1999	
INVESTIGATION :		2	erinan memorika karilgan	
		1	1	
ME	ALTHCARE	TICE DR Y INTE Reg. No.	HTAOLOGY	(000C)
MEDICAL CE	NTRE & DIAGNOS	Ren. No.	201811564	3
the Value	Lans Cris Eversion	1109		
	Hus Gri3, Evershin (Hussen, C., 1./ Ca 288 41541 / 2005 7171	001101		

		PARTY CONTRACTOR	
COMPU. PATHOLOGY • ALLERGY TESTING     DIGITAL WHOLE BODY X-RAYS     DIGITAL 3D SONOGRAPHY     DIGITAL WHOLE BODY COLOUR DOPPLER     DIGITAL 2-D ECHO WITH COLOUR DOPPLER     E.C.G. • LUNG FUNCTION TEST     MAMMOGRAPHY & BONE MINERAL DENSITOMETRY	COMPUTERISED STRESS TEST     DENTAL     ADVANCED DENTISTRY     PHYSIOTHERAPY     AUDIOMETRY & SPEECH THERAPY     FULL BODY HEALTH CHECK-UPS     CORPORATE HEALTH CHECKUPS		HEALTHCARE

## **EYE CHECK UP & COLOUR VISION**

NAME:	DEEP	DATE: +106124				
REF. BY:	MEDIWHEEL		AGE: 21		SEX: M	

The server of the server	Steriospieles					
Deut	RIGHT EYE	LEFT EYE				
CORNEA	NORMAL	NOFMAL				
PUPIL	NORMAL	PORMAL				
SCLERA	NOPMAL	NORMAL				
EYE MOVEMENTS	NOFMAL	NOFMAL				
REFRACTIVE ERROR	- 2.0	-1.75				
COLOUR VISION	NOFMAL	rotmal				

**DR. SIGNATURE** 

HEALTHCARE MFD'CAL CENTRE & DIAGNOSTICS Stop No.78, Venus CHS, Evershine Millerium No.15/Phase ), Opp. TW Gardens, Thekai Milege, Kandivali (E), Mumbai - 101 Mob.: 89288 41541 / 2885 7171

#### • COMPU. PATHOLOGY • ALLERGY TESTING • DIGITAL WHOLE BODY X-RAYS

- DIGITAL WHOLE BODY X-RA
   DIGITAL 3D SONOGRAPHY
- DIGITAL WHOLE BODY COLOUR DOPPLER
- DIGITAL 2-D ECHO WITH COLOUR DOPPLER
- E.C.G. LUNG FUNCTION TEST
- MAMMOGRAPHY & BONE MINERAL DENSITOMETRY
- COMPUTERISED STRESS TEST
   DENTAL
   ADVANCED DENTISTRY
- PHYSIOTHERAPY
- AUDIOMETRY & SPEECH THERAPY

FULL BODY HEALTH CHECK-UPS
 CORPORATE HEALTH CHECKUPS



MEDICAL CENTRE & DIAGNOSTICS

NAMEMR DEEP SHETHDATE01.06.2024AGE21 YRSREF. BY DR.MEDIWHEELSEXMALE

# X-RAY CHEST (PAVIEW).

The lungs on the either side show equal translucency.

The pleural spaces are normal. .

The cardiac size is normal.

The domes of the diaphragms are normal in position, and show smooth outline.

Ribs appear normal.

**IMPRESSION**:

## NO EVIDENCE OF PLEURAL OR PARENCHYMAL PATHOLOGY IS NOTED.

Correlate clinically.

DR.SACHIN JADKAR (Consultant Radiologist)

Note : Investigations have their limitations. Solitary radiological investigations never confirm the final diagnosis. They only help in diagnosing the disease in correlation to clinical symptoms and other related tests. Please interpret accordingly



W.

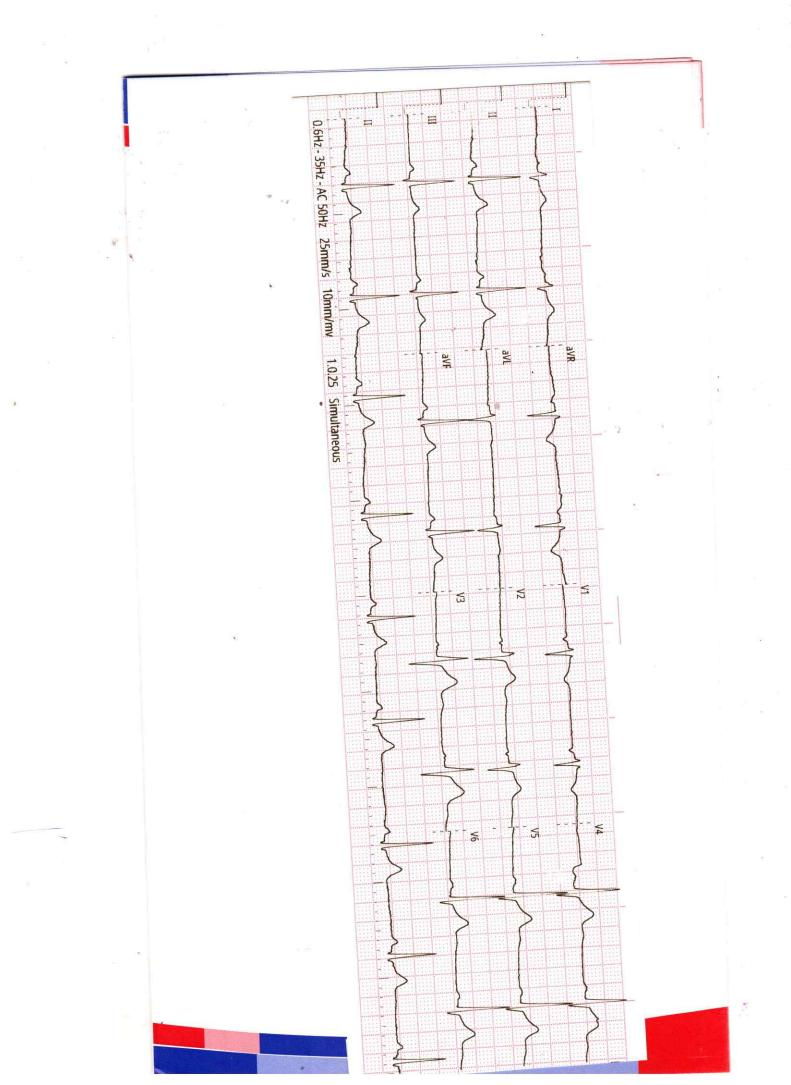

REMARKS & CONCLUSIONS: Since Grady and Inonpute Ress	Voltage : Extra Systoles :	Mechanism :	Rhythm : l	Ventricular Rate : ST Sigment :	Auricular Rate : QRS Interval :	Standard : Q. Waves :	Drugs : PR Interval :	B.P. : P. Waves :	History : Axis :
the Ren								-	