

To Whomsoever It May Concern

*This is to certify that Mr. Rajan kumar
Age-29 years/male Visited as an OPD Patient His
physical examination and investigation are
normal. He is physically and mentally fit.*



Dr. H.P.K. Nagpal
M.D. Medicine PMC 33621
Nagpal Superspeciality Hospital
MD Medicine



भारत सरकार
GOVERNMENT OF INDIA



ਰਜਨ ਕੁਮਾਰ

Rajan Kumar

ਜਨਮ ਮਿਤੀ / DOB : 17/07/1994

ਮਰਦ / MALE



7683 9396 2529

ਮੇਰਾ ਆਧਾਰ, ਮੇਰੀ ਪਛਾਣ



भारतीय विशिष्ट पहचान प्राधिकरण
UNIQUE IDENTIFICATION AUTHORITY OF INDIA

ਪਤਾ:

S/O ਓਮ ਪ੍ਰਕਾਸ਼, #੧੦੦੪ ਕੱਚਾ
ਭਾਗਸਰ ਰੋਡ ਗਲੀ ਨੰ ੧, ਮੁਕਤਸਰ,
ਮੁਕਤਸਰ,
ਪੰਜਾਬ - 152026

Address

S/O Om Parkash, #1004
KACCHA BHAGSAR ROAD
GALI NO 1, Muktsar,
Muktsar, Punjab - 152026



1947
1800 306 1947

help@uidai.gov.in

www.uidai.gov.in

P.O. Box No. 1947,
Bengaluru-560 001

deu
Dr. H.A. Nagpal
M.D. Medicine PAFG 33621
Nagpal Superspeciality Hospital

Name-Rajan kumar
UHID: 66574

Date: 22/12/2023
Age:29/male

CBC

Test Name	Result	Range
WBC	6.12 10^3 /ul	4.0-11.0 /ul
RBC	4.65 10^6 /ul	3.80-5.30 /ul
Haemoglobin	14.0 Gm/dl	12.0-16.0 gm/dl
HCT	39.0 %	34.0- 56.0 %
MCV	83.8 Fl	80-100 fl
MCH	30.1 Pg	27.0-32.0 pg
MCHC	35.9 g/dl	32.0-36.0 g/dl
PLATELET COUNT	235 10^3 /u	120-380 /u
LYMPHOCYTES	25.2 %	25.0-125.0 %
MONOCYTES	9.6 %	0.0-9.0 %
GRANULOCYTES	65.2 %	42.0-85.0 %

Urine routine

	Observed values	Unit
Cal Oxalate	NIL	
Physical examination	-	
colour	-	YELLOW
appearance	-	CLEAR
volume	-	30ML
PH	-	1.121
Specific Gravity	-	
Chemical examination	-	
albumin	-	
sugar	NIL	
Microbiology Examination	-	
Pus cell	2-3	/HPF
Epithelial cells	NIL	
RBCS	NIL	
CASTA	NIL	
CRYSTALS	NIL	

Name-Rajan kumar
UHID: 66574

Date: 22/12/2023
Age:29/male

RFT

S. Creatnine	0.7	Mg/dl	0.50-1.40 mg/dl
Blood Urea	25	Mg/dl	10-50 mg/dl

RBS	104	Mg/dl	70-180 mg/dl
TOTAL CHOLESTROL	152	Mg/dl	0-200 mg/dl
SGPT	70	U\L	0-45 U\L
<i>Blood group</i>	<i>B+ve</i>		
E.S.R	08	Mm 1 hr	0-20 mm 1hr

STOOL TEST

Pus Cells	NIL	OVA	
R.B.C.'S	NIL		
Occult Blood	NIL		
Reaction	NIL	Cyst	
Red. Sub.	NIL		
Mucus	NIL		
Colour	Brownish		
Cyst	NIL		

Dr. HPK Nagpal
M.D. Medicine PMC 33621
Nagpal Superspeciality Hospital

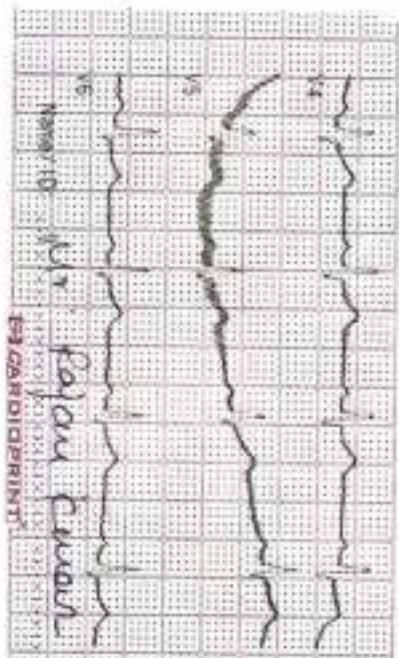

Name: Mr. Rajan Kumar
 Date: 10/10/2023
 Time: 10:30 AM
 Age: 45
 Sex: M
 Height: 170 cm
 Weight: 70 kg
 Temp: 37.5°C
 HR: 75
 BP: 120/80
 RR: 18
 SpO2: 98%

H.P.K. Naidu
 M.D. Medicine (MC) 37521
 Nagpal Superspecialty Hospital



Nagpal Superspeciality Hospital

Name. Rajan kumar
Ref.By: Dr. H.P.K . Nagpal

Age/Sex.29y/M
Date.22-12-2023

R EPORT

X-RAY CHEST (P.A VIEW)

- SOFT TISSUE AND BONY CAGE IS NORMAL.
- BOTH C.P. ANGLES ARE CLEAR
- BOTH CARDIOPHRENIC ANGLES ARE NORMAL
- BOTH LUNG FIELD ARE CLEAR.
- BOTH HILA ARE NORMAL
- NO MEDIASTINAL WIDENING/SHIFT SEEN
- HEART SHADOW IS WITHIN NORMAL LIMIT

IMPRESSION:-NORMAL STUDY


Dr. H.P.K Nagpal
MD Medicine
Dr. HPK Nagpal
M.D.Medicine PMC 33621
Nagpal Superspeciality Hospital

R

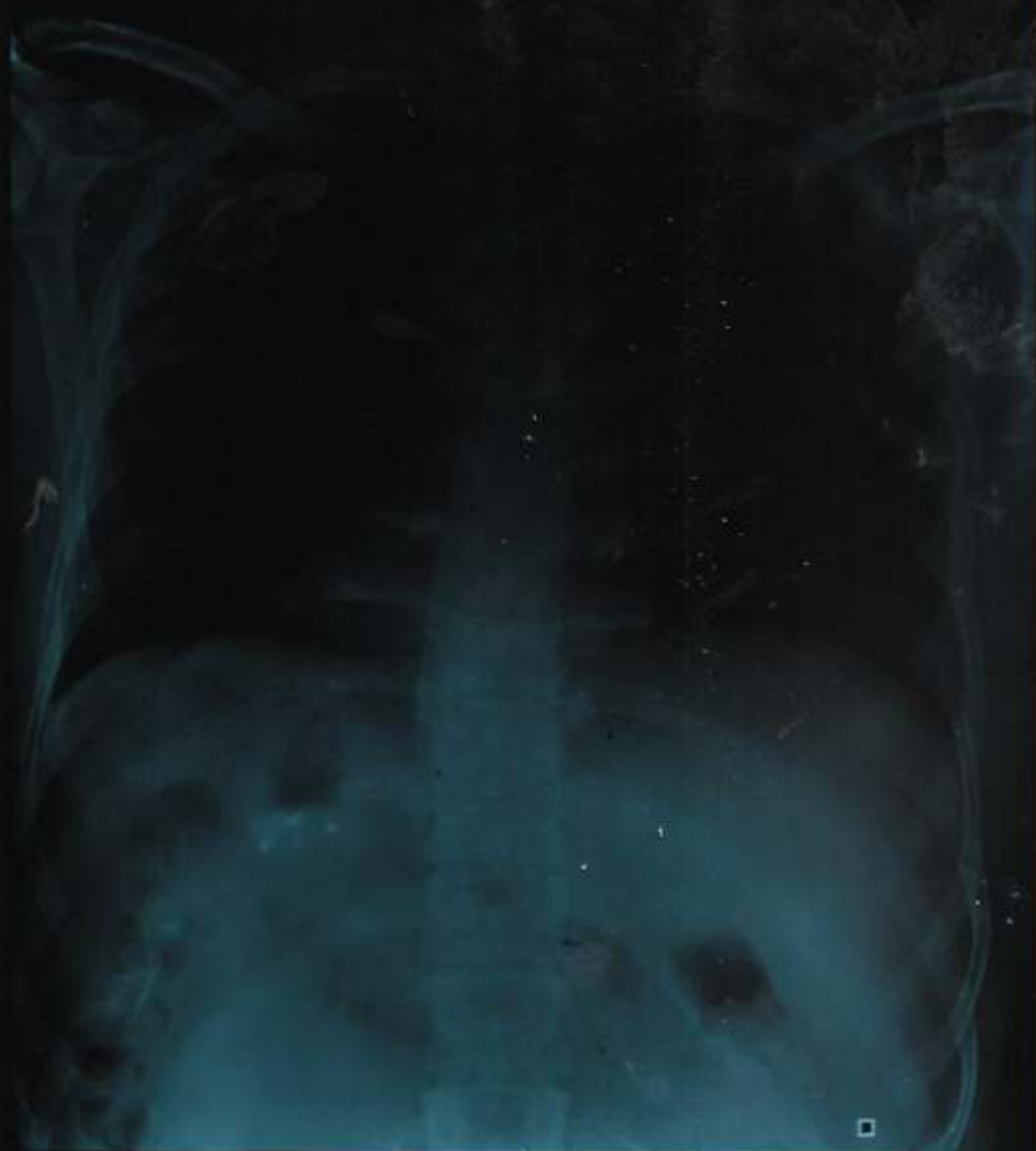

RAJAN K...

...

...

...

...

...

