

आयकर विभाग
INCOME TAX DEPARTMENT



भारत सरकार
GOVT. OF INDIA

DESH BANDHU VERMA

JAIDEV VERMA

09/10/1966

Permanent Account Number

APYPB1619P

Desh
Bandhu

Signature



GPS Map Camera

Gurugram, Haryana, India
82, Jyoti Park, Sector 7, Gurugram, Haryana 122001, India
Lat 28.461735° Long 77.014118°
06/11/24 07:45 AM GMT +05:30



Google

DESH BANDHU
VERMA
LIC

 GPS Map Camera

Gurugram, Haryana, India
F267+pm5, Jyoti Park, Sector 7, Gurugram, Haryana 122001,
India
Lat 28.461754° Long 77.014178°
06/11/24 07:46 AM GMT +05:30


Google

INSURANCE CORPORATION OF INDIA

ELECTROCARDIOGRAM

Proposal No.: 5719 Branch: 122
 Full Name of Life to be assured: Pesh Bandhu Verma
 Age/ Sex: 58/M

Instructions to the Cardiologist:

- i. Please satisfy yourself about the identity of the examiners to guard against impersonation
- ii. The examinee and the person introducing him must sign in your presence. Do not use the form signed in advance. Also obtain signatures on ECG tracings.
- iii. The base line must be steady. The tracing must be pasted on a folder.
- iv. Rest ECG should be 12 leads along with Standardization slip, each lead with minimum of 3 complexes, long lead II. If L-III and AVF shows deep Q or T wave change, they should be recorded additionally in deep inspiration. If V1 shows a tall R-Wave, additional lead V4R be recorded.

DECLARATION

I hereby declare that the foregoing answers are given by me after fully understanding the questions. They are true and complete and no information has been withheld. I do agree that these will form part of the proposal dated ___ given by me to LIC of India.

Pesh Bandhu
 Signature of L.A.

Witness

Note: Cardiologist is requested to explain following questions to L.A. and to note the answers thereof.

- i. Have you ever had chest pain, palpitation, breathlessness at rest or exertion? Y/N
- ii. Are you suffering from heart disease, diabetes, high or low Blood Pressure or kidney disease? Y/N
- iii. Have you ever had Chest X-Ray, ECG, Blood Sugar, Cholesterol or any other test done? Y/N

If the answer/s to any/all above questions is 'Yes', submit all relevant papers with this form.

Clinical findings

(A)

Height (cms)	Weight (kgs)	Blood Pressure	Pulse Rate
<u>170</u>	<u>70</u>	<u>118/78</u>	<u>78/min regular</u>

(B) Cardiovascular System

NAD

Rest ECG Report:

Position	<u>2</u>	P Wave	<u>N</u>
Standardisation Inv	<u>2</u>	PR Interval	<u>N</u>
Mechanism	<u>2</u>	QRS Complexes	<u>N</u>
Voltage	<u>2</u>	Q-T Duration	<u>N</u>
Electrical Axis	<u>2</u>	S-T Segment	<u>N</u>
Auricular Rate	<u>78/min</u>	T-wave	<u>N</u>
Ventricular Rate	<u>78/min</u>	Q-Wave	<u>N</u>
Rhythm	<u>regular</u>		
Additional findings if any			

Dated at Cuttack on the 06 day of 16, 2024 at 7:45 a.m./p.m.

Conclusion:

TWNH

DR. MAYANK
 Signature of the Cardiologist
 Name & Address of Institution
ICICI, Cuttack, Odisha-753029





ADVANCE DIAGNOSTIC & RESEARCH CENTRE



9001:2015

Name : Mr. Desh Bandhu Verma
Age : 58 Yrs 29 Days
Sex : Male
Patient ID : 15241357

Panel : LIC
TPA : MEDSAVE
Received Date : 06/11/2024
Report Date : 06/11/2024

Test Name	Results	Units	Reference Range
-----------	---------	-------	-----------------

Blood Glucose Fasting

BIOCHEMISTRY

75.0 mg/dL

70.0 - 110.0

— End of Report —



Page No. 1 of 1

Dr. GANDHI
MD Pathology
Reg. No. 16318
Dr. Gandhi Kranti Deepak
MD, Pathology

DESH BANSHU VERMA LIC

Pt. 25MM/SEC

AGE ... MF ...

DR. 10MM/10V

Desh Bandhu

AVLAV

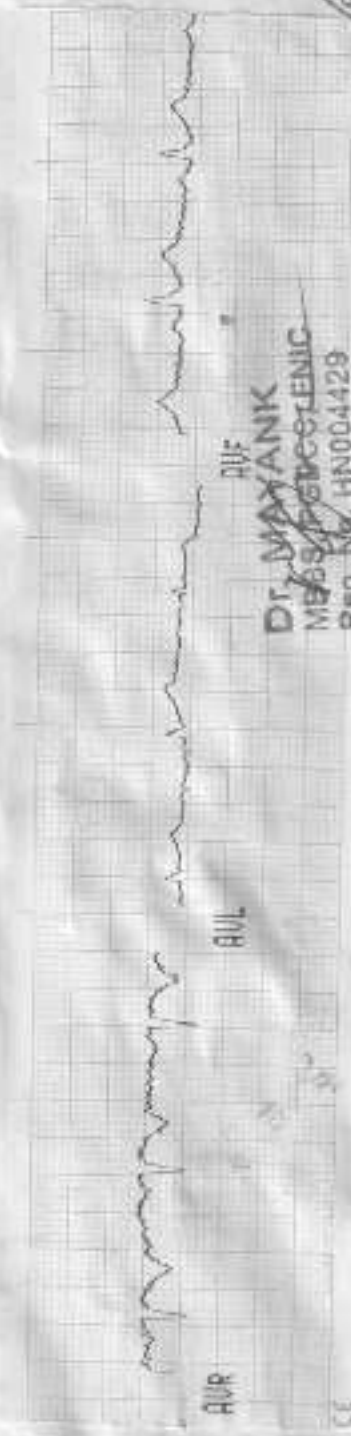

DR. MAXANK
 MBBS, DM (CARDIOLOGY)
 Reg. No. HN004429



AVLAV CE



