

Lab No:	072307120001	Reg. Date:	12 Jul 2023
Patient Name:	Mr. NARENDER KUMAR S/O PARMANAND		
Age/Sex:	37 YRS/MALE	Referred By:	APOLLO
S.No:			

X RAY CHEST PA

R-01

- * **Unfolding of aorta.**
- * Both lungs appears normal . No evidence of parenchymal lesion is seen.
- * Both hila appears normal.
- * Both C.P. angles are clear.
- * Cardiac size & configuration appears normal.
- * Both domes of diaphragm are normal.
- * Bony thoracic cage normal.


**DR. BIPUL BISWAS M.B.B.S MD
CONSULTANT RADIO-LOGIST
DMC REGD : 6453**

R

MR NARENDER KUMAR 37 YRS 12/-07-/01 M CHEST, PA 7/12/2023
DOCTORS DIAGNOSTICS CENTRE

COMPUTERISED EYE TESTING

PH. Off.: 011-25010826
9312247538



INSIGHT OPTICAL POINT

CONSULTANT OPTOMETRIST
& CONTACT LENS SPLT

V.K. GIRDHAR
DIP. OPHTHALMIC TECHNIQUES
(MEDICAL COLLEGE & HOSPITAL,
ROHTAK)
HONY. LECTURER FDOA
(N. DELHI)

OPHTHALMIC OPTICIANS
1-A, 1492, NEAR 817 BUS STAND,
OPP BSES/ELECTRICITY COMPLAINT OFFICE,
NAJAFGARH, NEW DELHI-110043.

REF. NO

DATED 13/11/22

EYE PRESCRIPTION FOR

Mr. Mrs /Miss Manish Kumar

AGE 37 m

FACILITIES AVAILABLE

- ★ EYE SIGHT TESTING
- ★ CONTACT LENS CLINIC
- ★ HEARING AIDS
- ★ LOW VISUAL AIDS
- ★ ARTIFICIAL EYES
- ★ SQUINT CHECK-UP
- ★ ARRANGEMENT FOR SPECTS REMOVAL

[Handwritten signature]
Timings :

9 a.m. - 2 p.m., 3p.m. - 7-30 p.m.
(WEDNESDAY CLOSED)

Rx



	RIGHT			LEFT		
	DSPH	DCYL	AXIS	DSPH	DCYL	AXIS
DIST. CONST.	<u>Blank</u>			<u>Blank</u>		
NEAR						

No Power Lenses Required

LENSES P.D.

REMARKS Worn via NAD
[Signature]

(PLEASE BRING THIS PRESCRIPTION SLIP ON YOUR NEXT VISIT)

MEDICAL EXAMINATION REPORT

Date :- 12-07-2023

Customer Name : NARENDER KUMAR Age: 37 Years Sex: M / F

Date of Birth: 10-06-1986

Email id: _____

Height: 176 Cms

Weight: 82 Kgs

Chest(Inhale)in cms: 96

Chest(Exhale)in cms: 91

Abdomen(as naval)in cms : 88

BP: 1.) 110/72 mm/hg 2.) 112/74 mm/hg

Pulse rate: 72 /min

BMI : 26.5

Habits:- Yes/No

a) Alcohol : YES OCCASIONALLY

b) Tobacco chewing — NO —

c) Cigarettes/Bidi: — NO —

a) Are you currently on any medication?

Yes / No

b) Diabetes or raised blood sugar?

Yes/No

c) Hypertension or blood pressure?


Yes/No

On examination where he/she appears healthy

Yes/No

Customer Signature:-

Name of DR. HEMANT KAPOOR

Signature of Doctor: 

Qualification: MD, D.P.B

Registration No. 36636

Dr. HEMANT KAPOOR
MD D.P.B.
CONSULTANT PATHOLOGIST
DMC REGD. No. 36636



भारत सरकार

Government of India

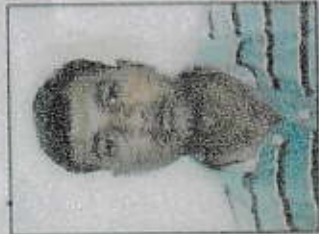

Download Date: 07/06/2022

नरेन्द्र कुमार

Narender Kumar

जन्म तारीख/DOB: 10/06/1986

पुरुष/ MALE

Mobile No: 8828842996

6509 0811 6058

VID : 9108 5116 1051 8954

मेरा आधार, मेरी पहचान

Issue Date: 08/08/2013

[Handwritten signature]

Dr. HEMANT KAPOOR
MD D.P.B.
CONSULTANT PATHOLOGIST
BMC REGD No 36636



भारतीय विशिष्ट पहचान प्राधिकरण

Unique Identification Authority of India



पते
S/O: परमानंद, विलेज-हसनपुर, पोस्ट-उजवा, सीपास
उजवा, नज़र चणुपाल, डिस्ट्रिक्ट-न्यू दिल्ली,
रिजर्व - 110073
Hasan Pur, South West Delhi,
Delhi - 110073

Address:

S/O: Parmanand, Village-Hasanpur, Post-
Ujwa, Near Chaulpal, District-New Delhi,
Hasan Pur, South West Delhi,
Delhi - 110073

6509 0811 6058

VID : 9108 5116 1051 8954



1947



help@uidai.gov.in



www.uidai.gov.in

[Handwritten signature]

Dr. HEMANT KAPOOR
MD D.P.B.
CONSULTANT PATHOLOGIST
BMC REGD No 36636

[Handwritten signature]

12-07-2023 10:30:14 AM COPY

ID: 98
MR NARENDER KUMAR
Male 37Years

Diagnosis Information:
Sinus Bradycardia
Larged PtfV1

HR : 57 bpm
P : 92 ms
PR : 137 ms
QRS : 81 ms
QT/QTc : 404/396 ms
P/QRS/T : 53/59/13 °
RV5/SV1 : 2.215/0.977 mV

ECG
Sinus
bradycardia

[Signature]

Dr. AJAY YADAV
M.B.S., M.D., (Medicine)
Consultant Cardiologist & Diabetologist
DMG Regd. No. 16235

Report Confirmed by:

