

Health Check Up NMH <healthcheckup.nmh@gmail.com>

Health Check up Booking Confirmed Request(22829728), Package Code-PKG10000477, Beneficiary Code-292579

1 message

out of service

23 July 2024 at 12:50

Mediwheel <wellness@mediwheel.in>
To: healthcheckup.nmh@gmail.com
Cc: customercare@mediwheel.in



011-41195959

Hi Narayan Memorial Hospital,

The following booking has been confirmed. It is requested to honor the said booking & provide priority services to our client

Hospital Package Name : Mediwheel Full Body Health Checkup Female Above 40

Patient Package Name : Mediwheel Full Body Health Checkup Female Above 40

Hospital Address : 601, Diamond Harbour Rd, Manton, Behala, Kolkata, West Bengal 700034

Contact Details : 9073728895

Appointment Date : 27-07-2024

9am

Confirmation Status : Booking Confirmed

Preferred Time : 8:30am

Member Information

Booked Member Name	Age	Gender
SUNITA DAS	48 year	Female

We request you to facilitate the employee on priority.

Thanks,
Mediwheel Team

Please Download Mediwheel App



You have received this mail because your e-mail ID is registered with Arcofemi Healthcare Limited This is a system-generated e-mail please don't reply to this message.

Please visit to our Terms & Conditions for more information. Click here to unsubscribe.

Sunita das / 2414034



ভারত সরকার
Unique Identification Authority of India
Government of India

তালিকাভুক্তির আইডি / Enrollment No. : 1040/19801/42487

To
Sunita Das
সুনিতা দাস
22/01/2013
7/H/1
HATI BAGAN ROAD
Intally S.O
Intally, Kolkata
West Bengal - 700014



KL186994176DF
18699417



আপনার আধার সংখ্যা/ Your Aadhaar No. :

7697 0525 7431

আধার - সাধারণ মানুষের অধিকার

ভারত সরকার
GOVERNMENT OF INDIA



সুনিতা দাস
Sunita Das
পিতা : বীরা দাস
Father : BIRA DAS

জন্ম সাল/Year of Birth: 1978
মহিলা / Female

7697 0525 7431



আধার - সাধারণ মানুষের অধিকার

সুনিতা দাস



LABORATORY INVESTIGATION REPORT

Patient Name : Mrs. SUNETA DAS	Age/Sex : 46 Year(s) / Female
UNED : NP9K.2414034	Order Date : 27/07/2024 09:52
Episode : OP	Mobile No : 8961731962
Ref. Doctor : NPH	DOB : 01/01/1978
Address : 7/H/1 HATI BAGAN ROAD, INTALLY S.O., INTALLY Kolkata, West Bengal, 700014	Facility : NARAYAN MEMORIAL HOSPITAL

RBC Normocytic normochromic.
WBC Within normal limits.
PLATELET Adequate.

End of Report

Dr. MADHUK CHAKRABORTY
MBBS, MD (Pathology)
(CONSULTANT PATHOLOGIST)

Checked By

Dr. Ritwika Dabral
MBBS, MD (Pathology)
(Consultant Pathologist)
Reg No: WBPC 52199





LABORATORY INVESTIGATION REPORT

Patient Name :	Mrs. SUNITA DAS	Age/Sex	: 46 Year(s) / Female
UHID	: NMHK.2414034	Order Date	: 27/07/2024 09:52
Episode	: OP	Mobile No	: 8961731962
Ref. Doctor	: NMH	DOB	: 01/01/1978
Address	: 7/H/1 HATI BAGAN ROAD, INTALLY S.O. , INTALLY ,Kolkata,West Bengal ,700014	Facility	: NARAYAN MEMORIAL HOSPITAL

Biochemistry

INVESTIGATION	RESULTS	UNITS	BIOLOGICAL REF RANGE
---------------	---------	-------	----------------------

Sample No : 07H0185409 Collection Date : 27/07/24 10:12 Ack Date : 27/07/2024 11:35 Report Date : 27/07/24 16:26

SERUM CREATININE

SAMPLE : SERUM

SERUM CREATININE	0.6	mg/dl	0.5 - 0.9
<i>Method - Jaffe Gen2 Compensated</i>			

LIVER FUNCTION TEST (LFT)

SAMPLE : SERUM

TOTAL BILIRUBIN	0.7	mg/dl	0 - 1.1
<i>Method - Diazo Method</i>			
DIRECT BILIRUBIN	0.3 ▲ (H)	mg/dl	0 - 0.2
<i>Method - Diazo Method</i>			
INDIRECT BILIRUBIN	0.4	mg/dl	0.2 - 0.9
<i>Method - Calculated</i>			
SGPT (ALT)	59 ▲ (H)	U/L	0 - 34
<i>Method - IFCC Without Pyridoxal Phosphate</i>			
SGOT (AST)	52 ▲ (H)	U/L	0 - 31
<i>Method - IFCC Without Pyridoxal Phosphate</i>			
ALKALINE PHOSPHATASE	152 ▲ (H)	U/L	53 - 128
<i>Method - IFCC</i>			
TOTAL PROTEIN	8.1	g/dl	6.4 - 8.2
<i>Method - Biuret</i>			
ALBUMIN	4.8	gm/dl	3.5 - 5.2
<i>Method - Bromocresol Green</i>			
GLOBULIN	3.3	g/dl	2 - 3.5
<i>Method - Calculated</i>			
ALBUMIN:GLOBULIN	1.5	-	1.1 - 2.5
<i>Method - Calculated</i>			
GGT	44 ▲ (H)	U/L	5 - 36
<i>Method - Enzymatic colorimetric assay</i>			

BLOOD UREA NITROGEN

BLOOD UREA NITROGEN	9.1	mg/dl	6 - 20
<i>Method - Calculated</i>			

LIPID PROFILE

SAMPLE : SERUM

TOTAL CHOLESTEROL	222	mg/dl	Desirable <200 Borderline 200 - 239 High >=240
<i>Method - CHOD-PAP</i>			

Print DateTime : 29/07/2024 14:22:35

Registered Office :
 582, Diamond Harbour Road
 Behala, Kolkata - 700 034

Corporate Office :
 Behala Manton, 85, (Mail - 601)
 Diamond Harbour Road, Kolkata - 700 034

Print By : PRIYANKA BHATTACHA

Page 1 of 3

Ph : 033 6640 0000 | Mob : +91 62921 95051 | E-mail : contact@narayanmemorialhospital.com

www.narayanmemorialhospital.com

Narayan Memorial Hospital
 Health Services Pvt. Ltd.
 WB2005PTC104884
 TSAACCN1707E1ZS



LABORATORY INVESTIGATION REPORT

Patient Name : Mrs. SUNITA DAS	Age/Sex : 46 Year(s) / Female
UHID : NMHK.2414034	Order Date : 27/07/2024 09:52
Episode : OP	Mobile No : 8961731962
Ref. Doctor : NMH	DOB : 01/01/1978
Address : 7/H/1 HATI BAGAN ROAD, INTALLY S.O. , INTALLY Kolkata, West Bengal , 700014	Facility : NARAYAN MEMORIAL HOSPITAL

HDL CHOLESTEROL <i>Method - Homogenous Enzymatic Colorimetric</i>	37 ▼ (L)	mg/dl	40 - 60
LDL CHOLESTEROL <i>Method - Homogenous Enzymatic Colorimetric</i>	128	mg/dl	Optimal < 100 Borderline 130 - 159 High > 160
VLDL <i>Method - CALCULATED</i>	57 ▲ (H)	mg/dl	0 - 30
CHOLESTEROL-HDL RATIO	6.00	-	
LDL-HDL RATIO	3.46	-	
TRIGLYCERIDES <i>Method - Enzymatic Colorimetric</i>	286 ▲ (H)	mg/dl	Desirable < 150 Borderline 150 - 200 High > 200
URIC ACID			
SAMPLE : SERUM			
URIC ACID <i>Method - Enzymatic Colorimetric</i>	2.8	mg/dl	2.4 - 5.7
BUN / CREATINE RATIO			
SAMPLE : SERUM			
BUN / CREATINE RATIO	15.1		
GLYCOSYLATED HAEMOGLOBIN (HBA1C)			
SAMPLE : EDTA BLOOD			
HBA1C	11.7		

Interpretation & Remark:

- HbA1c is used for monitoring diabetic control. It reflects the estimated average glucose.
- HbA1c has been endorsed by clinical groups & American Diabetes Association guidelines 2017, for diagnosis of diabetes using a cut-off point of 6.5%.
- Trends in HbA1c are a better indicator of diabetic control than a solitary test.
- Low HbA1c in a non-diabetic individual are often associated with systemic inflammatory diseases, chronic anaemia (Specially severe iron deficiency anaemia & haemolytic), chronic renal failure and liver diseases. Clinical correlation suggested.
- Interference of Haemoglobinopathies in HbA1c estimation.
 - A. For HbF > 25%, an alternate platform (Fructosamine) is recommended for testing of HbA1c.
 - B. Homozygous hemoglobinopathy is detected, fructosamine is recommended for monitoring diabetic status.
 - C. Heterozygous state detected (D10/ turbo is corrected for HbS and HbC trait).
- For known diabetic patients, following values can be considered as a tool for monitoring the glycemc control





LABORATORY INVESTIGATION REPORT

Patient Name : Mrs. SUNITA DAS
UHID : NMHK.2414034
Episode : OP
Ref. Doctor : NMH

Age/Sex : 46 Year(s) / Female
Order Date : 27/07/2024 09:52

Address : 7/H/1 HATI BAGAN ROAD, INTALLY S.O. , INTALLY
Kolkata, West Bengal , 700014

Mobile No : 8961731962
DOB : 01/01/1978
Facility : NARAYAN MEMORIAL HOSPITAL

Excellent Control - 6 - 7 %,
Fair to Good Control - 7 - 8 %,
Unsatisfactory Control - 8 - 10 %
Poor Control - > 10 % .

Note : Hemoglobin electrophoresis (HPLC method) is recommended for detecting hemoglobinopathy.

BLOOD SUGAR(F)

SAMPLE : PLASMA

BLOOD SUGAR FASTING

Method - Hexokinase

407 ▲ (H) mg/dl 70 - 109

COMMENT :-

Please Correlate Clinically.

BLOOD SUGAR(PP)

SAMPLE : PLASMA

BLOOD SUGAR PP

Method - Hexokinase

466 ▲ (H) mg/dl 70 - 140

End of Report

Dr.S. Chatterjee
MD, MBBS, FAACC
(CONSULTANT BIOCHEMIST)

Checked By





LABORATORY INVESTIGATION REPORT

Patient Name : Mrs. SUNITA DAS
UHID : NMHK.2414034
Episode : OP
Ref. Doctor : NMH
Address : 7/H/1 HATI BAGAN ROAD, INTALLY S.O., INTALLY, Kolkata, West Bengal, 700014

Age/Sex : 46 Year(s) / Female
Order Date : 27/07/2024 09:52
Mobile No : 8961731962
DOB : 01/01/1978
Facility : NARAYAN MEMORIAL HOSPITAL

INVESTIGATION	RESULTS	UNITS	BIOLOGICAL REF RANGE
Sample No : 07H0185409	Collection Date : 27/07/24 10:12	Ack Date : 27/07/2024 11:35	Report Date : 27/07/24 16:26

THYROID FUNCTION TEST

SAMPLE : SERUM

T3 Method - ECLIA	1.25	ng/ml	0.6 - 1.8
T4 Method - ECLIA	12.3 ▲ (H)	ug/dL	5.4 - 11.7
TSH Method - ECLIA	6.17	uIU/ml	Adult Male - 0.27-5.50 Adult Female - 0.27-5.50 Newborns - <25 Upto 12 years - 0.3-5

Interpretations:

- For diagnostic purposes, the result should always be assessed in conjunction with the patient's medical history, clinical examinations and other findings.
- The assay is unaffected by icterus (Bilirubin < 701 µmol/L or < 41 mg/dL), hemolysis (Hb < 0.621 mmol/L or < 1 g/dL), lipemia (Intralipid < 1500 mg/dL), biotin (< 102 nmol/L or < 25 ng/ml), IgG < 2 g/dL and IgM < 0.5 g/dL).
- There is no high dose hook effect at TSH concentrations upto 1000 µmol/ml.
- TSH values may be transiently altered because of non thyroidal illness like several infections, liver disease, renal and heart failure, several burns, trauma and surgery etc. Drugs that decrease TSH values e.g. L-dopa, Glucocorticoid drugs that increase TSH values e.g. Iodine, Lithium, Amiodarone.
- The assay is unaffected by icterus (bilirubin < 633 µmol/L or < 37 mg/dl), hemolysis (Hb < 1.4 mmol/L or < 2.3 g/dl), lipemia (triglycerides < 28.5 mmol/L or 2500 mg/dl) and biotin (< 409 nmol or < 100 ng/ml).
- The assay is unaffected by icterus (bilirubin < 599 µmol/L or < 35 mg/dl), hemolysis (Hb < 1.2 mmol/L or < 2.0 g/dl), lipemia (Intralipid < 1800 mg/dl) and biotin (< 123 nmol or < 30 ng/ml).

End of Report

Dr.S. Chatterjee
 MD, MBBS, FAACC
 (CONSULTANT BIOCHEMIST)

Checked By

Health Check up
PKG10000477,
1 message

Unit of Narayan Memorial Hospital
CIN No. : U85110WB2005PTC104884
GSTIN No. : 19AACCN1707E12S

Narayan Memorial Hospital
Narayan Health Services Pvt. Ltd.)
U85110WB2005PTC104884
19AACCN1707E12S



LABORATORY INVESTIGATION REPORT

Patient Name	: Mrs. SUNITA DAS	Age/Sex	: 46 Year(s) / Female
UHID	: NMHK.2414034	Order Date	: 27/07/2024 09:52
Episode	: OP	Mobile No	: 8961731962
Ref. Doctor	: NMH	DOB	: 01/01/1978
Address	: 7/H/1 HATI BAGAN ROAD, INTALLY S.O., INTALLY Kolkata, West Bengal, 700014	Facility	: NARAYAN MEMORIAL HOSPITAL

Clinical Pathology

Sample No	: 0796185409	Collection Date	: 27/07/24 10:12	Acc Date	: 27/07/2024 11:29	Report Date	: 27/07/24 16:20
-----------	--------------	-----------------	------------------	----------	--------------------	-------------	------------------

URINE FOR R/E

SAMPLE : URINE

PHYSICAL EXAMINATION

VOLUME	25	ml
COLOUR	PALE YELLOW	
APPEARANCE	HAZY	
SPECIFIC GRAVITY	1.015	1.010 - 1.030
REACTION(pH)	ACIDIC (pH - 6.0)	

CHEMICAL EXAMINATION

SUGAR	PRESENT(+++)	ABSENT
ALBUMIN.	PRESENT(TRACE)	
BLOOD	ABSENT	
KETONE	ABSENT	
BILE SALT	ABSENT	
BILE PIGMENTS	ABSENT	

MICROSCOPIC EXAMINATION

PUS CELLS	4-6/HPF	<5/HPF
EPITHELIAL CELLS	8-10/HPF	<20/HPF
RBC	ABSENT	
CAST	ABSENT	ABSENT
CRYSTAL	ABSENT	
OTHERS	MICRO-ORGANISM PRESENT (+)	

Please correlate clinically.

URINE FOR SUGAR FASTING

SAMPLE : URINE

RESULT	PRESENT
--------	---------

End of Report

Ritwika

Print DateTime : 29/07/2024 14:23:38

Print By : PRIYANKA BHATTACHA Page 1 of 2

Registered Office :
582, Diamond Harbour Road
Behala, Kolkata - 700 034

Corporate Office :
Behala Manton, 85, (Mail - 601)
Diamond Harbour Road, Kolkata - 700 034

www.narayanmemorialhospital.com



Scanned with OKEN Scanner



LABORATORY INVESTIGATION REPORT

Patient Name : Mrs. SUNITA DAS

UHID : NMHK.2414034

Episode : OP

Ref. Doctor : NMH

Address : 7/H/1 HATI BAGAN ROAD, INTALLY S.O. , INTALLY
,Kolkata,West Bengal ,700014

Age/Sex : 46 Year(s) / Female

Order Date : 27/07/2024 09:52

Mobile No : 8961731962

DOB : 01/01/1978

Facility : NARAYAN MEMORIAL
HOSPITAL

Dr.S. Chatterjee
MD, MBBS, FAACC
(CONSULTANT BIOCHEMIST)

Dr.Ritwika Dabral
MBBS, MD (Pathology)
(Consultant Pathologist)

RegNo: WBMC 92599

Checked By





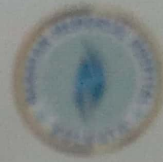

DIAGNOSTICS REPORT

Patient Name	Ms. SUNETA DAS	Order Date	27/07/2024 09:52
Age/Sex	46 Years/Female	Report Date	28/07/2024 12:04
UHID	4044_201409	Facility	NARAYAN MEMORIAL HOSPITAL
Ref. Doctor	9991	Mobile	9991711962
Address	77(1) 1ST FLOOR ROAD, INTALLY S.O., INTALLY Kolkata, West Bengal, 700014		

USG REPORT OF BREAST (SCREENING)

Both breasts were scanned quadrantwise using a high frequency probe.

Both breasts revealed normal parenchymal architecture.

No obvious focal mass lesion seen.

No microcalcifications are seen.

Bilateral axillary regions appear normal.

No significant enlarged lymph nodes seen in either axillary region.

IMPRESSION : No obvious abnormality seen in either breast.

Please correlate clinically.

Dr. ANAND KUMAR DAS
MBBS, DNB

Consultant Radiologist

Reg. No. 17659

Narayan Memorial Hospital

(A Unit of Narayan Health Services Pvt. Ltd.)

CIN No. : U85110WB2005PTC104884

GSTIN No. : 19AACCN1707E1ZS



DIAGNOSTICS REPORT

Patient Name : Mrs. SUNITA DAS
Age/Sex : 46 Year(s)/Female
UHID : NMHK.2414034
Ref. Doctor : NMH
Address : 7/H/1 HATT BAGAN
ROAD, INTALLY S.O.,
INTALLY, Kolkata, West Bengal,
700014

Order Date : 27/07/2024 09:52
Report Date : 27/07/2024 16:52
Facility : NARAYAN MEMORIAL
HOSPITAL
Mobile : 8961731962
HCU

ELECTROCARDIOGRAM REPORT (ECG)

HR : 78 bpm
Rhythm : Sinus
P wave : Normal
PR Interval : 136 msec
QRS axis : Normal
QRS duration : 68 msec
QRS configuration : Normal
T wave : Normal
ST segment : Isoelectric
QTc : 428 msec
QT : 372 msec

IMPRESSION

- Sinus rhythm.
- Within normal limits.
Clinical correlation please.

Dr. Sudip Chakraborty
MBBS, DIP (Preventative Cardiology)
fellow Clinical

RegNo: 56285

Registered Office :
582, Diamond Harbour Road
Behala, Kolkata - 700 034

Date Time : 27/07/2024 16:56:47
Behala Mantion, 85, (Mail - 601)
Diamond Harbour Road, Kolkata - 700 034

Ph : 033 6640 0000 | Mob : +91 62921 95051 | E-mail : contact@nmh.org.in

Print By : Kajori Chakraborty
www.narayanmemorialhospital.com

Follow us on



Scanned with OKEN Scanner

HR 78/min

Axis:

SINUS RHYTHM

P 49°

NORMAL ECG

Intervals:

QRS 41°

6.02

RR 769 ms

T 21°

UNCONFIRMED REPORT

P 98 ms

PR 136 ms

P (II) 0.13 mV

QRS 68 ms

S (V1) -0.84 mV

QT 372 ms

R (V5) 0.86 mV

QTC 428 ms

Sokol. 1.95 mV

(Bazett)

10 mm/mV

10 mm/mV



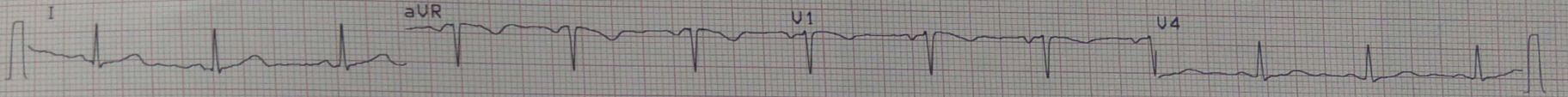

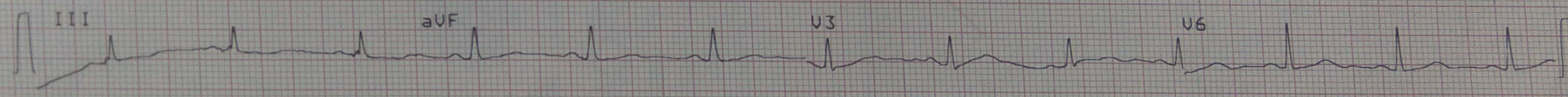

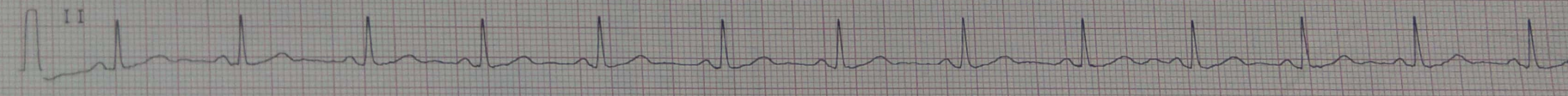

10 mm/mV

COPY

25 mm/s

SCHILLER 0.05-25 Hz F50 SSF SBS 27.07.2024 10:41:43

NARAYAN MEMORIAL HOSPITAL, BEHALA

Part No.2.157017M AT-102plus 1.25 Ct 1.8E

Narayan Memorial Hospital

(A Unit of Narayan Health Services Pvt. Ltd.)

CIN No. : U85110WB2005PTC104884

GSTIN No. : 19AACCN1707E1ZS



DIAGNOSTICS REPORT

Patient Name	: Mrs. SUNITA DAS	Order Date	: 27/07/2024 09:52
Age/Sex	: 46 Year(s)/Female	Report Date	: 27/07/2024 18:27
UHID	: NMHK.2414034	Facility	: NARAYAN MEMORIAL HOSPITAL
Ref. Doctor	: NMH	Mobile	: 8961731962
Address	: 7/H/1 HATI BAGAN ROAD, INTALLY S.O., INTALLY, Kolkata, West Bengal, 700014		

CHEST X-RAY REPORT OF PA VIEW

Lung fields are clear. No focal parenchymal opacity is seen.
No appreciable pleural thickening / calcification is noted.
Costo-phrenic angles are normal.
Cardiac shadow appears normal.
Bilateral hilar shadows are normal.
Both domes of diaphragm are normal.
No obvious bony abnormality is seen.
Trachea is central in position.

Dr. KANISHKA MUKHERJEE
MBBS, MD (Rad. Diag.)

RegNo: 74523

Print Date Time : 29/07/2024 14:24:36

Print By : PRIYANKA BHATTACHAR
Page 1 of 1

Registered Office :
582, Diamond Harbour Road
Behala, Kolkata - 700 034

Corporate Office :
Behala Manton, 85, (Mail - 601)
Diamond Harbour Road, Kolkata - 700 034

Ph : 033 6640 0000 | Mob : +91 62921 95051 | E-mail : contact@nmh.org.in

www.narayanmemorialhospital.com

Follow us on     



Narayan Memorial Hospital

(A Unit of Narayan Health Services Pvt. Ltd.)

CIN No. : U85110WB2005PTC104884

GSTIN No. : 19AAACCN1707E1ZS



DIAGNOSTICS REPORT

Patient Name	: Mrs. SUNITTA DAS	Order Date	: 27/07/2024 09:52
Age/Sex	: 46 Year(s)/Female	Report Date	: 28/07/2024 18:04
UHID	: NMHK,2414034	Facility	: NARAYAN MEMORIAL HOSPITAL
Ref. Doctor	: NMMH	Mobile	: 8961731962
Address	: 7/H/1 HATT BAGAN ROAD, INTALLY S.O., INTALLY, Kolkata, West Bengal, 700014		

USG REPORT OF BREAST (SCREENING)

Both breasts were scanned quadrantwise using a high frequency probe.

Both breasts revealed normal parenchymal echotexture.

No obvious focal mass lesion seen.

No microcalcifications are seen.

Bilateral retroareolar regions appear normal.

No significant enlarged lymph nodes seen in either axillary region.

IMPRESSION : No obvious abnormality seen in either breast.

Please correlate clinically.

DR.MADHUSHREE RAY NASKAR
MBBS,DMRD

Consultant Radiologist

RegNo: 57032

Print Date Time : 29/07/2024 14:24:59

Print By : PRIYANKA BHATTACHAR

Page 1 of 1

Sistered Office :
Diamond Harbour Road
Kolkata - 700 034

Corporate Office :
Behala Manton, 85, (Mail - 601)
Diamond Harbour Road, Kolkata - 700 034

www.narayanmemorialhospital.com
Follow us on



Scanned with OKEN Scanner