

Patient Name: Mr. DOLAT RAM 43 YRS 43/M

5 Seconds ECG Report

February 24, 2024

PR Interval: 0.14 sec

RR Interval: 0.90 sec

HR : 66 bpm BP : 0 / 0 mmHg

Time: 12:11:49

QRS Duration : 0.072 Sec

P-QRS-T Axis (55)-(46)-(21) deg

I (0.61)

V1 (0.29)

II (0.61)

V2 (1.00)

III (0.06)

V3 (1.13)

aVR (-0.61)

V4 (0.52)

aVL (0.26)

V5 (0.95)

aVF (0.35)

V6 (0.82)

INTERPRETATION

Sinus Rhythm, PR is normal, Normal QRS Width, Normal QT interval, QRS Axis is normal.
T wave inversion in Lead III,
Otherwise Normal ECG

DR
MD

*Unconfirmed Reporting, Refer to Clinician

Consultant Radiologist & Sonologist

Dr. Roopa Goyal

(Radio-Diagnosis)

GOYAL
DIAGNOSTICS

4-D ULTRASOUND * COLOUR DOPPLER

OP NO. 16-17, 1ST FLOOR SHOPPING CENTRE, OPP. JLN HOSPITAL, AJMER -305 001 PHONE : 2428948

NAME - DAULAT RAM AGE- 43 YRS DATE - 24-02-24

REF BY-

SKIAGRAM CHEST PA VIEW

BOTH CP ANGLES ARE CLEAR

CARDIAC SIZE IS WITHIN NORMAL LIMITS

LUNG FIELDS ARE CLEAR

NAD IN HEART AND LUNGS

Dr. ROOPA GOYAL M.B.B.S., M.D.
Consultant Radiologist & Sonologist
RMC No. - 14507/15600

लिंग परिक्षण करवाना जघन्य अपराध है। इसकी शिकायत 104 टोल फ्री सेवा पर की जा सकती है।

TMT ECHOCARDIOGRAPHY SPIROMETRY DIGITAL X-RAY BMD OPG MAMMOGRAPHY CLINICAL LAB. PAP SMEAR FNAC
DIS. FINDING SHOULD ALWAYS BE CO-RELATED WITH THE CLINICAL AND OTHER INVESTIGATION FINDING WHERE APPLICABLE THIS REPORT IN NOT MEANT FOR MEDICO-LEGAL PURPOSE.

DATE : 24-02-24

REF BY :

NAME : DOULAT RAM
AGE : 43 yrs
SEX : Male

INTERPRETATION SUMMARY
NORMAL CHAMBER DIMENSIONS
INTACT IAS/ IVS
ALL VALVES ARE NORMAL.

TRICUSPID TR
RVSP 25 MM HG
ELECTRO RWMA : LVEF 65 %
NO CLOT, VEGETATION.
NO PERICARDIAL EFFUSION.
NORMAL PERICARDIUM .
DIAMETER OF MAIN PULMONARY ARTERY 18 MM

MODE/2D MEASUREMENTS (MM) & CALCULATIONS (ML)

LA DIA	38.1	LVEDV	
LA DIA	24.5	LVESV	-
LA DIA	---	SV	35%
LA DIA	10.9	F.S	65%
LA DIA	14.9	EF	-
LA DIA	10.2	C.O	-
LA DIA	14.0	MITRAL VALVE	-
LA DIA	30.1	EF SLOPE	-
LA DIA	30.5	OPENING AMPLITUDE	-
LA DIA	-	E.P.S.S	-

DOPPLER MEASUREMENTS & CALCULATIONS:

STRUCTURE	MORPHOLOGY	VELOCITY(cm/sec.)	GRADIENT P/M	REGURGITATION
MITRAL VALVE	NORMAL	E- 125 A- 78	-	NIL
TRICUSPID VALVE	NORMAL	202	-	MILD
PUL VALVE	NORMAL	171	-	NIL
AORTIC VALVE	NORMAL	136	-	NIL

PULMONARY ARTERY	MITRAL VALVE AREA (BY P 1/2 T)
PEAK ACCELERATION TIME	PRESSURE HALF TIME
SYSTOLIC PRESSURE 25 MM HG	MVA

ROOPA GOYAL (M.B.B.S., M.D.)
Consultant Radiologist & Sonologist
RMC No-004507/15600

एक लिंग परीक्षण करवाना जघन्य अपराध है। इसकी शिकायत 104 टोल फ्री सेवा पर की जा सकती है।

FOR TMT ECHOCARDIOGRAPHY SPIROMETRY DIGITAL X-RAY BMD OPG MAMMOGRAPHY CLINICAL LAB. PAP SMEAR FNAC
DIAGNOSIS, FINDING SHOULD ALWAYS BE CO-RELATED WITH THE CLINICAL AND OTHER INVESTIGATION FINDING WHERE APPLICABLE THIS REPORT IS NOT MEANT FOR MEDICO-LEGAL PURPOSE.

Consultant Radiologist & Sonologist

r. Roopa Goyal

(Radio-Diagnosis)

GOYAL
DIAGNOSTICS
4-D ULTRASOUND * COLOUR DOPPLER

OP NO. 16-17, 1ST FLOOR SHOPPING CENTRE, OPP. JLN HOSPITAL, AJMER -305 001 PHONE : 2428948

NAME - Daulat ram AGE - 43 Yrs Date - 24-02-24
REF BY --

USG ABDOMEN-PELVIS

LIVER : is enlarged and bright 15.7 cm and shows homogeneous echotexture.
No evidence of intrahepatic biliary radicles dilatation / focal space occupying lesion.
The portal vein and common bile duct show normal caliber.

GALL BLADDER : distended and shows smooth walls. No evidence of sludge/ calculus .
No evidence of pericholecystic collection.

SPLEEN: Normal in size and shows normal echopattern.

PANCREAS: Normal in size , shape and position. Parenchyma is homogeneous.

RT.KIDNEY- Normal in size, shape and position . Measures :-- 9.9 x 4.4 cm
Cortex is homogeneous. Corticomedullary differentiation is maintained.
pelvicalyceal system is not dilated.
No evidence of any calculus is Seen .

LT. KIDNEY- Normal in size, shape and position. Measures :-- 10.1 x 4.8 cm
Cortex is homogeneous. Corticomedullary differentiation is maintained.
pelvicalyceal system is not dilated.
No evidence of any calculus is Seen .

URINARY BLADDER : is distended with Smooth walls.
No evidence of diverticulum or calculus is Seen .

PROSTATE: is Normal in size 13.4 gms and shows normal homogeneous echotexture

IMPRESSION:-

- Enlarged fatty Liver .
- Rest of the abdominal organs are within normal limits.

(Adv- clinical correlation , further evaluation)

Please note :- This is professional opinion only and not the final diagnosis as science of radiology is based on interpretation of various shadows produced by both normal and abnormal structures . Dissimilar diverse diseases may produce similar shadows and vice versa , hence no us finding is path genomic .
All findings are only S/O , hence advice These findings are observations at the time of study.
Findings can change any time. In case of any disparity between clinical and sonography, X ray findings. Please send patient again for review Free of Cost
This report is not valid for medico-legal purpose subject to Ajmer and jurisdiction only .

Dr. ROOPA GOYAL (M.B.B.S., M.D.)
Consultant Radiologist & Sonologist
RMC No. 054507/15600

लिंग परिक्षण करवाना जघन्य अपराध है। इसकी शिकायत 104 टोल फ्री सेवा पर की जा सकती है।

R TMT ECHOCARDIOGRAPHY SPIROMETRY DIGITAL X-RAY BMD OPG MAMMOGRAPHY CLINICAL LAB. PAP SMEAR FNAC
OSIS, FINDING SHOULD ALWAYS BE CO-RELATED WITH THE CLINICAL AND OTHER INVESTIGATION FINDING WHERE APPLICABLE THIS REPORT IN NOT MEANT FOR MEDICO-LEGAL PURPOSE.


Unique Identification Authority of India
 IT: 0: सूर्य राम दुदी, कालवा, कोटावा
 IT: मोर्गा,
 राजस्थान - 341502
 Address: S/O: Rupa Ram Dudi, Kalwa,
 Kalwa Bara, Nargaon,
 Rajasthan - 341502
 8875 2893 6063
 पोस्टल सेवा - 200-111
 www.uidai.gov.in

Consular Registration Certificate
 Reg. No. - 00350715600


भारत सरकार
 Government of India
 सूर्य राम दुदी
 Dolat Ram Dudi
 सूर्य सिंग/ DOB: 11/07/1980
 लिंग / MALE
 8875 2893 6063
 भारत सरकार, मेरी पहचान





   GPS Map Camera



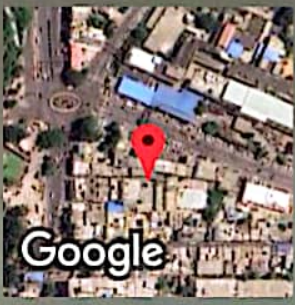

Ajmer, Rajasthan, India
FJ9M+XHX, JIn Hospital Rd, Kala Bagh, Ajmer, Rajasthan 305001, India
Lat 26.469966°
Long 74.633973°
24/02/24 12:47 PM GMT +05:30

Patient Name : DOLAT RAM

Age / Gender : 43 years / Male

Endo ID : 173338

Organization : Goyal Diagnostics Profile

Referral : MEDIWHEEL

Collected Date & Time : Feb 24, 2024, 01:21 p.m.

Reported Date & Time : Feb 24, 2024, 03:22 p.m.

Sample ID :



240550082



Test Description	Value(s)	Unit(s)	Reference Range
HAEMATOLOGY			
Hemoglobin (HB)	14.4	gm/dl	13.5 - 18.0
Erythrocyte (RBC) Count	5.04	mil/cu.mm	4.7 - 6.0
Packed Cell Volume (PCV)	45.9	%	42 - 52
Mean Cell Volume (MCV)	91.1	FL	78 - 100
Mean Cell Haemoglobin (MCH)	28.5	Pg	27 - 31
Mean Corpuscular Hb Conc. (MCHC)	31.3	g/dl	32 - 36
Red Cell Distribution Width (RDW)	14.0	%	11.5 - 14.0
Total Leucocytes Count (WBC)	7100	Cell/cu.mm	4000 - 10000
Neutrophils	57	%	40 - 80
Lymphocytes	38	%	20 - 40
Monocytes	03	%	2 - 10
Eosinophils	02	%	1-6
Basophils	00	%	0-1
Mean Platelet Volume (MPV)	8.3	fL	7.2 - 11.7
PCT	0.24	%	0.2 - 0.5
Platelet Count	292	10 ³ /ul	150 - 450

END OF REPORT

Dr. Kusum Heda
M.D.(Patho.)

Dr. Nishi Prasad
M.D.(Patho.)

Consultant Radiologist & Sonologist

Dr. Roopa Goyal

MD (Radio-Diagnosis)

GOYAL
DIAGNOSTICS
4-D ULTRASOUND • COLOUR DOPPLER

SHOP NO. 16-17, 1ST FLOOR SHOPPING CENTRE, OPP. JLN HOSPITAL, AJMER -305 001 PHONE : 2428948

Patient Name : DOLAT RAM

Age / Gender : 43 years / Male

Endo ID : 173338

Organization : Goyal Diagnostics Profile

Referral : MEDIWHEEL



Collected Date & Time : Feb 24, 2024, 01:21 p.m.

Reported Date & Time : Feb 24, 2024, 03:23 p.m.

Sample ID :



240550082

Test Description	Value(s)	Unit(s)	Reference Range
------------------	----------	---------	-----------------

HAEMATOLOGY

ESR	10	mm	0 - 20
-----	----	----	--------

END OF REPORT

Dr. Kusum Heda
M.D.(Patho.)

Dr. Nishi Prasad
M.D.(Patho.)

Patient Name : DOLAT RAM

Age / Gender : 43 years / Male

Endo ID : 173338

Organization : Goyal Diagnostics Profile

Referral : MEDIWHEEL

Collected Date & Time : Feb 24, 2024, 01:21 p.m.

Reported Date & Time : Feb 24, 2024, 03:36 p.m.

Sample ID :



240550082

Test Description	Value(s)	Unit(s)	Reference Range
------------------	----------	---------	-----------------

CLINICAL PATHOLOGY

General Examination

Colour	Pale yellow		Pale Yellow
Transparency (Appearance)	Clear		Clear
Reaction (pH)	Alkaline		Acidic / Alkaline
Specific gravity	1.010		1.005-1.030

Chemical Examination

Urine Protein (Albumin)	NIL		NIL
Urine Glucose (Sugar)	NIL		NIL

Microscopic Examination

Pus cells (WBCs)	5-7	/hpf	0-4
Epithelial cells	3-4	/hpf	0-5
Red blood cells	NIL	/hpf	NIL
Crystals	Absent		Absent
Cast	Absent		Absent
Amorphous deposits	Absent		Absent
Bacteria	Absent		Absent
Yeast cells	Absent		Absent
Other	Absent		Absent

END OF REPORT

Dr. Kusum Heda
M.D.(Patho.)

Dr. Nishi Prasad
M.D.(Patho.)

Consultant Radiologist & Sonologist

Dr. Roopa Goyal

MD (Radio-Diagnosis)

GOYAL
DIAGNOSTICS
4-D ULTRASOUND • COLOUR DOPPLER

SHOP NO. 16-17, 1ST FLOOR SHOPPING CENTRE, OPP. JLN HOSPITAL, AJMER -305 001 PHONE : 2428948

Patient Name : DOLAT RAM

Age / Gender : 43 years / Male

Endo ID : 173338

Organization : Goyal Diagnostics Profile

Referral : MEDIWHEEL

Collected Date & Time : Feb 24, 2024, 01:21 p.m.

Reported Date & Time : Feb 24, 2024, 04:17 p.m.

Sample ID :



240550082



Test Description	Value(s)	Unit(s)	Reference Range
------------------	----------	---------	-----------------

HAEMATOLOGY

BLOOD GROUP ABO AND RHTYPE

'O' POSITIVE

Method : Gel Technique & Tube Agglutination

Medical Remark :

The blood group done is forward blood group only. In case of any discrepancy kindly contact the lab

END OF REPORT

Dr. Kusum Heda
M.D.(Patho.)

Dr. Nishi Prasad
M.D.(Patho.)

Patient Name : DOLAT RAM

Age / Gender : 43 years / Male

Endo ID : 173338

Organization : Goyal Diagnostics Profile

Referral : MEDIWHEEL

Collected Date & Time : Feb 24, 2024, 01:21 p.m.

Reported Date & Time : Feb 24, 2024, 03:04 p.m.

Sample ID :



240550082

Test Description	Value(s)	Unit(s)	Reference Range
------------------	----------	---------	-----------------

BIOCHEMISTRY

LIPID PROFILE

Cholesterol Total Method : ENZYMETIC COLORIMETRIC METHOD CHOD - POD	254.0	mg/dL	130 -250
Triglycerides Method : ENZYMETIC COLORIMETRIC	225.8	mg/dL	60 -170
HDL Cholesterol Method : PHOSPHOTUNGSTIC ACID	45.3	mg/dL	Normal: 40-60 Major Risk for Heart: > 60
VLDL Cholesterol Method : Calculated	45.16	mg/dL	6 - 38
LDL Cholesterol Method : Calculated	163.54	mg/dL	Optimal < 100 Near / Above Optimal 100-129 Borderline High 130-159 High 160-189 Very High >or = 190
CHOL/HDL Ratio Method : Calculated	5.61		2.6-4.9
LDL/HDL Ratio Method : Calculated	3.61		0.5-3.4

END OF REPORT

Dr. Kusum Heda
M.D.(Patho.)

Dr. Nishi Prasad
M.D.(Patho.)

Patient Name : DOLAT RAM

Age / Gender : 43 years / Male

Endo ID : 173338

Organization : Goyal Diagnostics Profile

Referral : MEDIWHEEL

Collected Date & Time : Feb 24, 2024, 01:21 p.m.

Reported Date & Time : Feb 24, 2024, 03:22 p.m.

Sample ID :



240550082

Test Description	Value(s)	Unit(s)	Reference Range
------------------	----------	---------	-----------------

BIOCHEMISTRY

LIVER FUNCTION TEST

Bilirubin - Total	0.82	gm/dl	0.0 - 1.20
Bilirubin - Direct	0.16	mg/dL	0.00 - 0.30
Bilirubin - Indirect	0.66	mg/dL	0.1 - 1.0
Method : Calculated			
ASPARTATE AMINO TRANSFERASE (SGOT-AST)	34.2	U/L	5.0-40.0
Method : IFCC with Serum			
ALANINE AMINO TRANSFERASE (SGPT-ALT)	46.2	U/L	5.0 - 40.0
Method : IFCC with POD Serum			
Alkaline Phosphatase	95.6	U/L	MALE & FEMALE
Method : IFCC with Serum			4-19 YEAR: 54-369 U/L
			20-59 YEAR: 42-98 U/L
			>60 YEAR: 53-141 U/L
Total Protein	6.85	g/dL	6.00 - 8.00
Method : Biuret, with Serum			
Albumin	3.52	g/dL	3.40 - 5.50
Method : Tech; BCG with Serum			
Globulin	3.33	g/dL	1.5 - 3.5
Method : Calculated			
A/G Ratio	1.06		1.5 - 2.5
Method : Calculated			

END OF REPORT

Dr. Kusum Heda
M.D.(Patho.)

Dr. Nishi Prasad
M.D.(Patho.)

Patient Name : DOLAT RAM

Age / Gender : 43 years / Male

Endo ID : 173338

Organization : Goyal Diagnostics Profile

Referral : MEDIWHEEL

Collected Date & Time : Feb 24, 2024, 01:21 p.m.

Reported Date & Time : Feb 24, 2024, 03:23 p.m.

Sample ID :



240550082

Test Description	Value(s)	Unit(s)	Reference Range
------------------	----------	---------	-----------------

HAEMATOLOGY

HbA1c (GLYCOSYLATED HEMOGLOBIN)

5.5

%

> 8% Action Suggested

7 - 8 % Good Control

6 - 7 % Near Normal Glycemia

< 6% Normal level

BLOOD

Method : Nephelometry Methodology

Instrument: Mispa i2

Clinical Information:

Glycated hemoglobin measurement is not appropriate where there has been a change in diet or treatment within 6 weeks. Hence, people with recent blood loss, hemolytic anemia, or genetic differences in the hemoglobin molecule (hemoglobinopathy and Hb variants viz: HbS, HbC, HbE, HbD, elevated HbF, as well as those that have donated blood recently, are not suitable for this test. Conditions associated with false increased HbA1C values: HbF, Uremia, Lead Poisoning, Hypertriglyceridemia, Alcoholism, Opiate addiction, Iron deficiency state, Postsplenectomy, Hyperbilirubinemia, Chronic aspirin therapy. Conditions associated with false low HbA1C values: HbS, HbC, Hemolytic anemia, Pregnancy, Acute or chronic blood loss

AVERAGE BLOOD GLUCOSE

111.15

90 - 120 Very Good Control

121 - 150 Adequate Control

151 - 180 Sub-optimal Control

181 - 210 Poor Control

> 211 Very Poor Control

END OF REPORT

Dr. Kusum Heda
M.D.(Patho.)

Dr. Nishi Prasad
M.D.(Patho.)

Patient Name : DOLAT RAM

Age / Gender : 43 years / Male

Endo ID : 173338

Organization : Goyal Diagnostics Profile

Referral : MEDIWHEEL

Collected Date & Time : Feb 24, 2024, 01:21 p.m.

Reported Date & Time : Feb 24, 2024, 03:23 p.m.

Sample ID :



240550082

Test Description	Value(s)	Unit(s)	Reference Range
IMMUNOLOGY			
T3-Triiodothyronine Method : CHEMILUMINOSCECE	1.26	ng/mL	0.60-1.81
T4-Thyroxine Method : CHEMILUMINOSCECE	9.2	ug/dL	4.5 - 10.9
TSH -ULTRA SENSITIVE Method : CHEMILUMINOSCECE	1.88	uIU/mL	0.35 - 5.50

Interpretation:

TSH measurement is useful in screening and diagnosis for euthyroidism, hyperthyroidism and hypothyroidism. TSH levels may be affected by acute illness and drugs like doapmine and glucocorticoids. Low or undetectable TSH is suggestive of graves disease TSH between 5.5 to 15.0 with normal T3 T4 indicates impaired thyroid hormone or subclinical hypothyroidism or normal T3 T4 with slightly low TSH suggests subclinical Hyperthyroidism. TSH suppression does not reflect severity of hyperthyroidism therefore , measurement of FT3 FT4 is important. FreeT3 is first hormone to increase in early Hyperthyroidism. Only TSH level can prove to be misleading in patients on treatment. Therefore FreeT3 , FreeT4 along with TSH should be checked.

****END OF REPORT****

Dr. Kusum Heda
M.D.(Patho.)

Dr. Nishi Prasad
M.D.(Patho.)

Consultant Radiologist & Sonologist

Dr. Roopa Goyal

MD (Radio-Diagnosis)

GOYAL
DIAGNOSTICS
4-D ULTRASOUND • COLOUR DOPPLER

SHOP NO. 16-17, 1ST FLOOR SHOPPING CENTRE, OPP. JLN HOSPITAL, AJMER -305 001 PHONE : 2428948

Patient Name : DOLAT RAM

Age / Gender : 43 years / Male

Endo ID : 173338

Organization : Goyal Diagnostics Profile

Referral : MEDIWHEEL

Collected Date & Time : Feb 24, 2024, 01:21 p.m.

Reported Date & Time : Feb 24, 2024, 03:23 p.m.

Sample ID :





240550082



Test Description	Value(s)	Unit(s)	Reference Range
------------------	----------	---------	-----------------

BIOCHEMISTRY

Urea Method : Uricase	25.1	mg/dL	10.0 - 40.0
CREATININE Method : Serum, Jaffe	0.68	mg/dL	0.60 - 1.40

END OF REPORT

Dr. Kusum Heda
M.D.(Patho.)

Dr. Nishi Prasad
M.D.(Patho.)

Consultant Radiologist & Sonologist

Dr. Roopa Goyal

MD (Radio-Diagnosis)

GOYAL
DIAGNOSTICS
4-D ULTRASOUND • COLOUR DOPPLER

SHOP NO. 16-17, 1ST FLOOR SHOPPING CENTRE, OPP. JLN HOSPITAL, AJMER -305 001 PHONE : 2428948

Patient Name : DOLAT RAM

Age / Gender : 43 years / Male

Endo ID : 173338

Organization : Goyal Diagnostics Profile

Referral : MEDIWHEEL



Collected Date & Time : Feb 24, 2024, 01:21 p.m.

Reported Date & Time : Feb 24, 2024, 03:23 p.m.

Sample ID :





240550082

Test Description	Value(s)	Unit(s)	Reference Range
------------------	----------	---------	-----------------

BIOCHEMISTRY

Uric Acid	6.9	mg/dL	3.5-7.0
Method : Uricase, Colorimetric			

END OF REPORT

Dr. Kusum Heda
M.D.(Patho.)

Dr. Nishi Prasad
M.D.(Patho.)

Consultant Radiologist & Sonologist

Dr. Roopa Goyal

MD (Radio-Diagnosis)

GOYAL
DIAGNOSTICS
4-D ULTRASOUND • COLOUR DOPPLER

SHOP NO. 16-17, 1ST FLOOR SHOPPING CENTRE, OPP. JLN HOSPITAL, AJMER -305 001 PHONE : 2428948

Patient Name : DOLAT RAM

Age / Gender : 43 years / Male

Endo ID : 173338

Organization : Goyal Diagnostics Profile

Referral : MEDIWHEEL



Collected Date & Time : Feb 24, 2024, 01:21 p.m.

Reported Date & Time : Feb 24, 2024, 03:23 p.m.

Sample ID :



240550082

Test Description	Value(s)	Unit(s)	Reference Range
------------------	----------	---------	-----------------

BIOCHEMISTRY

Calcium	9.2	mg/dL	8.50 - 10.20
Method : Arsenazo III			

END OF REPORT

Dr. Kusum Heda
M.D.(Patho.)

Dr. Nishi Prasad
M.D.(Patho.)

Consultant Radiologist & Sonologist

Dr. Roopa Goyal

MD (Radio-Diagnosis)

GOYAL
DIAGNOSTICS
4-D ULTRASOUND • COLOUR DOPPLER

SHOP NO. 16-17, 1ST FLOOR SHOPPING CENTRE, OPP. JLN HOSPITAL, AJMER -305 001 PHONE : 2428948

Patient Name : DOLAT RAM

Age / Gender : 43 years / Male

Endo ID : 173338

Organization : Goyal Diagnostics Profile

Referral : MEDIWHEEL



Collected Date & Time : Feb 24, 2024, 01:21 p.m.

Reported Date & Time : Feb 24, 2024, 03:22 p.m.

Sample ID :



240550082

Test Description	Value(s)	Unit(s)	Reference Range
------------------	----------	---------	-----------------

BIOCHEMISTRY

Glucose fasting Method : Fluoride Plasma-F, Hexokinase	95.5	mg/dL	70.0-110.0
---	------	-------	------------

END OF REPORT

Dr. Kusum Heda
M.D.(Patho.)

Dr. Nishi Prasad
M.D.(Patho.)

Consultant Radiologist & Sonologist

Dr. Roopa Goyal

MD (Radio-Diagnosis)

GOYAL
DIAGNOSTICS
4-D ULTRASOUND • COLOUR DOPPLER

SHOP NO. 16-17, 1ST FLOOR SHOPPING CENTRE, OPP. JLN HOSPITAL, AJMER -305 001 PHONE : 2428948

Patient Name : DOLAT RAM

Age / Gender : 43 years / Male

Endo ID : 173338

Organization : Goyal Diagnostics Profile

Referral : MEDIWHEEL



Collected Date & Time : Feb 24, 2024, 04:51 p.m.

Reported Date & Time : Feb 24, 2024, 05:23 p.m.

Sample ID :



240550177

Test Description	Value(s)	Unit(s)	Reference Range
------------------	----------	---------	-----------------

BIOCHEMISTRY

Blood Glucose-Post Prandial Method : Hexokinase	118.9	mg/dL	70 - 140
--	-------	-------	----------

END OF REPORT

Dr. Kusum Heda
M.D.(Patho.)

Dr. Nishi Prasad
M.D.(Patho.)