

TI-004 (10/21-010) 2011-01-05 23:39



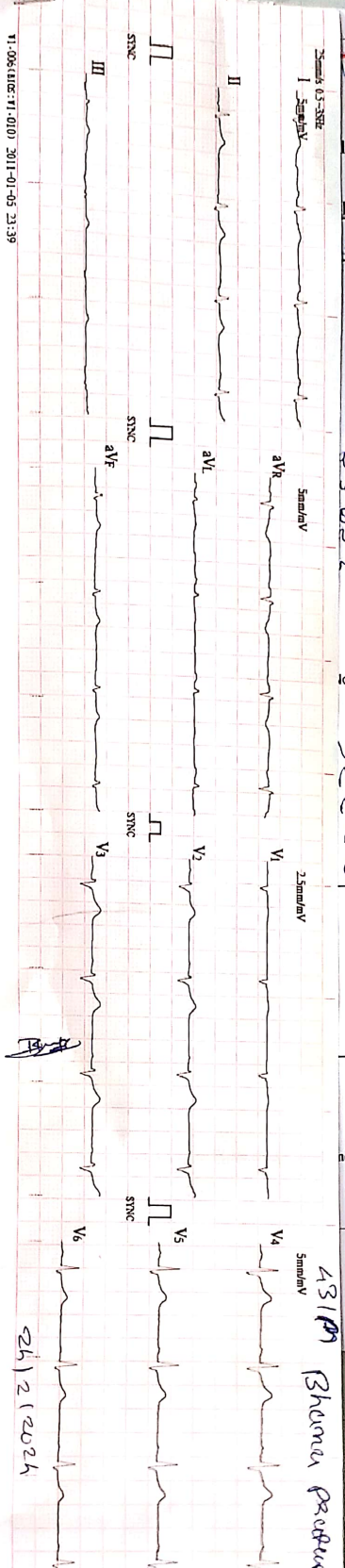

43/100  
Bhuma Praveer Singh  
26/2/2024

HR : 79  
R-R : 157  
P-R : 172  
QRS : 101  
QT/QTc : 371/423  
P/QRS/T : 31 - 141 158  
RS/ST : 0.960 0.770 mV  
RV5-SV1 : 1.730 mV

Stines line:   
High Artrial:  **Praveer Singh Vaidya**  
SI-S2-S3 Path:  **Dr. V. P. C.**  
Associate Consultant-Cardiology  
Reg. No: G-50510

Unconfirmed report verified by: \_\_\_\_\_



# Heart & General Clinic

Icure Heart & Diet Clinic, 402, Epsilon tower, opp Pasha bhai park, Race course, Vadodara

## :: PERSONAL HEALTH REPORT ::

Bhama Prakash Singh		11/26/2024
		SR. NO. SEX. male AGE 43 years HEIGHT 168 cm WEIGHT 68 k.g.

### HISTORY

Present History : No  
 Past Illness History : No Diabetes/Hypertension/Tuberculosis/Asthma/Epilepsy  
 Past Occupational History : No  
 Family History : mother - Diabetes  
 Personal History : No  
 Addiction : No Tobacco/Gutkha/Smoking/Alcohol

### GENERAL EXAMINATION

T.P.R. : 74/min B.P. : 122/80 mm Hg  
 Pallor/Icterus/Cyanosis/Varicosity/Lymph Nodes/Thyroid/Oedema/NVE/Other :

### SYSTEMIC EXAMINATION

R.S. : NAD  
 C.V.S : NAD  
 C.N.S : NAD  
 A.S. : NAD  
 Musculo-skelet System : NAD

E.N.T. Ex. NAD Dental Ex. NAD Skin Ex. NAD Psychic Ex. NAD	ACUITY OF VISION		RT EYE 11.15	LT EYE 11.15
	Without Glass	DISTANT	6/6	6/6
		Near	6/6	6/6
	With Glass	DISTANT	6/6	6/6
Near		6/6	6/6	
COLOUR BLINDNESS		NAD		

### REMARK

### ADVICE

The Worker is FIT / UNFIT for the assigned job.



Dr. Krishna P. Vaidya  
 MD, PGCC  
 Associate Consultant - Cardiology  
 Reg. No. G-50510

DR. KRISH VAIDYA

MD G-50510, CH



**301 Trivia complex, near Natubhai circle, Racecourse Road**

**Name** : BHANU PRATAP SINGH  
**Ref By** : ICURE HEART & DIET CLINIC

**Age/Sex** : 43 Yrs./M  
**Date** : 24/02/2024  
**Report ID.** : 9

**HAEMOGRAM PROFILE**

<u>TEST</u>	<u>RESULT</u>	<u>UNIT</u>	<u>METHOD</u>	<u>REFERENCE INTERVAL</u>
<b><u>BLOOD COUNTS &amp; INDICES</u></b>				
Haemoglobin	: 14.10	gm%		13.5 - 17.0 gm%
Total RBC	: 4.82	mill/cmm		4.6 - 6.2 mill/cmm
PCV	: 44.00	%		40 - 54 %
MCV	: 91.28	fL		80 - 96 fL
MCH	: 29.25	pg		27 - 31 pg
MCHC	: 32.04	%		32 - 36 %
RDW	: 14.00	%		10 - 15 %
Total WBC	: 8,300	/cmm		4,000 - 11,000/cmm
Platelet Count	: 2,90,000	/cmm		1.5 - 4.0 Lac/cmm.
<b><u>DIFFERENTIAL LEUCOCYTES COUNT</u></b>				
Band Cells	: 00	%		00 - 06 %
Neutrophils	: 55	%		55 - 70 %
Lymphocytes	: 40	%		20 - 40 %
Eosinophils	: 02	%		01 - 06 %
Monocytes	: 03	%		02 - 08 %
Basophils	: 00	%		00 - 01 %
Platelet In Smear	: ADEQUATE			
<b><u>ERYTHROCYTES SEDIMENTATION RATE</u></b>				
ESR After 1st Hour	: <b>18</b>	mm	Westergren	01 - 07 mm
Blood Group	: " B "			
Rh Factor (Anti D.)	: " POSITIVE "			

*(By Fully Automated Cell Counter Sysmex KX - 21, Japan)*

END OF REPORT



  
**Heart & General Clinic**

**301 Trivia complex, near Natubhai circle, Racecourse Road**

**Name** : BHANU PRATAP SINGH  
**Ref By** : ICURE HEART & DIET CLINIC

**Age/Sex** : 43 Yrs./M  
**Date** : 24/02/2024  
**Report ID.** : 9

**BIOCHEMISTRY**

<u>TEST</u>	<u>RESULT</u>	<u>UNIT</u>	<u>REFERENCE INTERVAL</u>
Blood Urea	: 29.00	mg/dL	10 - 50 mg/dL
Blood Urea Nitrogen - BUN	: 13.60	mg/dL	4.5 - 19.0 mg/dL
Serum Creatinine	: 0.71	mg/dL	0.6 - 1.4 mg/dL
Serum Uric Acid	: 5.09	mg/dL	3.4 - 7.0 mg/dL
<b><u>SERUM PROTEIN</u></b>			
Serum Protein Total	: 7.50	g/dL	6.6 - 8.3 g/dL
Albumin	: 4.50	g/dL	3.5 - 5.0 g/dL
Globulin	: 3.00	g/dL	2.3 - 3.5 g/dL
A/G Ratio	: 1.5	: 1	1.5 - 2.5 : 1
Bilirubin - Total	: 0.4	mg/dL	0.00 - 1.00 mg/dL
Bilirubin - Direct	: 0.2	mg/dL	Upto 0.30 mg/dL
Bilirubin - Indirect	: 0.2	mg/dL	0.1 - 1.0 mg/dL
SGPT	: 12.0	IU/L	10 - 40 IU/L
SGOT	: 17.0	IU/L	Upto 40 IU/L
Serum Alkaline Phosphatase	: 77.0	U/L	37 - 147 U/L
<b><u>FASTING (FBS)</u></b>			
Blood Glucose	: 95.0	mg/dL	70 - 110 mg/dL
<b><u>POST-PRANDIAL</u></b>			
Blood Glucose	: 126.0	mg/dL	80 - 140 mg/dL
<b><u>SPECIAL TESTS</u></b>			
GGTP	: 20	U/L	05 - 85 U/L
Gamma Glutamyltransferase			

*Done By Fully Auto Analyzer MIURA, A-1004*

END OF REPORT



**301 Trivia complex, near Natubhai circle, Racecourse Road**

**Name** : BHANU PRATAP SINGH  
**Ref By** : ICURE HEART & DIET CLINIC

**Age/Sex** : 43 Yrs./M  
**Date** : 24/02/2024  
**Report ID.** : 9

**LIPID PROFILE**

<u>TEST</u>	<u>RESULT</u>	<u>UNIT</u>	<u>REFERENCE INTERVAL</u>
Total Lipid (Calculated)	: 554	mg/dL	350 - 750 mg/dL
Serum Cholesterol	: 160.0	mg/dL	130 - 200 mg/dL
Serum Triglyceride	: 132.0	mg/dL	60 - 165 mg/dL
HDL Cholesterol	: 44.0	mg/dL	30 - 70 mg/dL
LDL Cholesterol	: 89.6	mg/dL	Upto 150 mg/dL
LDL Cholesterol - Direct	: 115.0	mg/dL	Upto 150 mg/dL
CHOL./HDL Chol. Ratio	: 3.63	: 1	Less than 5
LDL Chol/HDL Chol Ratio	: 2.03	: 1	Less than 3.5
VLDL (Calculated)	: 26.40	mg/dL	Upto 30 mg/dL

**Hb A1C REPORT**

Hb A1C - Glycated Hb Glycated Haemoglobin	: 5.1	%	Non Diabetic : 4.3 - 6.3 % Good Control : 6.4 - 7.5 % Moderate Control : 7.5 - 9.0 % Poor Control : 9.0 % & Above
Avg. Blood Glucose Level	: 104	mg/dL	
Estimated Average Glucose eAG	: 100	mg%	

END OF REPORT



**301 Trivia complex, near Natubhai circle, Racecourse Road**

**Name** : BHANU PRATAP SINGH  
**Ref By** : ICURE HEART & DIET CLINIC

**Age/Sex** : 43 Yrs./M  
**Date** : 24/02/2024  
**Report ID.** : 9

**PROSTATE SPECIFIC ANTIGEN**

<u>TEST</u>	<u>RESULT</u>	<u>UNIT</u>	<u>REFERENCE INTERVAL</u>
P. S. A.	: < 1.90	ng/ml	0.0 - 4.0 ng / ml (I) 04 - 15 ng/ml Possibly Benign Prostate Hyperplasia (II) > 20 ng/ml Suspected Prostate Carcinoma

END OF REPORT

**301 Trivia complex, near Natubhai circle, Racecourse Road**

**Name** : BHANU PRATAP SINGH  
**Ref By** : ICURE HEART & DIET CLINIC

**Age/Sex** : 43 Yrs./M  
**Date** : 24/02/2024  
**Report ID.** : 9

**EXAMINATION OF URINE**

<u>TEST</u>	<u>RESULT</u>	<u>UNIT</u>
Sample	: FASTING	
<b><u>PHYSICAL EXAMINATION</u></b>		
Quantity	: 10	mL
Colour	: YELLOW	
Transperancy	: CLEAR	
Specific Gravity	: 1.030	
Reaction	: ACIDIC	
Deposits	: ABSENT	
<b><u>CHEMICAL EXAMINATION</u></b>		
Albumin	: NIL	
Sugar	: NIL	
Acetone	: ABSENT	
Bile Salts	: ABSENT	
Bile Pigments	: ABSENT	
Urobilinogen	: NORMAL : ~ < 1.0 mg/dL	
Occult Blood	: ABSENT	
Nitrate	: ABSENT	
<b><u>MICROSCOPIC EXAMINATION</u></b>		
Pus Cells	: 0-1 / hpf	
RBC	: NIL	
Epithelial Cells	: NIL	
Crystals	: NIL	
Amorphous Phosphate	: NIL	
Cast	: NIL	

**THYROID FUNCTIONS**

Total Triiodothyronine - T3	: <b>1.98</b>	ng/mL	0.58 - 1.59 ng/mL
Total Thyroxine - T4	: 7.19	ng/mL	4.87 - 11.72 microgram%
Thyroid Sti. Hormone -TSH	: 4.01	ng/mL	0.35 - 4.94 IU/mL

END OF REPORT





# PARAMOUNT DIAGNOSTIC & RESEARCH CENTRE

(A Unit of Paramount Charity Trust)

Radiology ■ Pathology ■ Histopathology ■ Molecular Biology

NAME : BHANUPRATAP SINGH

AGE : 43 Y/M

DATE : 24/02/2024

## ULTRASOUND WHOLE ABDOMEN

Liver is normal in size and shows normal parenchymal reflectivity. No focal lesion is seen. Hepatic veins appear normal. There is no evidence of any dilated intra hepatic biliary radicals.

Portal Vein appears normal in diameter. Common Bile Duct is of normal diameter.

Gallbladder is distended with normal wall thickness. There is no evidence of gallstones. No evidence of peri-cholecystic fluid or probe tenderness.

Pancreas is normal in size and shows homogenous reflectivity. There is no evidence of any calcification or ductal dilatation.

Spleen is normal size and shows a homogenous echotexture. There is no evidence of any focal lesion.

Both Kidneys are normal in position and size. They show normal cortical reflectivity and cortico-medullary distinction. Right kidney measures 103 x 36 mm. Left kidney measures 105 x 51 mm. There is 5.5 mm size calculus noted in mid pole of left kidney

Bladder is distended and shows normal wall thickness. No evidence of intra-luminal mass or calculi.

Prostate gland is normal in size. It has smooth outlines and normal reflectivity. Estimated volume is around 22.2 cc.

There is no evidence of ascites.

No evidence of any gross bowel dilatation seen.

No evidence of any aorto-caval or mesenteric root lymphadenopathy.

No mass or collection in right iliac fossa.

### CONCLUSION:

- Left renal calculus.

DR. HENY GANDHI  
CONSULTANT RADIOLOGIST



24 hours Emergency Service Available for CT Scan / MRI / Pathology **AMBULANCE SERVICE AVAILABLE**

Main Branch: Paramount Complex, Gotri Road, Race Course, Vadodara, Ph. : 0265-2395772, 2397438, 6647222, +91 - 6352731483,  
Path. Lab : 0265 - 6603900/901/902/903, +91 - 8160225911, +91 - 9099086029

City Branch: Opp. Brahman Sabha Hall, Pratap Road, Dandlabazar, Vadodara. Ph.: 0265 - 2423233, +91 - 6352734810



# PARAMOUNT DIAGNOSTIC & RESEARCH CENTRE

(A Unit of Paramount Charity Trust)

**Radiology ■ Pathology ■ Histopathology ■ Molecular Biology**

NAME : BHANUPRATAP SINGH	AGE : 43 Y/M	DATE : 24/02/2024
--------------------------	--------------	-------------------

## X RAY CHEST (PA)

### OBSERVATIONS:

Both the lung fields and apices appear clear.

Both the hilar shadow appears normal.

Cardiac silhouette appears normal.

Both the costophrenic sinuses are clear.

Mediastinal and tracheal shadows are normal.

Both the domes of diaphragm are normal.

Visualized rib cage and clavicle are normal.

### COMMENTS:

No significant abnormality is seen.



DR. HENY GANDHI  
CONSULTANT RADIOLOGIST



**24 hours Emergency Service Available for CT Scan / MRI / Pathology AMBULANCE SERVICE AVAILABLE**

**Main Branch:** Paramount Complex, Gotri Road, Race Course, Vadodra, Ph. : 0265-2395772, 2397438, 6647222, +91 - 6352731483,  
Path. Lab : 0265 - 6603900/901/902/903, +91 - 8160225911, +91 - 9099066029

**City Branch:** Opp. Brahman Sabha Hall, Pratap Road, Dandabazar, Vadodra. Ph.: 0265 - 2423233, +91 - 6352734810

