

Hi **Healthcare Medical Centre and Diagnostic**,

The following booking has been confirmed. It is requested to honor the said booking & provide priority services to our client

Hospital Package Name : Pre-employment Health Checkup H

Patient Package Name : Pre-Employment Health Checkup Male

Hospital Address : 76/754 Mahavir Suryadarshan Soc., Satyanagar Road, Mahavir Nagar, Kandivali (W)

Contact Details : 9820797393

Appointment Date : 13-09-2024

Confirmation Status : Booking Confirmed

Preferred Time : 09:00 AM - 09:30 AM

Member Information		
Booked Member Name	Age	Gender
Suvrat Ishwar Dayal	43 year	Male

We request you to facilitate the employee on priority.

Thanks,
Mediwheel Team

Please Download Mediwheel App



You have received this mail because your e-mail ID is registered with **Arcofemi Healthcare Limited** This is a system-generated e-mail please don't reply to this message.

Please visit to our [Terms & Conditions](#) for more informaion. [Click here](#) to unsubscribe.

आयकर विभाग

INCOME TAX DEPARTMENT

SUVRAT DAYAL

ISHWAR JAGDISH DAYAL

01/04/1981

Permanent Account Number

AJXPD3198A

Signature



भारत सरकार

GOVT. OF INDIA



29082006

DR. YOGESH J. MEHTA M.D
Physician & Cardiologist
Reg. No. - 71131

HEALTHCARE
Medical Centre And Diagnostics
Yogesh Mehta, Yashwantrao
Borivli (West), Mumbai - 400 092
Tel - 28996535 / 28996533

13/09/24
[Handwritten signature]

- COMPU. PATHOLOGY • ALLERGY TESTING
- DIGITAL WHOLE BODY X-RAYS
- DIGITAL 3D SONOGRAPHY
- DIGITAL WHOLE BODY COLOUR DOPPLER
- DIGITAL 2-D ECHO WITH COLOUR DOPPLER
- E.C.G. • LUNG FUNCTION TEST
- MAMMOGRAPHY & BONE MINERAL DENSITOMETRY

- COMPUTERISED STRESS TEST
- DENTAL
- ADVANCED DENTISTRY
- PHYSIOTHERAPY
- AUDIOMETRY & SPEECH THERAPY
- FULL BODY HEALTH CHECK-UPS
- CORPORATE HEALTH CHECKUPS



HEALTHCARE

MEDICAL CENTRE & DIAGNOSTICS

NAME:	MR SUVRAT DAYAL	DATE	13/09/2024
HEIGHT: 176 CMS	WEIGHT: 80.3 KG	AGE:	43 YRS
REFERRED BY:	MEDIWHEEL	SEX:	MALE
PRESENT COMPLAINT: K/C/O HTN SINCE 3 YRS			
CURRENT MEDICATION: T TELMA 40 1 OD			
PAST HISTORY: H/O JAUNDICE AT THE AGE OF 3 & 14 YRS & MALARIA IN 14 YRS OF AGE			
FAMILY HISTORY: MOTHER & FATHER BOTH HAVE HTN SINCE 10 YRS & 20 YRS RESPECTIVELY			
ALLERGY: NONE			
HABITS: WHISKEY 90 ML ONCE IN 3 MONTHS SINCE 15 YRS			
APPETITE: NORMAL			
SLEEP: NORMAL		BLADDER: NAD BOWEL: NAD	
GENERAL EXAMINATION:		ADVICE	
P: 66/min BP: 130/70 mm of Hg			
ICTERUS: NIL OEDEMA: NIL			
OTHERS: NAD			
RS: NAD			
CVS: NAD			
PA: NAD			
CNS: NAD			
INVESTIGATION:			

At la employment

DR. YOGESH MEHTA M.D.
Physician
Reg. No. - 71131

HEALTHCARE
Medical centre And Diagnostics
Yogi Avenue, Yogi Nagar,
Borivali (West), Mumbai - 400 092
Tel: 28996535 / 28996535

- COMPU. PATHOLOGY • ALLERGY TESTING
- DIGITAL WHOLE BODY X-RAYS
- DIGITAL 3D SONOGRAPHY
- DIGITAL WHOLE BODY COLOUR DOPPLER
- DIGITAL 2-D ECHO WITH COLOUR DOPPLER
- E.C.G. • LUNG FUNCTION TEST
- MAMMOGRAPHY & BONE MINERAL DENSITOMETRY

- COMPUTERISED STRESS TEST
- DENTAL
- ADVANCED DENTISTRY
- PHYSIOTHERAPY
- AUDIOMETRY & SPEECH THERAPY
- FULL BODY HEALTH CHECK-UPS
- CORPORATE HEALTH CHECKUPS



EYE CHECK UP & COLOUR VISION

NAME: MR SUVRAT DAYAL		DATE-13/09/2024	
REF. BY- MEDIWHEEL		AGE -43YRS	SEX: MALE

	RIGHT EYE	LEFT EYE
CORNEA	NORMAL	NORMAL
PUPIL	NORMAL	NORMAL
SCLERA	NORMAL	NORMAL
EYE MOVEMENTS	NORMAL	NORMAL
REFRACTIVE ERROR	CORR BY FAR LENS	CORR BY FAR LENS
COLOUR VISION	NORMAL	NORMAL

NO H/O GLAUCOMA, INFECTION, REDNESS, STYE, CHALAZION, CATARACT,
CONJUNCTIVITIS.
H/O RT EYE SQUINT IN 2015.

HEALTHCARE
Medical centre And Diagnostics
Yogi Avenue, Yogi Nagar,
Borivili (West), Mumbai - 400 092
Tel :- 28996535 / 28996535

- COMPU. PATHOLOGY • ALLERGY TESTING
- DIGITAL WHOLE BODY X-RAYS
- DIGITAL 3D SONOGRAPHY
- DIGITAL WHOLE BODY COLOUR DOPPLER
- DIGITAL 2-D ECHO WITH COLOUR DOPPLER
- E.C.G. • LUNG FUNCTION TEST
- MAMMOGRAPHY & BONE MINERAL DENSITOMETRY

- COMPUTERISED STRESS TEST
- DENTAL
- ADVANCED DENTISTRY
- PHYSIOTHERAPY
- AUDIOMETRY & SPEECH THERAPY
- FULL BODY HEALTH CHECK-UPS
- CORPORATE HEALTH CHECKUPS



HEALTHCARE

MEDICAL CENTRE & DIAGNOSTICS

NAME	MR SUVRAT DAYAL	DATE	13.09.2024
		AGE	43 YRS
REF. BY DR	MEDIWHEEL	SEX	MALE

X-RAY CHEST (PAVIEW).

The lungs on the either side show equal translucency.

The pleural spaces are normal.

The cardiac size is normal.

The domes of the diaphragms are normal in position, and show smooth outline.

Ribs appear normal.

IMPRESSION :

NO EVIDENCE OF PLEURAL OR PARENCHYMAL PATHOLOGY IS NOTED.

Correlate clinically .


DR, SACHIN JADKAR
 Consultant Radiologist

Note : Investigations have their limitations. Solitary radiological investigations never confirm the final diagnosis. They only help in diagnosing the disease in correlation to clinical symptoms and other related tests. Please interpret accordingly

- COMPU. PATHOLOGY
- DIGITAL X-RAY
- DIGITAL SONOGRAPHY
- DIGITAL COLOR DOPPLER
- 2D ECHO CARDIOGRAPHY
- MAMMOGRAPHY & BONE MINERAL DENSITOMETRY (BMD)
- ECG ■ PFT
- COMPU. TREADMILL TEST
- PHYSIOTHERAPY
- DENTAL
- HEALTH CHECK-UP



ELECTROCARDIOGRAM (ECG)

MR SUVRAT DAYAL
ELIC8168 13-Sep-2024



ECG

PATIENT MR. SUVRAT DAYAL AGE 43 SEX M
 REF. BY DR. MEDICHEER DATE 13.09.2024

INTERPRETATION : WM

Dr. Yogesh J. Mehta
DR. YOGESH J. MEHTA M.D
 Physician & Cardiologist
 Reg. No. 71131

HEALTHCARE
 Medical Centre And Diagnostics
 Yogi Narayan Yogi Nagar
 Shivajinagar, Pune - 411 004
 Tel : 28996535 / 28996535

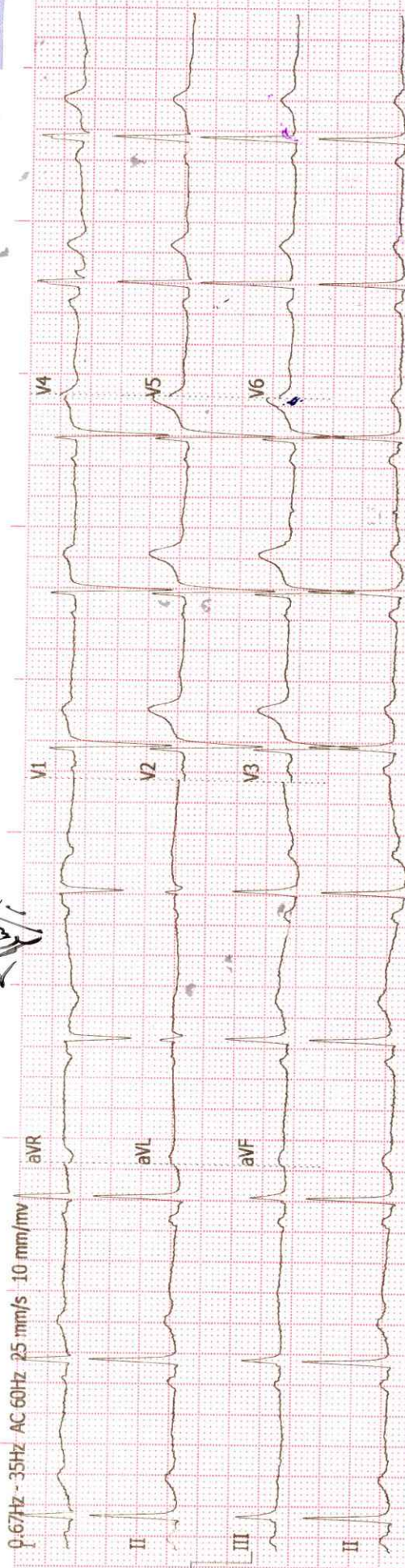

UNI-EM V03.3.08(20171117)

HEALTHCARE MN

History :
Axis :
B.P. :
P. Waves :
Drugs :
PR Interval :
Standard :
Q. Waves :
Auricular Rate : 60
QRS Interval : *normal*
Ventricular Rate : 60
ST Segment :
Rhythm : *Reg*
T. Waves :
Mechanism : *func*
QT Interval :
Voltage :
Extra Systoles :

REMARKS & CONCLUSIONS :
nmr
.....
.....