

28.09.2014 14:10:21

Female

QT / QTcBaz : 348 / 393 ms
PR : 136 ms
P : 98 ms
RR / PP : 782 / 779 ms
P / QRS / T : 65 / 65 / 55 degrees

Normal sinus rhythm
Normal ECG

Location:
Order N
Indication:
Medication 1:
Medication 2:
Medication 3:

Technician:
Ordering Ph:
Referring Ph:
Attending Ph:

77 bpm
-- / -- mmHg



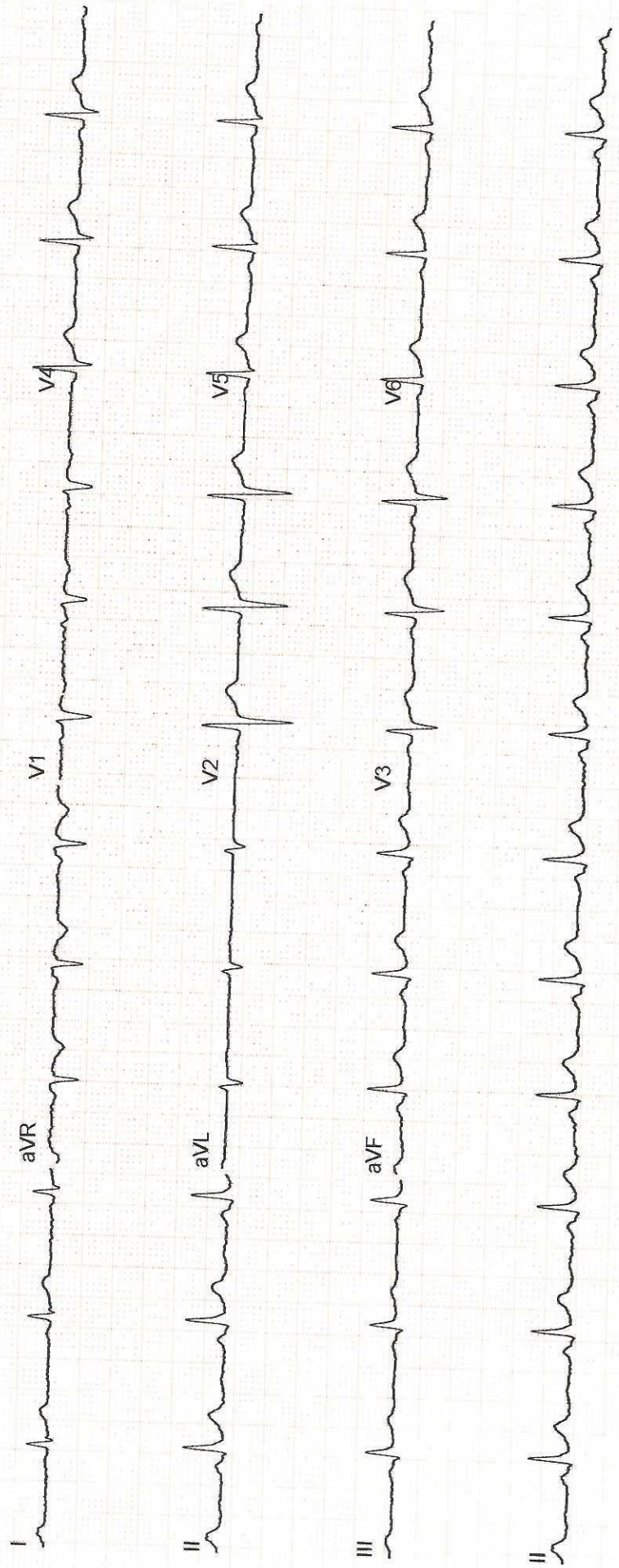

Patient's Name	Anshu Devi	Date	28/09/2024
Age/Sex	36Y/F	UHID	HC-50224
Referred By	Health Check Up	Done By	Dr.Gaurav Khandelwal

-Left Ventricle : Normal Left Ventricular Size, Wall Thickness & Function.

-Left Ventricular Ejection Fraction is within Normal Limits (LVEF : 60%)

-Left Atrium : Normal Left Atrial Size & Functions.

-Right Ventricle : Normal Right Ventricular Size & Functions.

-Right Atrium : Normal Right Atrial Size & Function.

-Valvular Structures : Normal Mitral, Tricuspid, Pulmonic & Aortic Valve Structures.

-Trivial TR

-Aortic Root is Normal.

-No Evidence of Pericardial Effusion.

-No LA / LV Clot

DR. GAURAV KHANDELWAL

**DM (Cardiology), FACC, FESC, FSCAI, FIC
INTERVENTIONAL CARDIOLOGIST**

Patient Name:	ANSHU DEVI	Patient ID:	ASHB.0000050224
Age:	36 Years	Sex:	F
Accession Number:	17101.124016396	Modality:	DX
Referring Physician:	Akhil Kumar Tiwari	Study:	CHEST
Study Date:	28-Sep-2024		

X-RAY CHEST (PA VIEW)

Both lung fields are clear. No active pleural or parenchymal lesion is seen.

The hila, mediastinum, bony thoracic cage and the diaphragmatic domes are normal.

The costophrenic and cardiophrenic angles are clear.

The cardiac silhouette is unremarkable.

IMP:- RADIOGRAPHIC IMAGE REVEALS:-

No significant abnormality detected.

Thanks for Ref



DR. HARI SANTOSH
CONSULTANT RADIOLOGIST

Date: 28-Sep-2024 12:22:35



--

Name : Mrs. ANSHU DEVI Age : 36Yr 11Mth 27Days Gender : Female
UHID : ASHB.0000050224 /BPLAH10218 W/BNo/RefNo: AHC
SIN \ LRN : 176095 \ 176092 \ 176093 \ 176096 \ 69531
Specimen : Blood
Ref Doctor : Dr. Akhil Kumar Tiwari



ASHB.0000050224

Collected on : 28-SEP-2024 02:42:14 PM Received on : 28-SEP-2024 03:13:18 PM Reported on : 28-SEP-2024 04:47:19 PM

MEDIWHEEL FULL BODY HEALTH ANNUAL PLUS CHECK FEMALE

TEST NAME	RESULT	BIOLOGICAL REFERENCE INTERVALS	UNITS
GLUCOSE - SERUM / PLASMA (FASTING)			
GLUCOSE - PLASMA (FASTING)	85	70-100	mg/dL
GLUCOSE - SERUM / PLASMA (POST PRANDIAL)			
GLUCOSE - PLASMA - (POST PRANDIAL)	88	70-140	mg/dL
GLYCOSYLATED HEMOGLOBIN (HBA1C) - WHOLE BLOOD	4.6	4.0-5.6	%
CHOLESTEROL - SERUM / PLASMA	191	Desirable: <200 Borderline High: 200-239 High >240	mg/dL
HDL CHOLESTEROL - SERUM / PLASMA	57	>40	mg/dL
LDL CHOLESTEROL - SERUM / PLASMA	132 *	Optimal: <100 Above optimal: 100-129 Borderline high: 130-159 High: 160-189 Very high: >190	mg/dL
TRIGLYCERIDES - SERUM / PLASMA	124	Normal<150 Borderline high 150-199 High 200-499 Very high: ≥ 500	mg/dL
VLDL CHOLESTEROL - SERUM	25	15-30	