



(Handwritten signature)

Dr. Jai B. Raisinghani
M.D. Card
Clinical Pathologist
Reg. No. 25381 (MC)



Patient Name : Sandip Karle	Patient ID : AHCN-34007112401002
Age/Sex : 36 Years /Male	Register Date : 09 Nov, 2024
Ref. By : Apollo Health - Arcofemi - Mediwheel	Reported Date : 09 Nov, 2024

Investigation	Observed Value	Biological Reference Interval	Unit
CBC with ESR			
Hemoglobin (Hb)	15.7	13 - 17	g/dL
Hemoglobin %	92.35	0 - 100	
Total RBC Count	6.37	4.5 - 5.5	mill/cumm
Packed Cell Volume (PCV)	41.1	40.7 - 50.3	%
Mean Corpuscular Volume (MCV)	76.54	78.2 - 97.90	fL
Mean Corpuscular Hemoglobin (MCH)	29.24	27 - 33	pg/cell
Mean Corpuscular Hemoglobin Concentration (MCHC)	38.20	33 - 36	g/dL
Hematocrit Value (Hct)	41.1	40 - 50	%
Red cell Distribution Width (RDW)	14.8	11.5 - 14	%
Total WBC Count	7082	4000 - 11000	cumm
Neutrophils	54	40 - 70	%
Lymphocytes	40	20 - 40	%
Eosinophils	02	1 - 4	%
Monocytes	04	1 - 6	%
Basophils	00	0 - 1	%
Platelet Count	169000	150000 - 450000	/cumm
Erythrocyte Sedimentation Rate (ESR)	13	0 - 22	mm/hr

Serum Creatinine

Serum Creatinine	0.84	0.80 - 1.40	mg/dL
------------------	------	-------------	-------

BUN / Creatinine Ratio

BUN / Creatinine Ratio	6.89		
------------------------	------	--	--



Dr. S N Tripathi
 M.D. (Path)
 Reg No. 2000/04/1994

The above result relate only to the specimens received and tested in laboratory and should be always correlate with clinical findings and other laboratory markers.

Patient Name : Sandip Karle	Patient ID : AHCN-34007112401002
Age/Sex : 36 Years /Male	Register Date : 09 Nov, 2024
Ref. By : Apollo Health - Arcofemi - Mediwheel	Reported Date : 09 Nov, 2024

Investigation	Observed Value	Biological Reference Interval	Unit
---------------	----------------	-------------------------------	------

BLOOD GROUP, ABO & RH TYPING

Blood Group, ABO & RH Typing

ABO Group

RH Factor

Positive

The test to determine your blood group is called ABO typing. Your blood sample is mixed with antibodies against type A and B blood. Then, the sample is checked to see whether or not the blood cells stick together. If blood cells stick together, it means the blood reacted with one of the antibodies.

Rhesus (Rh) factor is an inherited protein found on the surface of red blood cells. If your blood has the protein, you're Rh positive. If your blood lacks the protein, you're Rh negative.

Indirect, Direct & Total Bilirubin

Indirect, Direct & Total Bilirubin

Indirect Bilirubin	0.64	0.2 - 0.8	mg/dL
Direct Bilirubin	0.20	0 - 0.3	mg/dL
Total Bilirubin	0.84	0 - 2.0	mg/dL

Fasting Glucose And Post Prandial Glucose

Fasting Blood Glucose	148.4	High	70 - 110	mg/dL
Fasting Urine Glucose	Trace			
Fasting Urine ketone	Absent			
Post Prandial Blood Glucose	288.7	High	70 - 140	mg/dL
Post Prandial Urine Glucose	SNR			
Post Prandial Urine ketone	SNR			

SGPT (ALT)

SGPT (ALT)	49.4	High	00 - 40	U/L
Interpretation				



Dr. S N Tripathi
 M.D. (Path)
 Reg No. 2000/04/1994

The above result relate only to the specimens received and tested in laboratory and should be always correlate with clinical findings and other laboratory markers.

Patient Name : Sandip Karle	Patient ID : AHCN-34007112401002
Age/Sex : 38 Years /Male	Register Date : 09 Nov, 2024
Ref. By : Apollo Health - Arcotemi - Mediwheel	Reported Date : 09 Nov, 2024

Urine Examination Routine

Urine Examination Routine

Investigation	Observed Value	Biological Reference Interval	Unit
Quantity	30ml		ml
Appearance <small>clear</small>	Clear		
Colour	Pale yellow		
PH	8.0	5.0 - 8.0	
Specific Gravity	1.015	1.005 - 1.030	
Proteins	Absent		
Glucose	Trace		
Ketones	Absent		
Bilirubin	Absent		
Urobilinogen	Absent		
Leucocyte Esterase	Absent		
Nitrite	Absent		
Occult Blood	Absent		
R.B.C.	Absent		
Pus Cells	2-4	0 - 5	WBC / hpf
Epithelial Cells	2-2	0 - 2	/hpf
Casts	Absent	0 - 0	/hpf
Crystals	Absent		
Amorphous Material	Absent		
Bacteria	Absent		

*****END OF REPORT*****



Dr. S N Tripathi
 M.D. (Path)
 Reg No. 2000/04/1994

The above result relate only to the specimens received and tested in laboratory and should be always correlate with clinical findings and other laboratory markers.

Sandip ECG

Clarity

14-Sandip Karik
56 Yrs / M / Non-Smoker
H/Wt : 167 Cms / 66 Kgs

Date-Time : 08-11-24 : 17:55
Ref. By :
Referring(Hq) : /

Speed : 25 mm/Sec
Gain : 10 mm/mV
Filter/Notch : 0.1-30Hz / 50

HeartRate : 75
P Interval : 97 msec
PR Interval : 132 msec

QRS Interval : 80msec P axis : -18°
QT Interval : 347 msec QRS Axis : -110°
QTc Interval : 388 msec T axis : -110°

Chestnut School Ground Floor, Malang Road, Katyan (E)

KNA HEALTH CARE

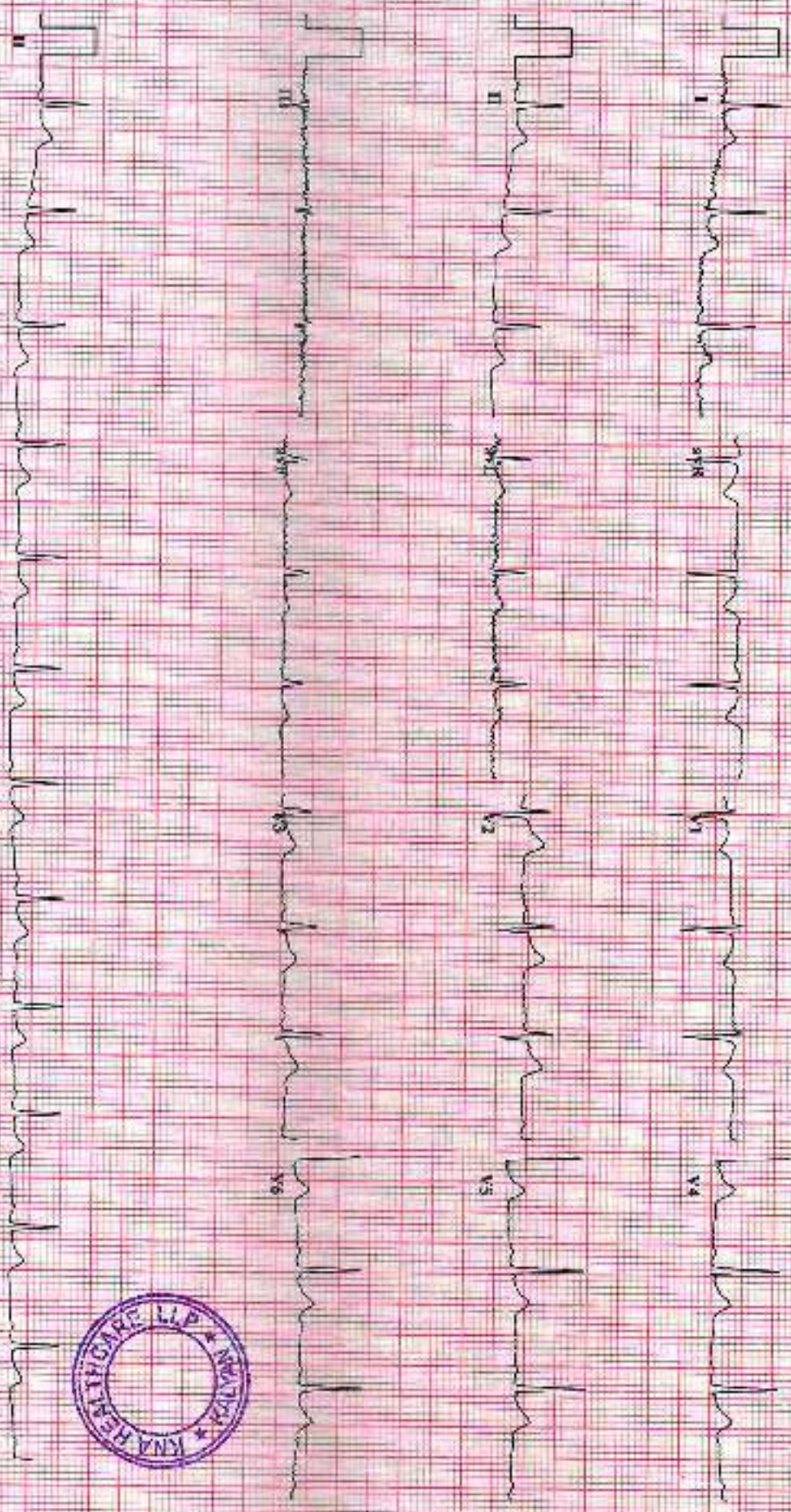

Normal ECG

Dr. Jai B. Raishigam

MBBS, D. Card
Clinical Cardiologist
Rm. 301, 595/1 (WCD)

DR. Jai Raishigam
MD, Cardiologist



BPL-DYNATRAC

Sandip Karik

Residing in Malang Road, Katyan (E)



SHREE GANESH DIAGNOSTIC CENTER

Let's do good...

SONOGRAPHY | COLOR DOPPLER | DIGITAL X-RAY | PATHOLOGY

Dr. Abhishek Singh

MBBS, DMRE, FMF (Mumbai)

Consultant Radiologist & Sonologist

Previous post in

- 1) Krishna Scan (Chennai)
- 2) Premier Scan (Kerala)
- 3) Bhabha Atomic Research Centre (Chennai, Mumbai)
- 4) Lokmanya Tilak Hospital (Sion, Mumbai)
- 5) Maharshi Vaidik Hospital (Delhi)

Name of Patient : SANDIP KARLE	Age/Sex: 36 Years/MALE
	Date: 09/11/2024

RADIOGRAPH OF CHEST PA VIEW

Both the lung fields are clear.

The Broncho vascular markings are appears normal.

The hilar shadows are appears normal.

Both Cardio phrenic and Costophrenic angles are clear.

The Cardiac silhouette is within normal limits.

Aortic shadow is normal.

Both domes of diaphragms are normal.

The visualized bony thorax is normal.

CONCLUSION : No Active Pulmonary Parenchymal Lesion is seen.

**DR ABHISHEK SINGH,
MBBS DMRE FMF
CONSULTANT RADIOLOGIST**

R

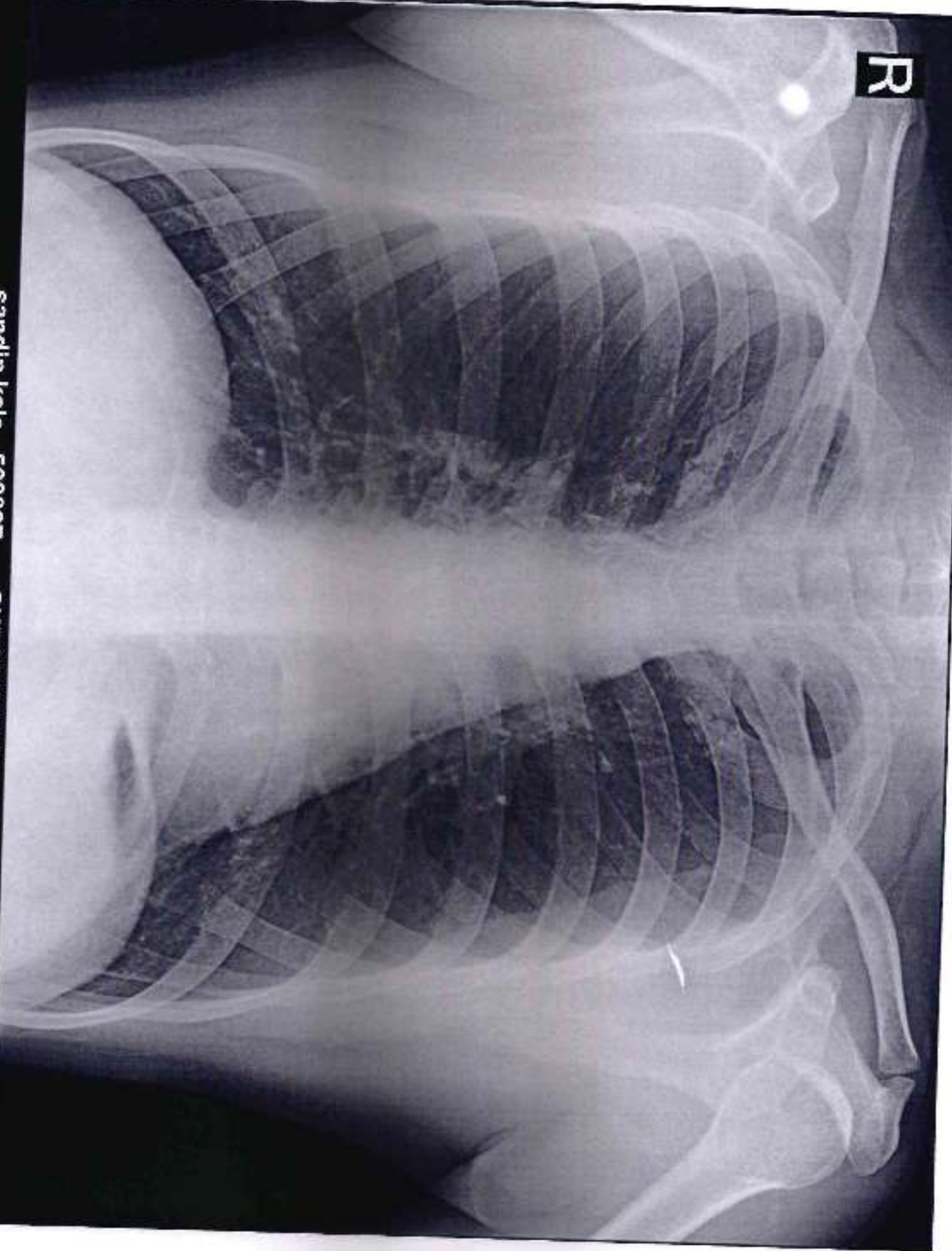

sandip kale 568897

CHEST.FRN.P>A 94424



Mediwheel
...Your wellness partner

Arcofemi Healthcare Pvt Ltd

(Formerly known as Arcofemi Healthcare Ltd)

F-701A, Lado Sarai, Mehrauli, New Delhi - 110030

Email: wellness@mediwheel.in, Website: www.mediwheel.in

Tel: +91-11-41195959, Fax: +91-11-29523020

CIN: U24240DL2011PTC216307

MEDICAL FITNESS CERTIFICATE

(To be signed by a registered medical practitioner holding a Medical degree)

This is to certify that **Mr. Sandip Karle** aged, **36yr.** Based on the examination, I certify that he is in good dental and physical health and it is free from any physical defects such as deafness, color blindness, and any chronic or contagious diseases.

Place: **Mumbai**

Date: **09/11/2024**

Dr. Nitesh Kumar
Nitesh Kumar
BCMR 47093

Name & Signature of

Medical officer