

102
 HR : 102
 R-R : 583
 P-R : 119
 QRS : 87
 QT/QTc : 334/437
 P/QRST-T : 76/21/25
 HV/ST-T : 0.83/0.41/0
 HV/ST-T : 1.23/0

Sinus Tachycardia
 Short P-R Interval
 MIK
 MB
 PCC
 Associate Consultant-Cardiology
 Rqj.No-G-50510
 Incontinent report Verified by:



Heart & General Clinic

Icure Heart & Diet Clinic, 402, Epsilon tower, opp Pasha bhai park, Race course, Vadodar

:: PERSONAL HEALTH REPORT ::

Roshmi Lodwar

11/26/2024

SR. NO.
SEX. Female
AGE 39 years
HEIGHT 142cm
WEIGHT 53 K.G.

HISTORY

Present History : No
Past Illness History : No Diabetes/Hypertension/Tuberculosis/Asthma/Epilepsy
Past Occupational History : No
Family History : Father - Diabetes
Personal History : she had c-section 2020
Addiction : No Tobacco/Gutkha/Smoking/Alcohol

GENERAL EXAMINATION

T.P.R. : 76/min B.P. : 120/80 mm Hg

Pallor/Icterus/Cyanosis/Varicosity/Lymph Nodes/Thyroid/Oedema/NVE/Other :

SYSTEMIC EXAMINATION

R.S. : NAD
C.V.S : NAD
C.N.S : NAD
A.S. : NAD
Musculo-skelet System : NAD

		ACUITY OF VISION		
		Without Glass	RT EYE	LT EYE
E.N.T. Ex.	NAD	DISTANT	6/6	6/6
Dental Ex.	NAD	Near	6/6	6/6
Skin Ex.	NAD	DISTANT	6/	6/
Psychic Ex.	NAD	Near	6/	6/
		COLOUR BLINDNESS NAD		

REMARK

ADVICE

The Worker is FIT/UNFIT for the assigned job.



Dr. Krish P. Vaidya
MD, PhD
Associate Consultant-Cardiology
Reg. No. G-50510

DR. KRISH VAIDYA

MD G-50510, CIH

भारत सरकार
Government of India

विशेष अधिकारी
Special Officer
आधार कार्ड - 2010/2011/2012
अधीन - भारत



4978 2916 3032

मेरा आधार, मेरी पहचान

Relaycard




Heart & General Clinic

301 Trivia complex, near Natubhai circle, Racecourse Road

Name : ROSHNI LODWAL
Ref By : ICURE HEART & DIET CLINIC

Age/Sex : 39 Yrs./F
Date : 24/02/2024
Report ID. : 6

HAEMOGRAM PROFILE

<u>TEST</u>	<u>RESULT</u>	<u>UNIT</u>	<u>METHOD</u>	<u>REFERENCE INTERVAL</u>
<u>BLOOD COUNTS & INDICES</u>				
Haemoglobin	: 12.90	gm%		12.0 - 16.0 gm%
Total RBC	: 4.90	mill/cmm		4.2 - 5.4 mill/cmm
PCV	: 43.00	%		37 - 47 %
MCV	: 87.75	fL		80 - 96 fL
MCH	: 26.32	pg		27 - 31 pg
MCHC	: 30.00	%		32 - 36 %
RDW	: 14.00	%		10 - 15 %
Total WBC	: 8,300	/cmm		4,000 - 11,000/cmm
Platelet Count	: 2,81,000	/cmm		1.5 - 4.0 Lac/cmm.
<u>DIFFERENTIAL LEUCOCYTES COUNT</u>				
Band Cells	: 00	%		00 - 06 %
Neutrophils	: 60	%		55 - 70 %
Lymphocytes	: 36	%		20 - 40 %
Eosinophils	: 02	%		01 - 06 %
Monocytes	: 02	%		02 - 08 %
Basophils	: 00	%		00 - 01 %
Platelet In Smear	: ADEQUATE			
<u>ERYTHROCYTES SEDIMENTATION RATE</u>				
ESR After 1st Hour	: 16	mm	Westergren	03 - 12 mm
Blood Group	: ' B '			
Rh Factor (Anti D.)	: ' POSITIVE '			

(By Fully Automated Cell Counter Sysmex KX-21, Japan)

END OF REPORT


Heart & General Clinic

301 Trivia complex, near Natubhai circle, Racecourse Road

Name : ROSHNI LODWAL
Ref By : ICURE HEART & DIET CLINIC

Age/Sex : 39 Yrs./F
Date : 24/02/2024
Report ID. : 6

BIOCHEMISTRY

<u>TEST</u>	<u>RESULT</u>	<u>UNIT</u>	<u>REFERENCE INTERVAL</u>
Blood Urea	: 18.00	mg/dL	10 - 50 mg/dL
Blood Urea Nitrogen - BUN	: 8.40	mg/dL	4.5 - 19.0 mg/dL
Serum Creatinine	: 0.96	mg/dL	0.6 - 1.4 mg/dL
Serum Uric Acid	: 5.01	mg/dL	2.4 - 5.7 mg/dL
<u>SERUM PROTEIN</u>			
Serum Protein Total	: 7.30	g/dL	6.6 - 8.3 g/dL
Albumin	: 4.30	g/dL	3.50 - 5.00 g/dL
Globulin	: 3.00	g/dL	2.3 - 3.5 g/dL
A/G Ratio	: <u>1.4</u>	: 1	1.5 - 2.5 : 1
Bilirubin - Total	: 0.4	mg/dL	0.00 - 1.00 mg/dL
Bilirubin - Direct	: 0.2	mg/dL	Upto 0.30 mg/dL
Bilirubin - Indirect	: 0.2	mg/dL	0.1 - 1.0 mg/dL
SGPT	: 15.0	IU/L	10 - 40 IU/L
SGOT	: 17.0	IU/L	Upto 40 IU/L
Serum Alkaline Phosphatase	: 80.0	U/L	37 - 147 U/L
<u>FASTING (FBS)</u>			
Blood Glucose	: 103.0	mg/dL	70.00 - 110.00 mg/dL
<u>POST-PRANDIAL</u>			
Blood Glucose	: 128.0	mg/dL	80 - 140 mg/dL
<u>SPECIAL TESTS</u>			
GGTP	: 20	U/L	05 - 85 U/L
Gamma Glutamyltransferase			

Done By Fully Auto Analyzer MIURA, A-1004

END OF REPORT

301 Trivia complex, near Natubhai circle, Racecourse Road

Name : ROSHNI LODWAL
Ref By : ICURE HEART & DIET CLINIC

Age/Sex : 39 Yrs./F
Date : 24/02/2024
Report ID. : 6

LIPID PROFILE

<u>TEST</u>	<u>RESULT</u>	<u>UNIT</u>	<u>REFERENCE INTERVAL</u>
Total Lipid (Calculated)	: 596	mg/dL	350 - 750 mg/dL
Serum Cholesterol	: 171.0	mg/dL	130 - 200 mg/dL
Serum Triglyceride	: 143.0	mg/dL	60 - 165 mg/dL
HDL Cholesterol	: 47.0	mg/dL	30 - 70 mg/dL
LDL Cholesterol	: 95.4	mg/dL	Upto 150 mg/dL
LDL Cholesterol - Direct	: 118.0	mg/dL	Upto 150 mg/dL
CHOL./HDL Chol. Ratio	: 3.63	: 1	Less than 5
LDL Chol/HDL Chol Ratio	: 2.03	: 1	Less than 3.5
VLDL (Calculated)	: 28.60	mg/dL	Upto 30 mg/dL

Hb A1C REPORT

Hb A1C - Glycated Hb Glycated Haemoglobin	: 5.7	%	Non Diabetic : 4.3 - 6.3 % Good Control : 6.4 - 7.5 % Moderate Control : 7.5 - 9.0 % Poor Control : 9.0 % & Above
Avg. Blood Glucose Level	: 126	mg/dL	
Estimated Average Glucose eAG	: 117	mg%	

END OF REPORT

301 Trivia complex, near Natubhai circle, Racecourse Road

Name : ROSHNI LODWAL
Ref By : ICURE HEART & DIET CLINIC

Age/Sex : 39 Yrs./F
Date : 24/02/2024
Report ID. : 6

EXAMINATION OF URINE

<u>TEST</u>	<u>RESULT</u>	<u>UNIT</u>
Sample	: FASTING	
<u>PHYSICAL EXAMINATION</u>		
Quantity	: 10	mL
Colour	: YELLOW	
Transperancy	: CLEAR	
Specflc Gravity	: 1.003	
Reaction	: ACIDIC	
Deposits	: ABSENT	
<u>CHEMICAL EXAMINATION</u>		
Albumin	: NIL	
Sugar	: NIL	
Acetone	: ABSENT	
Bile Salts	: ABSENT	
Bile Pigments	: ABSENT	
Urobilinogen	: NORMAL : ~ < 1.0 mg/dL	
Occult Blood	: ABSENT	
Nitrate	: ABSENT	
<u>MICROSCOPIC EXAMINATION</u>		
Pus Cells	: 0-1 / hpf	
RBC	: NIL	
Epithelial Cells	: NIL	
Crystals	: NIL	
Amorphous Phosphate	: NIL	
Cast	: NIL	

THYROID FUNCTIONS

Total Triiodothyronine - T3	: 1.70	ng/mL	0.58 -1.59 ng/mL
Total Thyroxine - T4	: 7.95	ng/mL	4.87 - 11.72 microgram%
Thyroid Stl. Hormone -TSH	: 2.90	ng/mL	0.49 to 4.67 IU/mL

END OF REPORT

Echocardiography & Color Doppler Report

Patient Name: Roshni Lodwan

Date: 24/02/2024

Age/ Gender: 39/Female

LA	35	IVS	09	PWD	09
AO	26	LVDs	31	LVDd	44

M.
Mode
Study:

Mitral Valve	E: 0.86 A:0.55
Aortic Valve	Normal
Tricuspid Valve	Normal
Pulmonary Valve	Normal



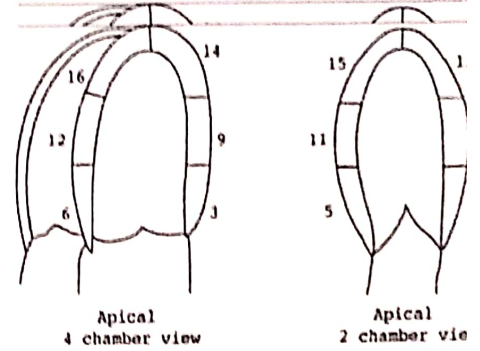

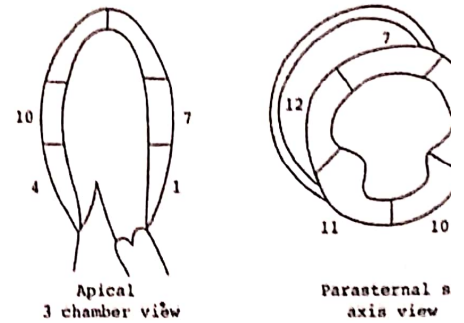

Doppler Study:

Conclusion:

- LV Function: Normal LV Systolic Function
- LVEF: 60%
- RWMA: No RWMA at Rest
- Cardiac Chambers: Normal
- Diastolic function: Normal
- TR: No PAH: No RVSP: 19mmhg
- MR/ MS: No
- AR/ AS: No
- ASD/VSD/PDA/Co-A: No
- No clot or vegetation seen
- IVC: 14mm &>50% collapsing with Respiration



PARAMOUNT DIAGNOSTIC & RESEARCH CENTRE

(A Unit of Paramount Charity Trust)

Radiology ■ Pathology ■ Histopathology ■ Molecular Biology

NAME : ROSHNI LODWAL

AGE : 39 Y/F

DATE : 24/02/2024

ULTRASONOGRAPHY OF WHOLE ABDOMEN

Liver is normal in size and shows normal parenchymal reflectivity. No focal lesion is seen. Hepatic veins appear normal. There is no evidence of any dilated intra hepatic biliary radicals.

Portal Vein appears normal in diameter. Common Bile Duct is of normal diameter .

Gallbladder is physiologically distended with normal wall thickness. There is no evidence of gallstones. No evidence of peri-cholecystic fluid or probe tenderness. 2 mm size echogenic focus seen adherent to posterior wall of GB.

Pancreas is normal in size and shows homogenous reflectivity. There is no evidence of any calcification or ductal dilatation.

Spleen is normal size and shows a homogenous echotexture. There is no evidence of any focal lesion.

Both Kidneys are normal in position and size. They show normal cortical reflectivity and cortico-medullary distinction. Right kidney measures 98 x 27 mm. Left kidney measures 97 x 37 mm. There is no evidence of renal calculi, hydronephrosis or mass seen.

Bladder is partially distended and shows normal wall thickness. No evidence of intra-luminal mass or calculi.

Uterus appears normal in size & measures 76 63 x 60 mm in size. Uterine myometrial echotexture is homogeneous. No focal lesion is seen. CET measures 7.1mm.

Both Ovaries appears normal in size & reflectivity. No evidence of any adnexal mass.

There is no evidence of ascites.

No evidence of any gross bowel dilatation seen.

No evidence of any aorto-caval or mesenteric root lymphadenopathy.

No mass or collection in right iliac fossa.

IMPRESSION:

- Gall bladder polyp.


DR. HENY GANDHI
CONSULTANT RADIOLOGIST



24 hours Emergency Service Available for CT Scan / MRI / Pathology **AMBULANCE SERVICE AVAILABLE**

Main Branch: Paramount Complex, Gotri Road, Race Course, Vadodra, Ph. : 0265-2395772, 2397438, 6647222, +91 - 6352731483,

Path. Lab : 0265 - 6603900/901/902/903, +91 - 8160225911, +91 - 9099066029

City Branch: Opp. Brahman Sabha Hall, Pratap Road, Dandlabazar, Vadodra. Ph.: 0265 - 2423233, +91 - 6352734810



PARAMOUNT DIAGNOSTIC & RESEARCH CENTRE

(A Unit of Paramount Charity Trust)

Radiology ■ Pathology ■ Histopathology ■ Molecular Biology

NAME : ROSHNI LODWAL

AGE : 39 Y/F

DATE : 24/02/2024

X RAY CHEST (PA)

OBSERVATIONS:

Both the lung fields and apices appear clear.

Both the hilar shadow appears normal.

Cardiac silhouette appears normal.

Both the costophrenic sinuses are clear.

Mediastinal and tracheal shadows are normal.

Both the domes of diaphragm are normal.

Visualized rib cage and clavicle are normal.

COMMENTS:

No significant abnormality is seen.



DR. HENY GANDHI
CONSULTANT RADIOLOGIST



24 hours Emergency Service Available for CT Scan / MRI / Pathology AMBULANCE SERVICE AVAILABLE

Main Branch : Paramount Complex, Gotri Road, Race Course, Vadodara, Ph. : 0265-2395772, 2397438, 6647222, +91 - 6352731483,

Path. Lab : 0265 - 6603900/901/902/903, +91 - 8160225911, +91 - 9099068029

City Branch : Opp. Brahman Sabha Hall, Pratap Road, Dandlabazar, Vadodara. Ph.: 0265 - 2423233, +91 - 6352734810




Heart & General Clinic

Icure Heart & Diet Clinic, 402 Epsilon Tower, opp. Pashabhai Park, Nr. Natubhai Circle, Race course, Vadodara, 390007

Name: ROSHNI LODWAL	Date: 24/02/2024
Age / Sex : 39yrs/ Female	

PAP SMEAR CYTOLOGY (CONVENTIONAL)

Specimen

Pap smear for cytology (conventional)

Gross Description

Received one unstained smear.
Smear-1 [PAP]

Microscopic Description

See below in diagnosis.

Diagnosis

Satisfactory for evaluation.
PAP Smears is negative for intra-epithelial lesion or malignancy.
Trichomonas or monilia are not seen.
Endo cervical cells are not seen.

PAP test is a screening test for cervical cancer with inherent false negative results.

----- End Of Report -----

All cytology tests reveal only cytological characteristics of individual cells and not architectural details which are very important in morphological diagnosis. All cytology methods have their own inherent limitations of false positive and false negative results due to variabilities related to sample collection methods, smear preparation, fixation and staining along with microscopic interpretation, hence whenever required tissue diagnosis and/or immunohistochemistry study after correlation with clinical and radiological findings should be done for further confirmation before any definitive medical or surgical treatment.



Dr. Krish P Vaidya
MD G-50510

