

AMRITA DIGITAL X-RAY

Infront of Parijat Nursing Home, Juran Chapra, Main Road, Muzaffarpur

Thanks for Referral

X-Ray Report

NAME :- Mr. Piyush Chandra
REFD.BY:- Dr. Self.

DATE :- 13/01/2024
SEX:-M

Report of X-Ray-Chest

Chest PA :- Right hillier shadow heavy.
Increased broncho vascular masking both side. Cardiac shadow is normal.

Amit Ranjan Sinha
Dr. Amit Ranjan Sinha
M.D.(Medical), Ph.D.(Pharma)(PU)
Member of A.I.M.A.
Sonologist

NOT VALID FOR MEDICO LEGAL PURPOSES

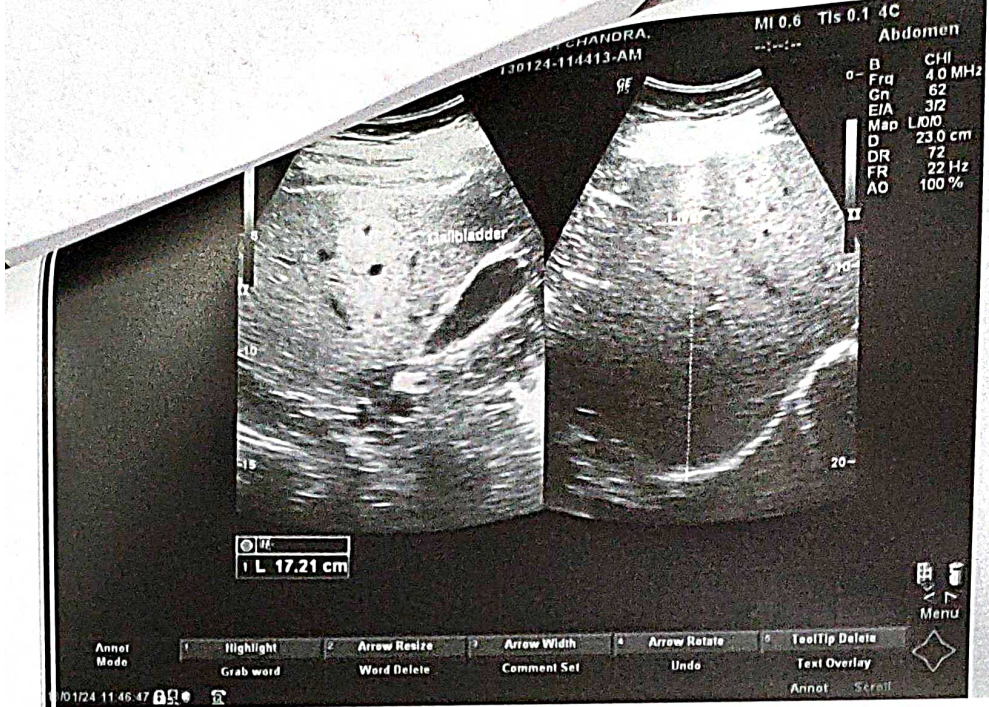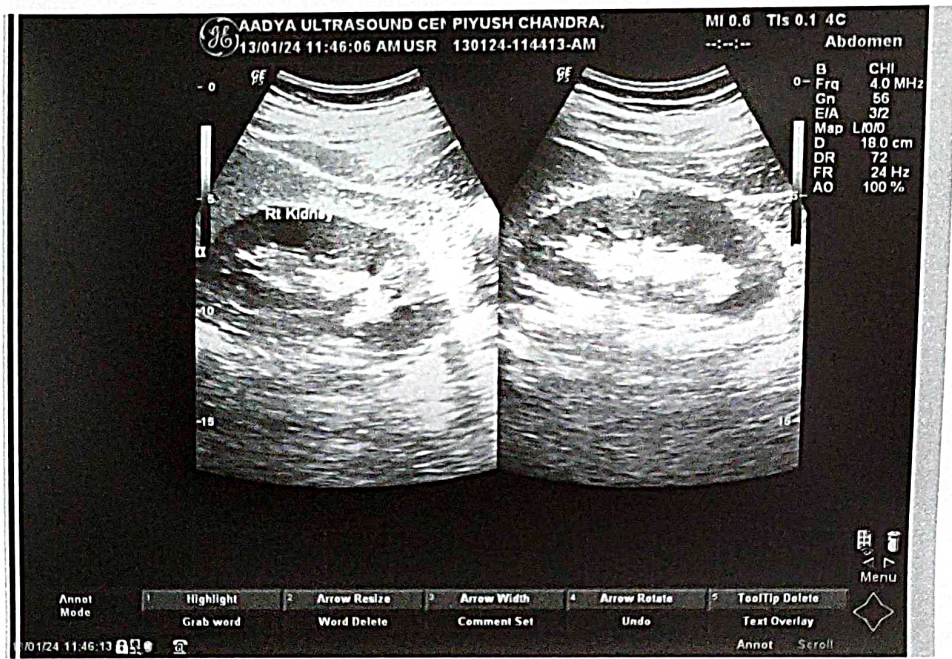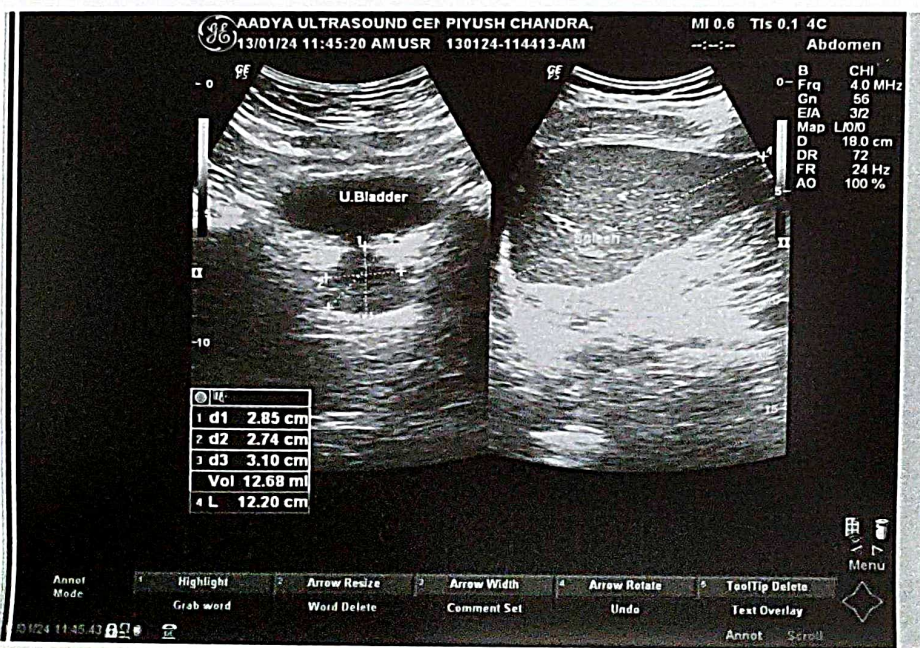



AADYA



Mob.: 8340220140, 8252300436

ULTRASOUND CENTRE

DR. (Mrs.) S. SHABNAM
MBBS, DGO
(Sonologist)

DR. A. KUMAR
MBBS
(Sonologist)

JURAN CHAPRA, INFRONT OF PARIJAT NURSING HOME, MAIN ROAD, MUZAFFARPUR

Name :- Mr. Piyush Chandra
Refd.By:- Dr. Self

Date :- 13/01/2024
Sex:- M

Thanks for the kind referral.
USG of Whole Abdomen

- Liver: -** Liver is enlarged in size [17.21cm] with fatty infiltration .
Movements of both domes of diaphragm appears normal
- GB:-** Normal distended wall not thickened No evidence of
calculus, sludge, or mass lesion seen.
- C.B.D:-** C.B.D. is normal in caliber.
- Pancreas:-** Pancreas normal in size shape and echotexture.
- Spleen:-** Mildly enlarged in size & contour . (bipolar length is 12.20 cm).
- Kidneys:-** Both kidneys are normal in shape, size, contour, cortical echo texture, and
sinus echoes. No evidence of calculus, calcification, hydronephrotic
changes or mass lesion seen.
- UB:-** Urinary bladder is smoothly outlined. There is no calculus within.
- Prostate :-** The prostate is normal in shape and size .
- Free fluid:-** No free fluid is noted in the peritoneal cavity.
- Impression :-** *Hepatomegaly with fatty liver grade- I.
Mild splenomegaly.*

S. Shabnam
Sonologist

ALL THE FINDING ARE VALID FOR THE DAY OF SCANNING RADIOLOGICAL AND IMAGING DIAGNOSIS ALONE ARE NOT ALWAYS CONFIRMATORY AND SHOULD BE CORRELATED WITH CLINICAL FINDING. INCASE OF ANY DOUBT, PLEASE GET STUDY REPEATED(FOC)
NOT VALID FOR MEDICOLEGAL PURPOSES. SEX DETERMINATION IS NOT DONE HERE.

MEDICAL FITNESS CERTIFICATE

(To be signed by a registered medical practitioner holding a Medical degree)

This is to certify that Mr./Ms*.PIYUSH CHANDRA . son/daughter of
Shri C B GUPTA of aged 34 YEARS. Based on the examination, I certify that he/she
is in good mental and physical health and is free from any physical defects such a
deafness, colour blindness, and any chronic or contagious diseases.

Signature of the Candidate: _____ .

Place:

Date:

~~Dr. MD. Ali Muzaffar~~
~~M.D. Path.~~
~~Reg. No.-34765~~
Dr.MD.Ali.Muzaffar

Name & Signature of the Medical Officer
MD.Path.

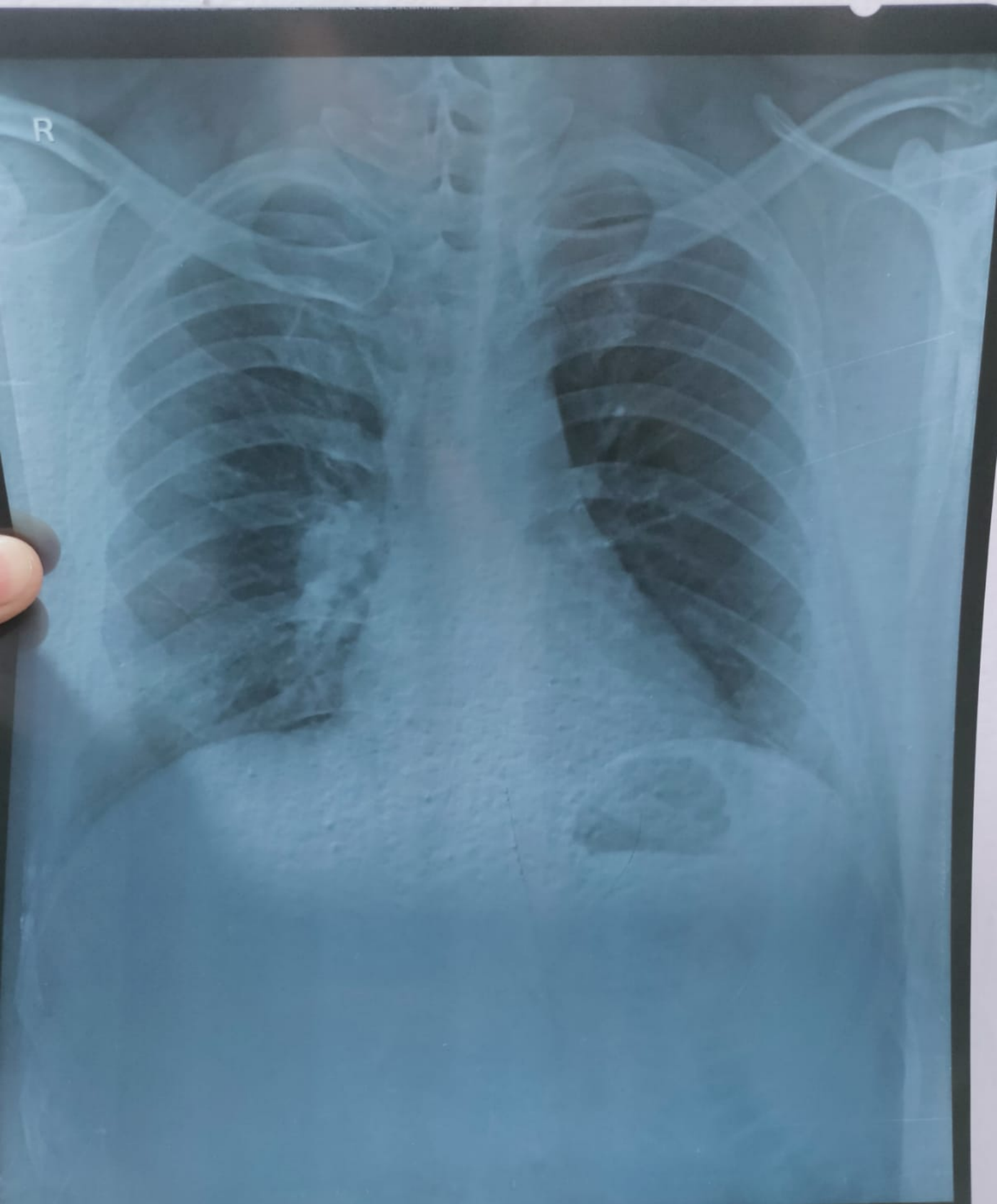

PIYUSH CHANDRA 34Y DR. SELF 13.01.2024 CHEST,FRN P->A
AMRITA DIGITAL X-RAY & OPG, JURAN CHAPRA, MAIN ROAD, MUZ