

Hi **Healthcare Medical Centre and Diagnostic**,

The following booking has been confirmed. It is requested to honor the said booking & provide priority services to our client

Hospital Package Name : Pre-employment Health Checkup H

Patient Package Name : Pre-Employment Health Checkup Male

Hospital Address : 76/754 Mahavir Suryadarshan Soc., Satyanagar Road, Mahavir Nagar, Kandivali (W)

Contact Details : 7302119276

Appointment Date : 14-09-2024

Confirmation Status : Booking Confirmed

Preferred Time : 08:30 AM - 09:00 AM

Member Information		
Booked Member Name	Age	Gender
Niraj Sheshnath Dubey	29 year	Male

We request you to facilitate the employee on priority.

Thanks,
Mediwheel Team

Please Download Mediwheel App



You have received this mail because your e-mail ID is registered with **Arcofemi Healthcare Limited** This is a system-generated e-mail please don't reply to this message.

Please visit to our [Terms & Conditions](#) for more informaion. [Click here](#) to unsubscribe.

भारत सरकार

Unique Identification Authority of India
Government of India

नोंदविण्याचा क्रमांक / Enrollment No 1218/61046/49929

To,
नीरज शेषनाथ दुबे
Niraj Sheshnath Dubey
Maa Gayatri Seva Samitee
Laljipada Indira Nagar
Mumbai
Kandivali West Mumbai Mumbai
Maharashtra 400067
8286283383

04/04/2013

HEALTHCARE
MEDICAL CENTRE & DIAGNOSTICS
MANAVIHS
SATYANAGAR
KANDIVALI, MUMBAI 400 067
TEL 6522 6565

Ref: 65 / 16G / 128076 / 129675 / P



SH026497242FT

Y. J. Menta
DR. YOGESH J. MENTA M.D
Physician & Cardiologist
Reg. No. - 71131



आपला आधार क्रमांक / Your Aadhaar No. :

5629 5837 4952

आधार - सामान्य माणसाचा अधिकार



भारत सरकार
Government of India



नीरज शेषनाथ दुबे
Niraj Sheshnath Dubey
जन्म वर्ष / Year of Birth : 1995
पुरुष / Male



Ns...

5629 5837 4952

- COMPU. PATHOLOGY • ALLERGY TESTING
- DIGITAL WHOLE BODY X-RAYS
- DIGITAL 3D SONOGRAPHY
- DIGITAL WHOLE BODY COLOUR DOPPLER
- DIGITAL 2-D ECHO WITH COLOUR DOPPLER
- E.C.G. • LUNG FUNCTION TEST
- MAMMOGRAPHY & BONE MINERAL DENSITOMETRY

- COMPUTERISED STRESS TEST
- DENTAL
- ADVANCED DENTISTRY
- PHYSIOTHERAPY
- AUDIOMETRY & SPEECH THERAPY
- FULL BODY HEALTH CHECK-UPS
- CORPORATE HEALTH CHECKUPS



HEALTHCARE

MEDICAL CENTRE & DIAGNOSTICS

NAME:	MR NIRAJ DUBEY	DATE:	14/09/2024
HEIGHT: 177.5CMS	WEIGHT: 89.7 KG	AGE:	28YRS
REFERRED BY:	MEDIWHEEL	SEX:	MALE
PRESENT COMPLAINT: NONE			
CURRENT MEDICATION: NONE			
PAST HISTORY: NONE			
FAMILY HISTORY: MOTHER HAS HTN SINCE 10-12YRS			
ALLERGY: NONE			
HABITS: RUM 90ML TWICE IN A MONTH & V SMOKING 2-3/DAY SINCE 7-8 YRS			
APPETITE: NORMAL			
SLEEP: NORMAL		BLADDER: NAD	BOWEL: NAD
GENERAL EXAMINATION:		ADVICE	
P: 82/min BP: 160/100 mm of Hg		sit for employment.	
ICTERUS: NIL OEDEMA: NIL		T Uditiv 150 ¹ / ₁ month	
OTHERS: NAD		↓ oily fatty food	
RS: NAD		STOP alcohol intake	
CVS: NAD		Exercise daily	
PA: NAD			
CNS: NAD			
INVESTIGATION:			

DR. Y. J. MEHTA

DR. YOGESH J. MEHTA M.D

Physician & Cardiologist
Reg. No. - 71131

HEALTHCARE

MEDICAL CENTRE & DIAGNOSTICS

MUMBAI (SURYA) ROAD, VANDRANA

SATYANAGAR ROAD, KANDIVALI (W)

MUMBAI - 400 064

TEL: 6522 6565

Home Visit Facility Call On 76667 66307"

- COMPU. PATHOLOGY • ALLERGY TESTING
- DIGITAL WHOLE BODY X-RAYS
- DIGITAL 3D SONOGRAPHY
- DIGITAL WHOLE BODY COLOUR DOPPLER
- DIGITAL 2-D ECHO WITH COLOUR DOPPLER
- E.C.G. • LUNG FUNCTION TEST
- MAMMOGRAPHY & BONE MINERAL DENSITOMETRY

- COMPUTERISED STRESS TEST
- DENTAL
- ADVANCED DENTISTRY
- PHYSIOTHERAPY
- AUDIOMETRY & SPEECH THERAPY
- FULL BODY HEALTH CHECK-UPS
- CORPORATE HEALTH CHECKUPS



HEALTHCARE

MEDICAL CENTRE & DIAGNOSTICS

EYE CHECK UP & COLOUR VISION

NAME: MR NIRAJ DUBEY	DATE- 14/09/2024	
REF. BY- MEDIWHEEL	AGE -28 YRS	SEX: MALE

	RIGHT EYE	LEFT EYE
CORNEA	NORMAL	NORMAL
PUPIL	NORMAL	NORMAL
SCLERA	NORMAL	NORMAL
EYE MOVEMENTS	NORMAL	NORMAL
REFRACTIVE ERROR	NORMAL	NORMAL
COLOUR VISION	NORMAL	NORMAL

NO H/O GLAUCOMA, INFECTION, REDNESS, SQUINT, STYE, CHALAZION, CATARACT, CONJUNCTIVITIS

HEALTHCARE
 MEDICAL CENTRE & DIAGNOSTICS
 MAHAVIR SURF ALI WADI SOCIETY
 SAI ANAGAR ROAD, MAHAVIR NAGAR
 KANDIVALI WEST, MUMBAI - 400 069
 TEL : 6522 6565

- COMPUTU. PATHOLOGY • ALLERGY TESTING
- DIGITAL WHOLE BODY X-RAYS
- DIGITAL 3D SONOGRAPHY
- DIGITAL WHOLE BODY COLOUR DOPPLER
- DIGITAL 2-D ECHO WITH COLOUR DOPPLER
- E.C.G. • LUNG FUNCTION TEST
- MAMMOGRAPHY & BONE MINERAL DENSITOMETRY

- COMPUTERISED STRESS TEST
- DENTAL
- ADVANCED DENTISTRY
- PHYSIOTHERAPY
- AUDIOMETRY & SPEECH THERAPY
- FULL BODY HEALTH CHECK-UPS
- CORPORATE HEALTH CHECKUPS



HEALTHCARE

MEDICAL CENTRE & DIAGNOSTICS

NAME	MR NIRAJ DUBEY	DATE	14.09.2024
		AGE	28 YRS
REF. BY DR	MEDIWHEEL	SEX	MALE

X-RAY CHEST (PAVIEW).

The lungs on the either side show equal translucency.

The pleural spaces are normal.

The cardiac size is normal.

The domes of the diaphragms are normal in position, and show smooth outline.

Ribs appear normal.

IMPRESSION :

NO EVIDENCE OF PLEURAL OR PARENCHYMAL PATHOLOGY IS NOTED.

Correlate clinically .


DR,SACHIN JADKAR
 Consultant Radiologist

Note : Investigations have their limitations. Solitary radiological investigations never confirm the final diagnosis. They only help in diagnosing the disease in correlation to clinical symptoms and other related tests. Please interpret accordingly

- COMPU. PATHOLOGY
- DIGITAL X-RAY
- DIGITAL SONOGRAPHY
- DIGITAL COLOR DOPPLER
- 2D ECHO CARDIOGRAPHY
- MAMMOGRAPHY & BONE MINERAL DENSITOMETRY (BMD)
- ECG ■ PFT
- COMPU. TREADMILL TEST
- PHYSIOTHERAPY
- DENTAL
- HEALTH CHECK-UP



ELECTROCARDIOGRAM (ECG)

MIR NIRAJ DUBEY
 ELIC8367 14-Sep-2024
 ECG

PATIENT MR NIRAJ DUBEY AGE 29 SEX M
 REF. BY DR. MEDICHEEL DATE 14-Sep-2024

INTERPRETATION : WNL

Dr. YOSHITHA M.D
 Physician & Cardiologist
 Reg. No. 71131

Healthcare
 Sattva
 Kalyan
 Tel. No. 2869 7808

0.67Hz - 35Hz AC 60Hz 25 mm/s 10 mm/mv

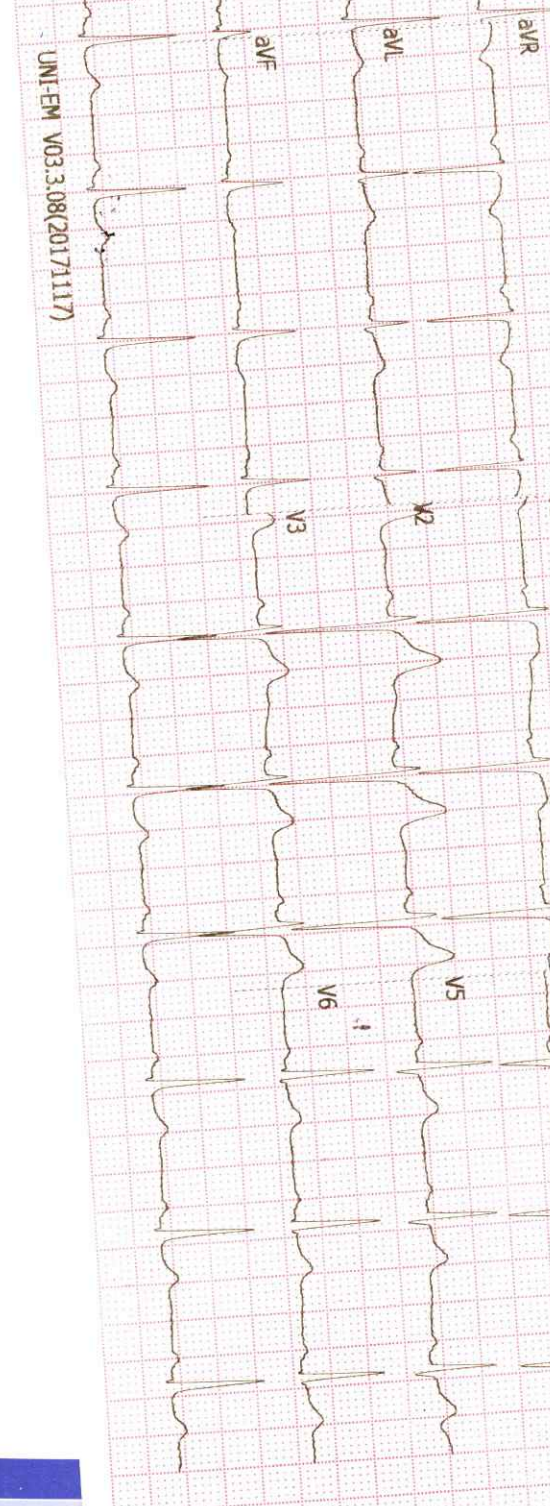

NSD-7.

History :

B.P. :

Drugs :

Standard :

Auricular Rate :

Ventricular Rate : *86/min*

Rhythm : *Normal*

Mechanism :

Voltage :

Axis :

P. Waves :

PR Interval :

Q. Waves :

QRS Interval :

ST Segment :

T. Waves :

QT Interval :

Extra Systoles :

REMARKS & CONCLUSIONS : *WNL*