

DR. NETRAVALKAR'S ASHWINI PATHOLOGY LABORATORY

(For all investigation in Histopathology, Cytopathology, Haematology, Clinical Pathology, Microbiology & Hormonal Chemistry)

Consultant Pathologist **Dr. Prasad Netravalkar** MBBS, MD (Path) BOM

(HOME COLLECTION FACILITY AVAILABLE)

Panaji : 1st, Floor, Rizvi Sadan, Above Saroj Emporium, Near Inox Theatre, Opp. Municipal Market, Panaji.

Ph.: 2229142, 8407912840, 8390242524

E-mail : ashwinilabpanaji@gmail.com, drprasadnetravalkar@gmail.com

Mapusa : F8, Ramchandra Chambers, 1st Floor, Mapusa Clinic Road, Mapusa - Bardez, Goa. Ph.: 2252320, 2250709

Sanquelim : 1st floor, Shanta Commercial Complex, Sanquelim - Goa. Ph.: 2364524, 9067292714

Pt.No. : 64 180324

Pt.Name : - Tsering Dolma

Age : 37 Yrs. Sex : F

Ref. By : -

Date : 18-03-2024

Normal Range

COMPLETE HEMOGRAM

Haemoglobin	: 12.1	g/dl	11.5 - 16.5 g/dl
W.B.C Count	: 5100	cells/ cu-mm	4000 - 11000 cells/ cu-mm
R.B.C Count	: 3.78	millions / cu-mm	3.8 - 4.5 millions / cu-mm
MCV	: 89.6	fl	80 - 99 fl
MCH	: 31.9	Pg	27 - 33 Pg
MCHC	: 35.6	%	32 - 37 %
PCV	: 33.9	%	37 - 47 %
Platelet Count	: 1.93	lakhs /cu mm	1.5 - 4.5 lakhs /cu mm
E.S.R (Westergren)	: 23	mm/hr	0 - 20 mm/hr

DIFFERENTIAL COUNT

Stab Cells	: 03	%	1-5 %
Neutrophils	: 53	%	40- 60 %
Lymphocytes	: 35	%	20 - 45 %
Eosinophils	: 02	%	1 - 6 %
Monocytes	: 07	%	0 - 10 %
Basophils	: 00	%	0 - 1 %
Abnormal Cells	: Nil		

SMEAR EXAMINATION

RBC Morphology	: Normocytic , Normochromic
W.B.C Morphology	: Within Normal Limits
Platelets on Smear	: Adequate
Parasites	: Absent
Blood Group	: 'O' Rh Positive



(Handwritten signature)

Pathologist

Dr. Prasad Netravalkar

MBBS, MD (Bom)
GMC Reg. No. 1294

We Care

All Diagnostic facilities under one roof in Panaji centre - Lab, ultrasound, X ray, ECG, TMT, ECHO

**DR. NETRAVALKAR'S
ASHWINI PATHOLOGY LABORATORY**

(For all investigation in Histopathology, Cytopathology, Haematology, Clinical Pathology, Microbiology & Hormonal Chemistry)

Consultant Pathologist : **Dr. Prasad Netravalkar** MBBS, MD. (Path) BOM

(HOME COLLECTION FACILITY AVAILABLE)

Panaji : 1st, Floor, Rizvi Sadan, Above Saroj Emporium, Near Inox Theatre, Opp. Municipal Market, Panaji.
Ph.: 2229142, 8407912840, 8390242524

E-mail : ashwinilabpanaji@gmail.com, drprasadnetravalkar@gmail.com

Mapusa : F8, Ramchandra Chambers, 1st Floor, Mapusa Clinic Road, Mapusa - Bardez, Goa. Ph.: 2252320, 2250709

Sanquelim : 1st floor, Shanta Commercial Complex, Sanquelim - Goa. Ph.: 2364524, 9067292714

Pt.No. : 64 180324

Pt.Name : - Tsering Dolma

Age : 37 Yrs. Sex : F

Ref. By : -

Date : 18-03-2024

Fasting Blood Sugar : 99.0 mg/dl Normal Range
70-110 mg/dl

GLYCOSYLATED HAEMOGLOBIN IN BLOOD (HPLC METHOD)

HbA1C : 5.40 %

Mean Blood Glucose : 107 mg %

INTERPRETATION:

HbA1c %

NORMAL

Below 6.5 %

GOOD DIABETIC CONTROL

6.5 % - 7.5 %

FAIR CONTROL

7.5 % - 8.0 %

UNSATISFACTORY CONTROL

8.0 % - 10.0 %

POOR CONTROL

Above 10.0 %



Pathologist



Dr. Prasad Netravalkar
MBBS, MD (Bom)
GMC Reg. No. 1294

We Care

All Diagnostic facilities under one roof in Panaji centre - Lab, ultrasound, X ray, ECG, TMT, ECHO

DR. NETRAVALKAR'S ASHWINI PATHOLOGY LABORATORY

(For all investigation in Histopathology, Cytopathology, Haematology, Clinical Pathology, Microbiology & Hormonal Chemistry)

Consultant Pathologist : **Dr. Prasad Netravalkar** MBBS, MD (Path) BOM.

(HOME COLLECTION FACILITY AVAILABLE)

Panaji : 1st, Floor, Rizvi Sadan, Above Saroj Emporium, Near Inox Theatre, Opp. Municipal Market, Panaji.
Ph.: 2229142, 8407912840, 8390242524

E-mail : ashwinilabpanaji@gmail.com, drprasadnetravalkar@gmail.com

Mapusa : F8, Ramchandra Chambers, 1st Floor, Mapusa Clinic Road, Mapusa - Bardez, Goa. Ph.: 2252320, 2250709

Sanquelim : 1st floor, Shanta Commercial Complex, Sanquelim - Goa. Ph.: 2364524, 9067292714

Pt.No. : 64 180324

Pt.Name : - Tsering Dolma

Age : 37 Yrs. Sex : F

Ref. By : -

Date : 18-03-2024

Normal Range

LIPID PROFILE

Total Cholesterol	: 152.0 mg/dl	130 - 220 mg/dl
S. Triglycerides	: 94.0 mg/dl	35 - 170 mg/dl
HDL Cholesterol	: 40.0 mg/dl	> 45 mg/dl
LDL Cholesterol	: 93 mg/dl	< 130 mg/dl
VLDL Cholesterol	: 19 mg/dl	Upto 35 mg/dl
TC/HDL Ratio	: 3.8	< 4.5
LDLC/HDL Ratio	: 2.3	2.5 - 3.5


Pathologist

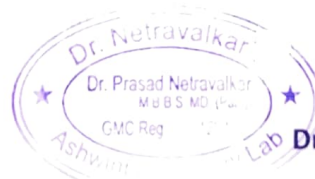

Dr. Prasad Netravalkar
MBBS, MD (Bom)
GMC Reg. No. 1294

We Care

All Diagnostic facilities under one roof in Panaji centre - Lab. ultrasound. X ray. ECG. TMT. ECHO

DR. NETRAVALKAR'S ASHWINI PATHOLOGY LABORATORY

(For all investigation in Histopathology, Cytopathology, Haematology, Clinical Pathology, Microbiology & Hormonal Chemistry)

Consultant Pathologist : **Dr. Prasad Netravalkar** MBBS, MD (Path) BOM

(HOME COLLECTION FACILITY AVAILABLE)

Panaji : 1st, Floor, Rizvi Sadan, Above Saroj Emporium, Near Inox Theatre, Opp. Municipal Market, Panaji.
Ph.: 2229142, 8407912840, 8390242524

E-mail : ashwinilabpanaji@gmail.com, drprasadnetravalkar@gmail.com

Mapusa : F8, Ramchandra Chambers, 1st Floor, Mapusa Clinic Road, Mapusa - Bardez, Goa. Ph.: 2252320, 2250709

Sanquelim : 1st floor, Shanta Commercial Complex, Sanquelim - Goa. Ph.: 2364524, 9067292714

Pt.No. : 64 180324

Pt.Name : - Tsering Dolma

Ref. By : -

Age : 37 Yrs. Sex : F

Date : 18-03-2024

Normal Range

LIVER FUNCTION TEST

S. Bilirubin (Total)	: 0.38	mg/dl	0 - 1 mg/dl
S. Bilirubin (Direct)	: 0.19	mg/dl	0 - 0.25 mg/dl
S. Bilirubin (Indirect)	: 0.19	mg/dl	0 - 0.75 mg/dl
S.G.O.T	: 17.0	U/L	0 - 42 U/L
S.G.P.T	: 24.0	U/L	0 - 42 U/L
S. Alkaline Phosphatase	: 94.0	IU/L	15 - 112 IU/L
GGTP	: 23.0	U/L	9-37 U/L
Total Proteins	: 6.70	g/dl	6.0 - 10.0 g/dl
S. Albumin	: 4.0	gm%	3.2 - 5.5 gm%
S. Globulin	: 2.7	g/dl	2.3 - 3.5 g/dl
A/G Ratio	: 1.5 : 1		

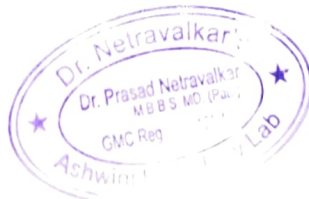

[Handwritten Signature]
Pathologist

Dr. Prasad Netravalkar
MBBS, MD (Bom)
GMC Reg. No. 1294

We Care

All Diagnostic facilities under one roof in Panaji centre - Lab, ultrasound, X ray, ECG, TMT, ECHO

DR. NETRAVALKAR'S ASHWINI PATHOLOGY LABORATORY

(For all investigation in Histopathology, Cytopathology, Haematology, Clinical Pathology, Microbiology & Hormonal Chemistry)

Consultant Pathologist : **Dr. Prasad Netravalkar** MBBS, MD (Path) BOM

(HOME COLLECTION FACILITY AVAILABLE)

Panaji : 1st, Floor, Rizvi Sadan, Above Saroj Emporium, Near Inox Theatre, Opp. Municipal Market, Panaji.
Ph.: 2229142, 8407912840, 8390242524

E-mail : ashwinilabpanaji@gmail.com, drprasadnetravalkar@gmail.com

Mapusa : F8, Ramchandra Chambers, 1st Floor, Mapusa Clinic Road, Mapusa - Bardez, Goa. Ph.: 2252320, 2250709

Sanquelim : 1st floor, Shanta Commercial Complex, Sanquelim - Goa. Ph.: 2364524, 9067292714

Pt.No. : 64 180324

Pt.Name : - Tsering Dolma

Ref. By : -

Age : 37 Yrs. Sex : F

Date : 18-03-2024

Normal Range

KIDNEY FUNCTION TESTS

Blood Urea	: 20.0 mg/dl	15 - 40 mg/dl
S. Creatinine	: 0.81 mg/dl	0.5 - 1.2 mg/dl
S. Uric Acid.	: 5.10 mg/dl	1.5 - 6.0 mg/dl
S. Sodium	: 141.6 mEq/L	135 - 155 mEq/L
S. Potassium	: 3.50 mEq/L	3.5 - 5.5 mEq/L
S. Chlorides	: 99.3 mEq/L	99 - 108 mEq/L



(Handwritten signature)
18/3/24

Pathologist

Dr. Prasad Netravalkar
MBBS, MD (Bom)
GMC Reg. No. 1294

We Care

All Diagnostic facilities under one roof in Panaji centre - Lab, ultrasound, X ray, ECG, TMT, ECHO

**DR. NETRAVALKAR'S
ASHWINI PATHOLOGY LABORATORY**

(All investigation in Histopathology, Cytopathology, Haematology, Clinical Pathology, Microbiology & Hormonal Chemistry)
Consultant Pathologist : **Dr. Prasad Netravalkar** MBBS, MD. (Path) BOM.
(HOME COLLECTION FACILITY AVAILABLE)

Panaji : 1st, Floor, Rizvi Sadan, Above Saroj Emporium, Near Inox Theatre, Opp. Municipal Market, Panaji.
Ph.: 2229142, 8407912840, 8390242524

E-mail : ashwinilabpanaji@gmail.com, drprasadnetravalkar@gmail.com

Mapusa : F8, Ramchandra Chambers, 1st Floor, Mapusa Clinic Road, Mapusa - Bardez, Goa. Ph.: 2252320, 2250709

Sanquelim : 1st floor, Shanta Commercial Complex, Sanquelim - Goa. Ph.: 2364524, 9067292714

Pt.No. : 64 180324

Pt.Name : - Tsering Dolma

Age : 37 Yrs. Sex : F

Ref. By : -

Date : 18-03-2024

EXAMINATION OF URINE

PHYSICAL EXAMINATION

Quantity : 20 ml
Colour : Pale Yellow
Appearance : Slightly Hazy
pH : 6.5
Specific Gravity : 1.010

CHEMICAL EXAMINATION

Proteins : Present (+)
Glucose : Absent
Ketone Bodies : Absent
Bile Salts : Absent
Bile Pigments : Absent
Occult Blood : Negative
Urobilinogen : Normal

MICROSCOPIC EXAMINATION [As per hpf]

Epithelial Cells : 0 - 1 /hpf
Pus Cells : 3 - 4 /hpf
Red Blood Cells : Absent
Casts : Absent
Crystals : Absent



Pathologist



Dr. Prasad Netravalkar
MBBS, MD (Bom)
GMC Reg. No. 1294

We Care

All Diagnostic facilities under one roof in Panaji centre - Lab, ultrasound, X ray, ECG, TMT, ECHO

DR. NETRAVALKAR'S ASHWINI PATHOLOGY LABORATORY

(For all investigation in Histopathology, Cytopathology, Haematology, Clinical Pathology, Microbiology & Hormonal Chemistry)
Consultant Pathologist : **Dr. Prasad Netravalkar** MBBS, MD. (Path) BOM.

(HOME COLLECTION FACILITY AVAILABLE)

Panaji : 1st, Floor, Rizvi Sadan, Above Saroj Emporium, Near Inox Theatre, Opp. Municipal Market, Panaji.
Ph.: 2229142, 8407912840, 8390242524

E-mail : ashwinilabpanaji@gmail.com, drprasadnetravalkar@gmail.com

Mapusa : F8, Ramchandra Chambers, 1st Floor, Mapusa Clinic Road, Mapusa - Bardez, Goa. Ph.: 2252320, 2250709

Sanquelim : 1st floor, Shanta Commercial Complex, Sanquelim - Goa. Ph.: 2364524, 9067292714

Patient Name : TSERING DOLMA

Age / Gender : 37 / Female

Patient ID : 31374

Source : DIRECT

Referral : SELF

Reporting Time : Mar 18, 2024, 01:23 p.m.

Sample ID :



240780022

Test Description	Value(s)	Reference Range	Unit
Thyroid Profile			
T3 (Total) Method : Serum ECL	1.80	1.30 - 3.10	nmol/l
T4 (Total)* Method : Serum ECL	72.81	66.0 - 181.0	nmol/l
TSH(Ultrasensitive)* Method : Srum ECL	1.83	0.270 - 4.20	uIU/ml

END OF REPORT

Pathologist

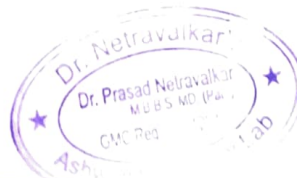

Dr. Prasad Netravalkar
MBBS, MD (Bom)
GMC Reg. No. 1294

Page 1 of 1

We Care

All Diagnostic facilities under one roof in Panaji centre - Lab, ultrasound, X ray, ECG, TMT, ECHO

**DR. NETRAVALKAR'S
ASHWINI PATHOLOGY LABORATORY**

(For all investigation in Histopathology, Cytopathology, Haematology, Clinical Pathology, Microbiology & Hormonal Chemistry)
Consultant Pathologist : **Dr. Prasad Netravalkar** MBBS, MD. (Path) BOM
(HOME COLLECTION FACILITY AVAILABLE)

Panaji : 1st, Floor, Rizvi Sadan, Above Saroj Emporium, Near Inox Theatre, Opp. Municipal Market, Panaji.
Ph.: 2229142, 8407912840, 8390242524

E-mail: ashwinilabpanaji@gmail.com, drprasadnetravalkar@gmail.com

Mapusa : F8, Ramchandra Chambers, 1st Floor, Mapusa Clinic Road, Mapusa - Bardez, Goa. Ph.: 2252320, 2250709

Sanquelim : 1st floor, Shanta Commercial Complex, Sanquelim - Goa. Ph.: 2364524, 9119574524

Patients Name : Tsering Dolma , 37yrs/F

Date : 19/03/24

Ref. by Dr :

CYTOPATHOLOGY REPORT

Specimen Sent : Pap Smears.

Report : Pap smears show moderate sheets of intermediate epithelial cells, few sheets of superficial epithelial cells and occasional groups of endocervical epithelial cells.

The epithelial cells show normal nucleus:cytoplasm ratio. Their nuclear chromatin is regular and well scattered.

Few neutrophils&Dod .Bacilli are seen in background.

No fungi or protozoa seen.

No evidence of dysplasia or malignancy seen.

Opinion : Suggestive of Mild Nonspecific Inflammation.



Pathologist



Dr. Prasad Netravalkar
MBBS, MD (Bom)
GMC Reg. No. 1294

We Care

All Diagnostic facilities under one roof in Panaji centre - Lab. ultrasound. X ray. ECG. TMT. ECHO

CERTIFICATE OF MEDICAL FITNESS

This is to certify that I have conducted the clinical examination

of Tejesing Dolma on 18/3/24.

After reviewing the medical history and on clinical examination it has been found that he/she is

<ul style="list-style-type: none">• Medically Fit• Fit with restrictions/recommendations <p style="margin-left: 20px;">Though following restrictions have been revealed, in my opinion, these are not impediments to the job.</p><p>1.....</p><p>2.....</p><p>3.....</p><p>However the employee should follow the advice/medication that has been communicated to him/her.</p><p>Review after _____</p>• Currently Unfit. Review after _____ recommended• Unfit	T <input checked="" type="checkbox"/>
--	--

Dr. 
Medical Officer
The Apollo Clinic, (Location)

This certificate is not meant for medico-legal purposes

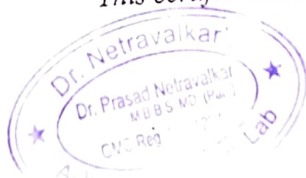

MER- MEDICAL EXAMINATION REPORT

Date of Examination	18 th March 2024		
NAME	Ishing Dalma		
AGE	37	Gender	F
HEIGHT(cm)	166	WEIGHT (kg)	58
B.P.	122 / 82 mmHg		
ECG	Normal		
X Ray	Normal		
Vision Checkup	Color Vision : Normal		
	Far Vision Ratio : 6/6		
	Near Vision Ratio : 6/6		
Present Ailments	- NO -		
Details of Past ailments (If Any)	- NO -		
Comments / Advice : She /He is Physically Fit	She is Physically Fit		

Signature with Stamp of Medical Ex



भारत सरकार
Government of India

सेरिंग दोल्मा
Tsering Dolma
जन्म तिथि / DOB : 01/09/1986
महिला / Female



6308 3567 2398

मेरा आधार, मेरी पहचान

Handwritten signature in blue ink

Dr. Prasad Netravalkar
Lab

Handwritten signature in blue ink

Dr. Netravalkar
Dr. Prasad Netravalkar
M. B. B. (Ph.D.)
Dr. Prasad Netravalkar
Lab



Dr. Netravalkar
Dr. Prasad Netravalkar
M.B.S. (D. Path)
GMC Panaji
Ashwini
Lab

 GPS Map Camera



Panaji, Goa, India
Velho Trade Center, General Bernardo Guedes Rd, Panjim, OPP,
Panaji, Goa 403001, India
Lat 15.498618°
Long 73.822526°
18/03/24 08:43 AM GMT +05:30

201,202,203, Rizvi Sadan, 2nd Floor, Near Municipal Market, Next to Vaidya Hospital, Panaji - Goa.
Tel.: 0832 2238122 | Email : drashanetravalkar@gmail.com

NAME: MS. TSERING DOLMA

DATE: 18/03/2024

AGE: 37YRS

SEX: F

REF BY: DR.SELF

ULTRASONOGRAPHY OF ABDOMEN AND PELVIS

LIVER – It shows normal echotexture and size. No focal lesions are seen. Intrahepatic biliary and portal radicals appear normal. Length of liver is 11.4cm.PV -9mm.

PANCREAS— It shows normal echotexture and size. No focal lesions are seen.

GALL BLADDER---It is moderately distended. No calculus is seen. Pericholecystic space is normal.CBD is normal.

SPLEEN----- It shows normal echotexture and size. Length of spleen is 7.2cm.

BOTH KIDNEYS Both kidneys show normal echotexture and size. Perirenal space is normal. Corticomedullary differentiation is seen well .No calculus or hydronephrosis is seen .

Right kidney--measures 10.3cm x 3cms .

Left kidney—measures 10.7cms x5cms.

Urinary Bladder is well distended .No calculus and mass is seen.Both vesicoureteric junctions are normal.

UTERUS : It is anteverted and It measures 7.5cms x3.7cms x 4.5cms.

Myometrium show normal echotexture. No mass is seen.

Endometrial thickness is 10mm.

Both ovaries show normal echotexture and size.

Right ovary—measures 3.2cms x2.1cms.

Left ovary -measures 2.9cms x 2cms .

No adnexal mass is seen.Free fluid is seen in pelvis.Plenty of bowel gases are seen.

Impression : Normal study.

With regards,

DR.ASHADEVI NETRAVALKAR,MD
RADIOLOGIST

MBBS., MD, AFII
Consultant Radiologist
2nd Floor, Rizvi Sadan Panaji
0832 2238122 / 0832 2238122

Dr. Netravalkar's Imaging Centre

Dr. Ashadevi Netravalkar

MBBS., MD, AFIH

Consultant Radiologist & Sonologist

Name : ISERING DOLMA
Age : 37 F Date : 18-03-2024
Investigation : ECC
Ref. by Dr. : _____

201,202,203, Rizvi Sadan, 2nd Floor, Near Municipal Market,

Next to Vaidya Hospital, Panaji - Goa.

Tel.: 0832 2238122 | Email : drashanetravalkar@gmail.com

Timing : 8.00 am to 1.00 pm | 4.00 pm to 7.00 pm

ID: 4293 18-03-2024 22:34:11

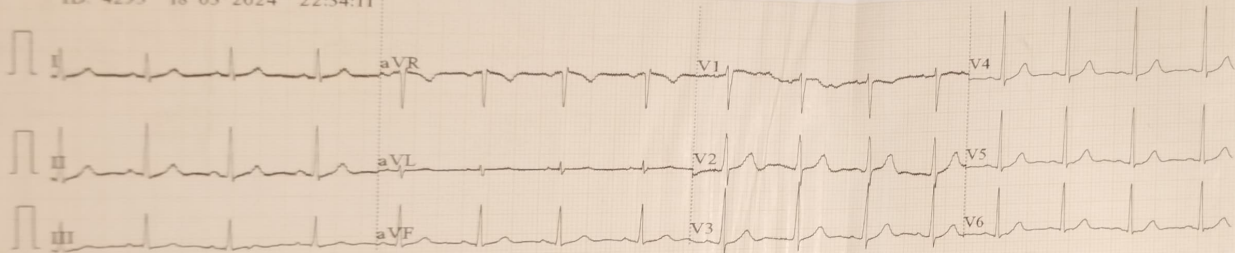

0.5-100Hz 25mm/s 10mm/mV ♥91 V1.0 SEMIP V1.7

CARDIART

ID: 4293

Female / mmHg
37Years cm kg

HR	:	93	bpm
P	:	90	ms
PR	:	129	ms
QRS	:	69	ms
QT/QTc	:	316/394	ms
QRST	:	57.62/49	°
RV5SV1	:	1.476/0.917	mV

ECG is normal
18/3/24



DR. SIGN.