Name: Mr. SAMPATH KUMAR MANVI

Age/Gender: 54 Y/M Address: MYSORE

Location: MYSORE, KARNATAKA

Doctor:

Department: GENERAL

Rate Plan: MYSORE_06042023

Sponsor: ARCOFEMI HEALTHCARE LIMITED

Consulting Doctor: Dr. SABAH JAVED

HT-CHIEF COMPLAINTS AND PRESENT KNOWN ILLNESS

Present Known Illness

Diabetes Mellitus: No History of Diabetes Mellitus,

Hypertension: No History of Hypertension,

Heart disease: No History of Ischeamic Heart Disease,

SYSTEMIC REVIEW

**Weight

--->: Stable,

Number of kgs: 74,

HT-HISTORY

Past Medical History

PAST MEDICAL HISTORY: Nil Significant,

**Cancer: NIL,

PHYSICAL EXAMINATION

PHYSICAL EXAMINATION

Constitutional: Normal,

Eyes: Normal,

ENT: Normal,

Cardiovascular: Normal,

Respiratory: Normal,

Gastrointestinal: Normal,

Genitourinary: Normal,

Musculoskeletal: Normal,

Integumentary: Normal,

Neurological: Normal,

Psychiatric: Normal,

Endocrine: Normal,

MR No: Visit ID: Visit Date:

CMYS.0000058680 CMYSOPV119774 29-11-2023 08:12

Discharge Date:

Referred By:

SELF

Hematologic/Lymphatic/Immuno: Normal,

Allergic/Immunologic: Normal,

SYSTEMIC EXAMINATION

IMPRESSION

IMPRESSION

Finding Category: within normal limits,

ECG

: NORMAL,

X-Ray

: NORMAL,

RECOMMENDATION

Fitness Report

Fitness.: YES,

DISCLAIMER

Disclaimer: The health checkup examinations and routine investigations have certain limitations and may not be able to detect all the diseases. Any new or persisting symptoms should be brought to the attention of the consulting physician. Additional tests, consultations and follow up may be required in some cases.,

Doctor's Signature





CERTIFICATE OF MEDICAL FITNESS

Mr Sampath Kumer Many 29/11/23

This is to certify that I have conducted the clinical examination

Med	cally Fit
Fit w	ith restrictions/recommendations
impe	igh following restrictions have been revealed, in my opinion, these are not diments to the job.
1	Storet Chyconic Control Po Continue the Anti DM duege
2	Po Continue the Anti DY dreigs
3	
	rever the employee should follow the advice/medication that has been municated to him/her.
Rev	ew after
	ently Unfit.
Rev	ew afterrecommended

Medical Officer

This certificate is not meant for medico dend purposes, Mysore - 02

The Apollo CliniC Mysore # 23, 1st Floor,

Ph: 0821-4000040/41

Apollo Health and Lifestyle Limited

(CIN U85110TG2000PLC115819)

Regd. Office 1: 10-60/62, Ashoka Raghupathi Chambers, 5th Floor, Begumpet, Hyderabad, Telangana - 500 016 Ph. No. 040-4904 7777 Fax No. 4904 7744 | Email ID enquiry apollohi.com | www.apollohi.com

APOLLO CLINICS NETWORK KARNATAKA

Bangalore (Basavanagucii | Bellandur | Electronic City | Fraser Town | HSR Layout | Indira Nagar | JP Nagar | Kundalahalli | Koramangala | Sarjapur Road) Mysore (VV Mohalla)

Online appointments, www apolloclinic com

TO BOOK AN APPOINTMENT



Date

29-11-2023

MR NO

: CMYS.0000058680

Department

: GENERAL

Doctor

: Dunny HB

Name

Mr. SAMPATH KUMAR MANVI

Registration No

Age/ Gender : 54 Y / Male

Qualification

Consultation Timing:

08:12

Height:	Weight:	BMI:	Waist Circum :
Temp:	Pulse: 780	Resp: 20W	B.P: 150 m

General Examination / **Allergies History**

Clinical Diagnosis & Management Plan

Go Tran not Ry

HBAN 98

Regalir Guerlin

T- ORRA MET 10/500 - (16)
To Bentamme plus - (15)

PLA 15 days

Follow up date:

Doctor Signature

Apollo Clinic # 23, 1st Floor, Kalidasa Road, Mysore - 02 Ph: 0821-4006040/41

Date

: 29-11-2023

MR NO

: CMYS.0000058680

Department

: GENERAL

Doctor

: Dunish HB

Name

: Mr. SAMPATH KUMAR MANVI

Registration No

Qualification

Age/ Gender

: 54 Y / Male

Consultation Timing:

Height:	Weight:	BMI:	Waist Circum:
Temp:	Pulse: Four	Resp: 2001	B.P: 150 m 1
			150

General Examination / **Allergies History**

Clinical Diagnosis & Management Plan

Vision Rt Eye

Lt Eyr

Nooned

Follow up date:

Doctor Signature

Apollo Clinic # 23, 1st Floor, Kalidasa Road, Mysore - 02 Ph: 0821-4006040/41

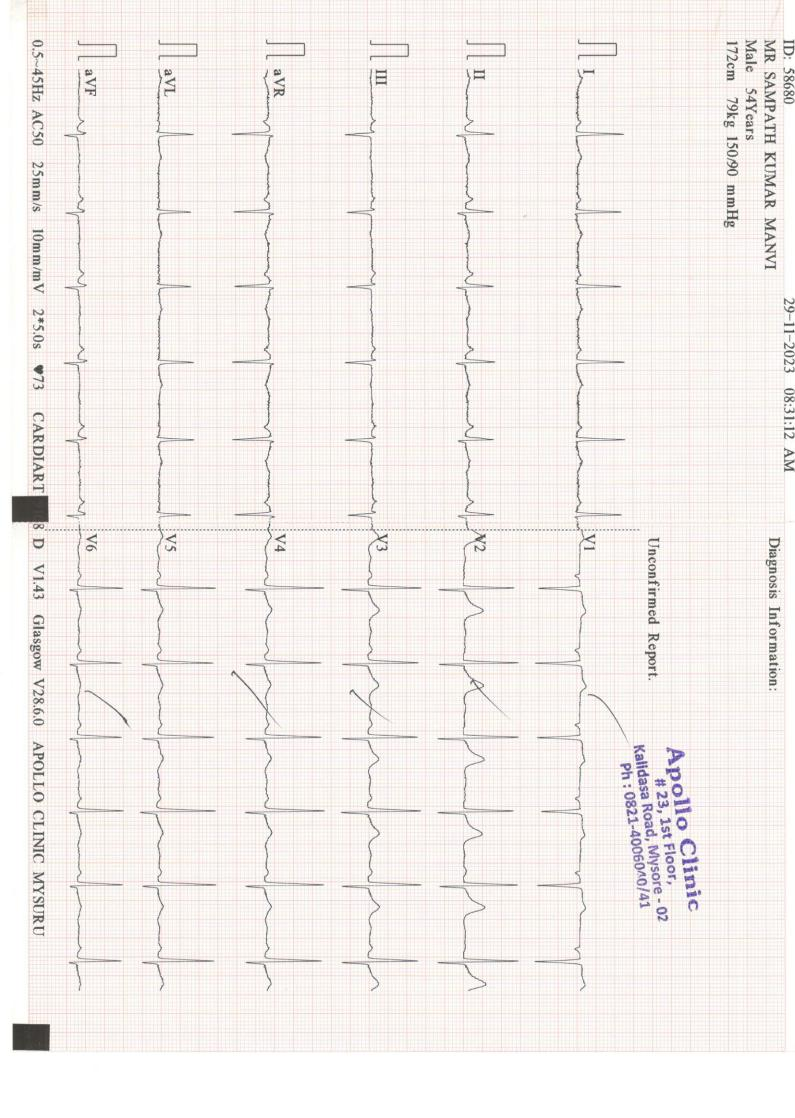





Patient Name

: Mr. SAMPATH KUMAR MANVI

Age

: 54 Y M

UHID

: CMYS.0000058680

OP Visit No

: CMYSOPV119774

Reported on

: 29-11-2023 15:41

Printed on

: 29-11-2023 15:42

Adm/Consult Doctor

Ref Doctor

: SELF

DEPARTMENT OF RADIOLOGY

X-RAY CHEST PA

Both lung fields and hila are normal.

No obvious active pleuro-parenchymal lesion seen.

Both costophrenic and cardiophrenic angles are clear.

Both diaphragms are normal in position and contour.

Thoracic wall and soft tissues appear normal.

IMPRESSION: NORMAL STUDY.

· Produj-

Printed on: 29-11-2023 15:41

--- End of the Report---

Dr. PRADEEP KUMAR C N MBBS DNB(RADIOLOGY) Radiology

Apollo Health and Lifestyle Limited

ICIN U85110TG2000PLC115819)

Regd Office 1 10-60-62, Ashoka Raghupathi Chambers 5th Floor Begumpet, Hyderabad Telangana - 500 016 Ph.No. (140: 4904 7777 Fax No. 4904 7744 | Email ID enquiry - apollohi com | www.apollohi.com

APOLLO CLINICS NETWORK KARNATAKA

Bangalore (Basavanagudi | Bellandur | Electronic City | Fraser Town | HSR Layout | Indira Nagar | JP Nagar | Kundalahalli | Karamanajala i Sarjapur Roadi Mysore (VV Mohalla)

Online appointments, www.apolloclinic.com

TO BOOK AN APPOINTMENT 1860 500 7788