



Where Healing & Care Comes Naturally

# APEX HOSPITALS MULUND

A Superspeciality Hospital

ALL CASHLESS FACILITY

Veena Nagar Phase II, Tulsi Pipe Line Road,  
Near Swapna Nagri Road, Mulund (W) Mumbai 400 080.  
email: info@apexhospitals.in | www.apexgroupofhospitals.com

visit website  
googlemap



Tele.:  
022-41624000 (100 Lines)

17/5/24

Pt Name - Varun Daga

Age - 23 Yr / m

H/o - NO - HTN / DM or any cardiac  
illness

do - No any complaint

O/E - BP - 100 / 70 mmHg

PR - 78 / min

SpO2 - 99.1.

Tem - Afeb

S/E - RS  
CVS | NAD  
CNS

BMI

WT - 63 kg

HT - 177 cm

] - 20.1. Good

Adv - ~~Aspirin~~ ~~clopidogrel~~

1



Veena Nagar Phase II, Tulsi Pipe Line Road,  
Near Swapna Nagri Road, Mulund (W) Mumbai 400 080.  
email: info@apexhospitals.in | www.apexgroupofhospitals.com

visit website  
googlemap



Tele.:  
**022-41624000 (100 Lines)**

## DEPARTMENT OF LABORATORY SCIENCES

<b>Patient Name</b>	Mr. VARUN DAGA	<b>LabNo</b>	1520	
<b>UHID/IP No</b>	120065740 / 487	<b>Sample Date</b>	17/05/2024 8:27PM	
<b>Age/Gender</b>	23 Yrs/Male	<b>Receiving Date</b>	17/05/2024 8:37PM	
<b>Bed No/Ward</b>	OPD	<b>Report Date</b>	17/05/2024 8:49PM	
<b>Prescribed By</b>	BALBIR SINGH	<b>Report Status</b>	Final	

### HAEMATOTOLOGY

Test Name	Result	Unit	Biological Ref. Range	Method
<b>COMPLETE BLOOD COUNT(CBC) EDTA WHOLE BLOOD</b>				
Sample: W. B. EDTA				
Haemoglobin Estimation (Hb)	13.4	gm/dl	12.0 - 17.0	SLS- Hb Method
RBC Count (Red Blood Cell)	4.90	10 <sup>6</sup> /uL	4.70 - 6.50	
PCV (Haematocrit)	<b>40.8 L</b>	%	42.0 - 52.0	
MCV	83.27	fl	78 - 95	Calculated
MCH	27.35	pg	26 - 31	Calculated
MCHC	32.84	gm/dl	30 - 36	Calculated
RDW	14.5	%	11.0 - 16.0	Calculated
Total Leukocyte Count (TLC)	5900	cells/cu.mm	4000.0 - 11000.0	
Neutrophil %	70	%	40 - 75	
Lymphocyte %	26	%	20 - 45	
Eosinophil %	02	%	0 - 6	
Monocytes %	02	%	1 - 10	
Basophil %	0	%	0 - 2	
WBCs Morphology	No Abnormality Detected			
RBCs Morphology	Normochromic, Normocytic			
Platelet Count	298	10 <sup>3</sup> /uL	150 - 450	DC Detection
Platelets Morphology	Adequate on smear			
MPV	7.6	fl	7 - 12	
<b>ERYTHROCYTE SEDIMENTATION RATE (ESR)</b>				
Sample: W. B. EDTA				
ESR (Erythrocyte Sed.Rate)	13	mm/hr	< 20	Westergren

--End Of Report--

**Dr. Hrishikesh N Chevle**



Where Healing & Care Comes Naturally

# APEX HOSPITALS MULUND

*A Superspeciality Hospital*

ALL  
CASHLESS  
FACILITY


Veena Nagar Phase II, Tulsi Pipe Line Road,  
Near Swapna Nagri Road, Mulund (W) Mumbai 400 080.  
email: [info@apexhospitals.in](mailto:info@apexhospitals.in) | [www.apexgroupofhospitals.com](http://www.apexgroupofhospitals.com)

visit website  
googlemap



Tele.:  
**022-41624000 (100 Lines)**

## DEPARTMENT OF LABORATORY SCIENCES

<b>Patient Name</b>	Mr. VARUN DAGA	<b>LabNo</b>	1520	
<b>UHID/IP No</b>	120065740 / 487	<b>Sample Date</b>	17/05/2024 8:27PM	
<b>Age/Gender</b>	23 Yrs/Male	<b>Receiving Date</b>	17/05/2024 8:37PM	
<b>Bed No/Ward</b>	OPD	<b>Report Date</b>	17/05/2024 8:49PM	
<b>Prescribed By</b>	BALBIR SINGH	<b>Report Status</b>	Final	

## IMMUNO-HAEMATOLOGY

Test Name	Result	Unit	Biological Ref. Range	Method
<b>BLOOD GROUPING</b>				
Sample: W. B. EDTA				
Blood Group (ABO and Rh)	"O" RH Positive			

--End Of Report--

**Dr. Hrishikesh N Chevle**



Where Healing & Care Comes Naturally

# APEX HOSPITALS MULUND

A Superspeciality Hospital

ALL CASHLESS FACILITY

Veena Nagar Phase II, Tulsi Pipe Line Road,  
Near Swapna Nagri Road, Mulund (W) Mumbai 400 080.  
email: info@apexhospitals.in | www.apexgroupofhospitals.com



Tele.:  
022-41624000 (100 Line)

## DEPARTMENT OF LABORATORY SCIENCES

<b>Patient Name</b>	Mr. VARUN DAGA	<b>LabNo</b>	1520	
<b>UHID/IP No</b>	120065740 / 487	<b>Sample Date</b>	17/05/2024 8:27PM	
<b>Age/Gender</b>	23 Yrs/Male	<b>Receiving Date</b>	17/05/2024 8:35PM	
<b>Bed No/Ward</b>	OPD	<b>Report Date</b>	17/05/2024 8:49PM	
<b>Prescribed By</b>	BALBIR SINGH	<b>Report Status</b>	Final	

## BIOCHEMISTRY

Test Name	Result	Unit	Biological Ref. Range	Method
<b>BILIRUBIN TOTAL</b>				
Bilirubin Total (TBil)	0.82	mg/dl	0.30 - 1.30	Diphenyl Diazonium Salt
Bilirubin Direct (Dbil)	0.24	mg/dl	0.00 - 0.50	
Bilirubin indirect	0.58	mg/dl	0 - 1	
<b>BUN (BLOOD UREA NITROGEN)</b>				
Sample: Serum				
UREA	26.1	mg/dl	10 - 50	CDC Urease, Colorimetric
BUN - Blood Urea Nitrogen	12.66	mg/dl		
<b>GLUCOSE (PP)</b>				
Sample: Fl. Plasma				
Blood Sugar(2 Hours PP)	112.4			
Urine PP Sugar	SNR			
Urine PP Ketone	SNR			

Note: An individual may show higher fasting glucose level in comparison to post prandial glucose level due to following reasons :  
The glycaemic index and response to food consumed, Changes in body composition, Increased insulin response and sensitivity, Alimentary hypoglycemia, Renal glycosuria, Effect of oral hypoglycaemics & Insulin treatment.

## GLUCOSE (FASTING)

Sample: Fl. Plasma	
Glucose (Fasting Blood Sugar / FBS)	102.6
Urine Fasting Sugar	SNR
Urine Fasting Ketone	SNR

Dr. Hrishikesh N Chevle



Where Healing & Care Comes Naturally

# APEX HOSPITALS MULUND

A Superspeciality Hospital

ALL  
CASHLESS  
FACILITY

Veena Nagar Phase II, Tulsi Pipe Line Road,  
Near Swapna Nagri Road, Mulund (W) Mumbai 400 080.  
email: [info@apexhospitals.in](mailto:info@apexhospitals.in) | [www.apexgroupofhospitals.com](http://www.apexgroupofhospitals.com)

visit website  
googlemap



Tele.:  
**022-41624000** (100 Lin

## DEPARTMENT OF LABORATORY SCIENCES

<b>Patient Name</b>	Mr. VARUN DAGA	<b>LabNo</b>	1520	
<b>UHID/IP No</b>	120065740 / 487	<b>Sample Date</b>	17/05/2024 8:27PM	
<b>Age/Gender</b>	23 Yrs/Male	<b>Receiving Date</b>	17/05/2024 8:35PM	
<b>Bed No/Ward</b>	OPD	<b>Report Date</b>	17/05/2024 8:49PM	
<b>Prescribed By</b>	BALBIR SINGH	<b>Report Status</b>	Final	

### SERUM CREATININE

Sample: Serum

Creatinine 0.79 mg/dl 0.70 - 1.40

### SGPT (ALT)

Sample: Serum

SGPT (ALT) 24.0

--End Of Report--

**Dr. Hrishikesh N Chevle**



Where Healing & Care Comes Naturally

# APEX HOSPITALS MULUND

A Superspeciality Hospital

ALL CASHLESS FACILITY

Veena Nagar Phase II, Tulsi Pipe Line Road,  
Near Swapna Nagri Road, Mulund (W) Mumbai 400 080.  
email: info@apexhospitals.in | www.apexgroupofhospitals.com



Tele.: 022-41624000 (100 Lin

## DEPARTMENT OF LABORATORY SCIENCES

<b>Patient Name</b>	Mr. VARUN DAGA	<b>LabNo</b>	1520	
<b>UHID/IP No</b>	120065740 / 487	<b>Sample Date</b>	17/05/2024 8:27PM	
<b>Age/Gender</b>	23 Yrs/Male	<b>Receiving Date</b>	17/05/2024 8:36PM	
<b>Bed No/Ward</b>	OPD	<b>Report Date</b>	17/05/2024 8:49PM	
<b>Prescribed By</b>	BALBIR SINGH	<b>Report Status</b>	Final	

## CLINICAL PATHOLOGY

Test Name	Result	Unit	Biological Ref. Range	Method
<b>URINE ROUTINE</b>				
Sample: Urine				
<b>PHYSICAL EXAMINATION</b>				
Quantity	20	ml		
Color	Pale Yellow			
Appearance	Slightly Hazy			
Specific Gravity	1.020		1.010 - 1.035	
<b>CHEMICAL EXAMINATION</b>				
pH	6.0		4.5 - 8.5	
Protein	Absent			
Glucose	Absent			
Ketone	Absent			
Occult Blood	Negative			
Bile Salt	Absent			
Bile Pigment	Absent			
<b>MICROSCOPIC EXAMINATION</b>				
Pus Cells	2-3			
RBCs	Absent			
Epithelial Cells	1-2			
Bacteria	Absent			
Yeast Cells	Normal		Normal	
Amorphous Deposit	Absent			

--End Of Report--

Dr. Hrishikesh N Chevle

Normal delay 28 y female



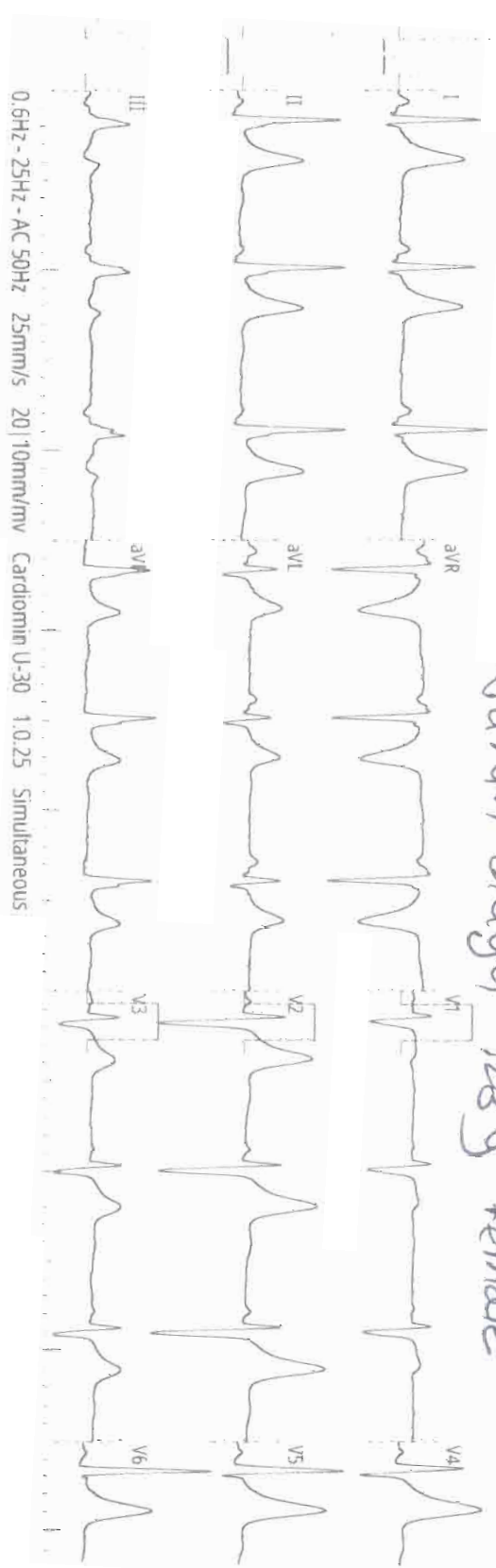

### ECG report

ID : 20240517110628  
Name :  
Gender :  
Age :  
Dept :  
Bed No :



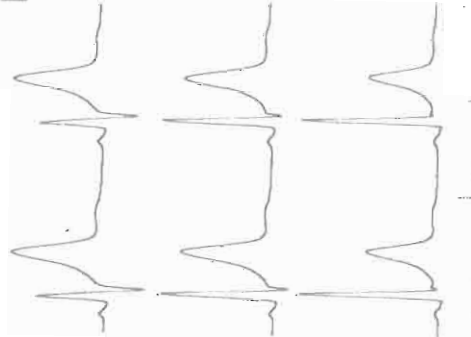

HR : 68 bpm  
PR : 90 ms  
QRS : 100 ms  
QT/QTc : 362/376 ms  
P/QRS/T : 4/47/31 \*  
RV5/SV1 : 1.466/0.627 mv  
RV5+SV1 : 2.093 mv

<<Interpretations >>  
Sinus rhythm  
Short PR interval  
Borderline ECG

Confirm and sign:  
Examination time : 2024-05-17 11:06:28





Where Healing & Care Comes Naturally

# APEX HOSPITALS MULUND DIAGNOSTIC



CASHLESS  
FACILITY

Veena Nagar, Phase 2, Tulsi Pipeline Road,  
Mulund (West), Mumbai - 400080.  
email: medical.admin\_ahm@apexhospitals.in | www.apexgroupofhospitals.com

visit website  
googlemap



Land Line No. 022 - 4162 4000  
(100 Lines)  
Reception No.: 8422854005



## APEX HOSPITALS MULUND Radiologist Report Sheet

<b>Patient Name:</b>	VARU DAGA	<b>Medical Record No:</b>	02
<b>AGE:</b>	23 YRS	<b>Accession No:</b>	
<b>Gender:</b>	MALE	<b>Location:</b>	Outpatient
<b>Type Of Study:</b>	CR Chest PA	<b>Physician:</b>	
<b>Image Count:</b>	1	<b>Exam Time:</b>	24/17/05 11:20 AM ET
<b>Requisition Time:</b>	24/17/05 04:34 PM ET	<b>Report Time:</b>	24/17/05 04:50 PM ET
<b>Clinical History:</b>	COUGH		

### RADIOGRAPH OF THE CHEST (SINGLE VIEW) May

Clinical History: COUGH

**Comparison:**

**Findings: Motion blurring is seen**

The heart, mediastinum and pulmonary hila are unremarkable. The lungs are clear. There is no pleural effusion. The bony thorax is unremarkable.

### IMPRESSION:

Normal radiograph of the chest.

Sushant Mittal  
MBBS, MD  
Consultant Radiologist

**This report has been electronically signed by: MD.Sushant Mittal**

**Quality Assurance: Agree / Disagree**

**Change in Patient Care: Yes / No**

If a significant discrepancy is found between the preliminary and final interpretations of this study, please fax back this form to 877-877-4679 with a copy of the official report so that appropriate action may be taken.

**If you would like to discuss the findings with the radiologist, please call us on 8667263435, 8668884112, 8665030726.**

**CONFIDENTIALITY STATEMENT:** This transmission is confidential and is intended to be a privileged communication. It is intended only for the use of the addressee. Access to this message by anyone else is unauthorized. If you are not the intended recipient, any disclosure, distribution or any action taken, or omitted to be taken in reliance on it is prohibited and may be unlawful. If you received this communication in error, please notify us so that return of this document to us can be arranged.

This report has been generated using RADSpa™ (www.teleradtech.com)

