

**Patient Name** : Mr. SRINATH M R

**Age/Gender** : 54 Y/M

**UHID/MR No.** : CBAS.0000090300

**OP Visit No** : CBASOPV97211

**Sample Collected on** :

**Reported on** : 27-11-2023 10:10

**LRN#** : RAD2159723

**Specimen** :

**Ref Doctor** : SELF

**Emp/Auth/TPA ID** : 277258

---

**DEPARTMENT OF RADIOLOGY**

---

**X-RAY CHEST PA**

Both lungs fields appears normal and shows normal bronchovascular markings.

Bilateral hila appears normal.

Cardiac silhouette appears normal.


Both costophrenic and cardiophrenic angles are clear.

Both diaphragms are normal in position and contour.

Thoracic wall and soft tissues appear normal.

**IMPRESSION:**

**No obvious abnormality seen in the present study.**



**Dr. V K PRNAV VENKATESH**  
**MBBS,MD**  
Radiology

<b>Name</b> : Mr. <del>SRINANTH</del> <i>Srinanth M.R</i> <b>Address</b> : BLR <b>Plan</b> : ARCOFEMI MEDIWHEEL MALE AHC CREDIT PAN INDIA OP AGREEMENT	<b>Age</b> : 54 Y <b>Sex</b> : M	<b>UHID</b> :CBAS.0000090300  <b>OP Number</b> :CBASOPV97211 <b>Bill No</b> :CBAS-OCR-59151 <b>Date</b> : 25.11.2023 09:01
--	-------------------------------------	--

Sno	Service Type/ServiceName	Department
1	ARCOFEMI - MEDIWHEEL - FULL BODY STANDARD PLUS MALE - PAN INDIA - FY2324	
<input checked="" type="checkbox"/>	GAMMA GLUTAMYL TRANSFERASE (GGT)	
<input checked="" type="checkbox"/>	HbA1c, GLYCATED HEMOGLOBIN	
<input checked="" type="checkbox"/>	LIVER FUNCTION TEST (LFT)	
<input checked="" type="checkbox"/>	X-RAY CHEST PA	
<input checked="" type="checkbox"/>	GLUCOSE, FASTING	
<input checked="" type="checkbox"/>	HEMOGRAM + PERIPHERAL SMEAR	
<input checked="" type="checkbox"/>	FITNESS BY GENERAL PHYSICIAN -	
<input checked="" type="checkbox"/>	COMPLETE URINE EXAMINATION	
<input checked="" type="checkbox"/>	PERIPHERAL SMEAR	
<input checked="" type="checkbox"/>	ECG + Echo	
<input checked="" type="checkbox"/>	BLOOD GROUP ABO AND RH FACTOR	
<input checked="" type="checkbox"/>	LIPID PROFILE	
<input checked="" type="checkbox"/>	BODY MASS INDEX (BMI)	
<input checked="" type="checkbox"/>	OPHTHAL BY GENERAL PHYSICIAN B2	
<input checked="" type="checkbox"/>	RENAL PROFILE/RENAL FUNCTION TEST (RFT/KFT)	
<input checked="" type="checkbox"/>	THYROID PROFILE (TOTAL T3, TOTAL T4, TSH)	
<input checked="" type="checkbox"/>	GLUCOSE, POST PRANDIAL (PP), 2 HOURS (POST MEAL)	

Dental  
Physio

2DEcho →

BP - 130/70  
 PE - 96  
 Wt - 96  
 WtH - 88.3  
 H5gh - 79  
 Wtgh - 173.

54years  
Male

Asian  
79kg

Vent. rate 97 bpm  
PR interval 144 ms  
QRS duration 80 ms

QT/QTc 342/434 ms  
P-R-T axes 71 69 52  
BP 130/70mmHg

Normal sinus rhythm  
Nonspecific T wave abnormality  
Abnormal ECG

Technician:  
Test ind:

Meds: BLOOD THINNER  
HYPERTENSION

Referred by: AROCIMI

Unconfirmed

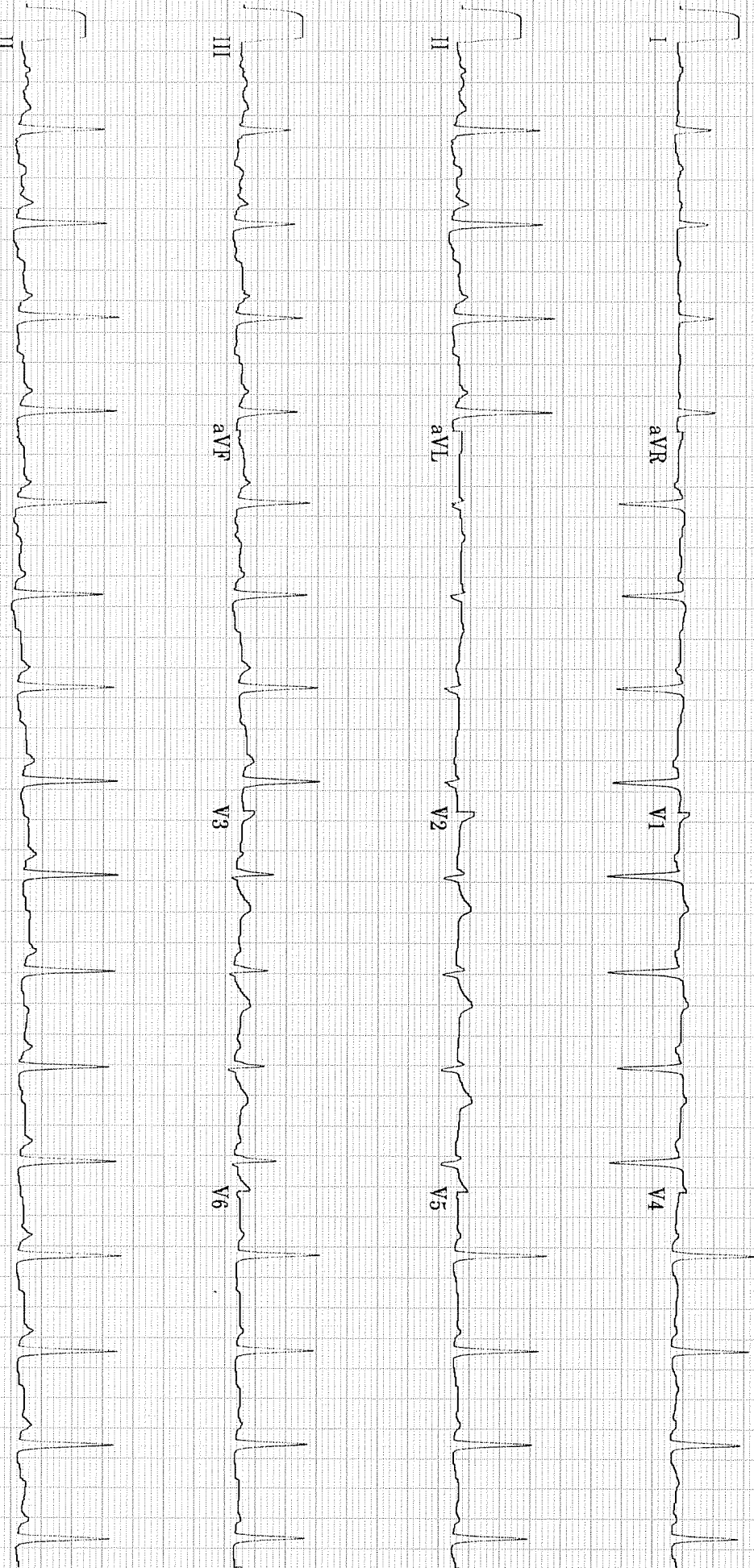

20 Hz 25.0 mm/s 10.0 mm/mV

4 by 2.5s + 1 rhythm Id

MAC55 009A

12SL™ V237

Mr. SRINATH  
64/M

Dr Anukritha Puarink  
MBBS, MS, DNB, FRCO.

Height :	Weight :	BMI :	Waist Circum :
Temp :	Pulse :	Resp :	B.P :

General Examination / Allergies  
History

Clinical Diagnosis & Management Plan

Came for regular health check up.

→ post opent - 3 1/2 years

HTN / DM / Dyslipidemia :- 10 years &  
is on Rx.

ofe: Ear }  
Nose }  
Throat } was

Adv: regular follow up.

Follow up date:

Doctor Signature

Mr. Swinath M R 54/M 90300 25/11/23

EYE CHECK UP REPORT

Vision Acuity  $\left\{ \begin{array}{l} 6/6 \\ \text{unaided} \\ 6/6 \end{array} \right.$

Digital IOP  $\left\{ \begin{array}{l} \text{N} \\ \text{N} \end{array} \right.$

Near Vision  $\left\{ \begin{array}{l} \text{N6} \\ \text{egbar} \\ \text{N6} \end{array} \right.$

Colour Vision  $\left\{ \begin{array}{l} \text{Normal} \\ \text{Normal} \end{array} \right.$

• Fundus: Normal @ study

• Ant. Segment :- LNM

• Media: Normal

• Pupil: normal

BC - pseudophakia

BC + 2.50, SPH N6, Adv glasses for near

Reading vision only

KAS



ಭಾರತೀಯ ವಿಶಿಷ್ಟ ಗುರುತಿನ ಪ್ರಾಧಿಕಾರ

ಭಾರತ ಸರ್ಕಾರ  
Unique Identification Authority of India  
Government of India

ನೋಂದಾವಣೆ ಕ್ರಮ ಸಂಖ್ಯೆ / Enrollment No.: 1208/71019/07075

To  
ಶ್ರೀನಾಥ್ ಎಮ್ ಆರ್  
Srinath M R  
S/O: M Ramachandra Rao  
#796 Brigadier Gokhale Road  
Near Rangamandira 3rd Stage BEML Layout  
Rajarajeshwarinagar Bangalore South  
Rajarajeshwarinagar Bangalore South Bangalore  
Karnataka 560098  
9980565624

02/12/2012

11755763



MN117557630DF



ನಿಮ್ಮ ಆಧಾರ್ ಸಂಖ್ಯೆ / Your Aadhaar No. :

**5246 2194 9381**

ಆಧಾರ್ - ಶ್ರೀನಾಥ್ ಎಮ್ ಆರ್



ಭಾರತ ಸರ್ಕಾರ  
GOVERNMENT OF INDIA



ಶ್ರೀನಾಥ್ ಎಮ್ ಆರ್  
Srinath M R  
ಹುಟ್ಟಿದ ವರ್ಷ / Year of Birth : 1969  
ಪುರುಷ / Male



5246 2194 9381

**Address of Diagnostic/Hospital-** Apollo Clinic, # 99, Bull Temple Road , Next to Ramakrishna mutt, Basavanagudi - 560019  
**City** : Bangalore  
**State** :  
**Pincode** : 560019  
**Appointment Date** : 25-11-2023  
**Confirmation Status** : Booking Confirmed  
**Preferred Time** : 8:30am-9:30am  
**Booking Status** : Booking Confirmed

Member Information		
Booked Member Name	Age	Gender
Lathas s	48 year	Female
SRINATH M R	54 year	Male

**Note** - Please note to not pay any amount .

**Instructions to undergo Health Check:**

- Please ensure you are on complete fasting for 10-To-12-Hours prior to check.
- During fasting time do not take any kind of medication, alcohol, cigarettes, tobacco or any other liquids (except Water) in the morning.
- Bring urine sample in a container if possible (containers are available at the Health Check centre).
- Please bring all your medical prescriptions and previous health medical records with you.
- Kindly inform the health check reception in case if you have a history of diabetes and cardiac problems.

**For Women:**

- Pregnant Women or those suspecting are advised not to undergo any X-Ray test.
- It is advisable not to undergo any Health Check during menstrual cycle.

Request you to reach half an hour before the scheduled time.

In case of further assistance, Please reach out to Team Mediwheel.

Note- Please do not pay any amount at the time of check up.

Thanks,  
Mediwheel Team

You have received this mail because your e-mail ID is registered with This is a system-generated e-mail **Arcofemi Healthcare Limited**, please don't reply to this