

Name : Mrs. VEENA H S

Age: 38 Y

UHID:CANN.0000124497

Address : 8/4 GANESHA AVENUE NGO COLONY VADAPALANI

Sex: F



Plan : ARCOFEMI MEDIWHEEL FEMALE AHC CREDIT PAN INDIA OP AGREEMENT

OP Number:CELEOPV333752

Bill No :CELE-OCR-54374

Date : 26.01.2024 09:32

Sno	Service Type/ServiceName	Department
1	ARCQFEMI - MEDIWHEEL - FULL BODY HEALTH ANNUAL PLUS CHECK - FEMALE - 2D ECHO - PAN INDIA - FY2324	
1	GAMMA GLUTAMYL TRANSFERASE (GGT) -12	
2	2D ECHO -11	
3	LIVER FUNCTION TEST (LFT)	
4	GLUCOSE, FASTING	
5	HEMOGRAM + PERIPHERAL SMEAR	
6	GYNACOELOGY CONSULTATION -16	
7	DIET CONSULTATION	
8	COMPLETE URINE EXAMINATION - pending	
9	URINE GLUCOSE (POST PRANDIAL)	
10	PERIPHERAL SMEAR	
11	ECG -13	
12	LBC PAP TEST- PAPSURE -16	
13	RENAL PROFILE/RENAL FUNCTION TEST (RFT/KFT)	
14	DENTAL CONSULTATION -15	
15	GLUCOSE, POST PRANDIAL (PP), 2 HOURS (POST MEAL)	
16	URINE GLUCOSE (FASTING)	
17	HbA1c, GLYCATED HEMOGLOBIN	
18	X-RAY CHEST PA -09	
19	ENT CONSULTATION -06	
20	FITNESS BY GENERAL PHYSICIAN - pending	
21	BLOOD GROUP ABO AND RH FACTOR	
22	LIPID PROFILE	
23	BODY MASS INDEX (BMI)	
24	OPHTHAL BY GENERAL PHYSICIAN -05	
25	ULTRASOUND - WHOLE ABDOMEN -08	
26	THYROID PROFILE (TOTAL T3, TOTAL T4, TSH)	

Mrs. Veena HS - 38 F -

26/1/24.

Dr. KRISHNA SHAN
Gynae

HC + CBC

Height :	Weight :	BMI :	Waist Circum :
Temp :	Pulse :	Resp :	B.P :

General Examination / Allergies
History

Clinical Diagnosis & Management Plan

USG - B/L Breast -

LMP - 19/1/24.

Plm - NR.

P2L2 - BOTH LSCS + F-Tdys

P/A - NAD.

PIV. / ex. @
PLS

B/L Br NO sup
thickened feet.

POW.
- R/W Rights

Follow up date:

Doctor Signature

DATE:

NAME:

AGE/SEX:

UHID:

CHIEF COMPLAINTS:

PAST/FAMILY HISTORY:

ALLERGIES:

GENERAL EXAMINATION:

PULSE: 91	BP: 153/100	TEMP:	RR:
HT: 143	WT: 87.6	WAIST:	BMI: 42.8

hip

Vision	Rt	Lt	With Correction
DISTANT	6/6	6/6	-
NEAR	20/20	20/20	-
COLOUR	N	N	normal

SYSTEMIC EXAMINATION

Chest:

Cvs:

P/A:

IMPRESSION:

FINAL RECOMMENDATION:

GENERAL PHYSICIAN

Apollo Health and Lifestyle Limited

(CIN - U85110TG2000PLC115819)

Regd. Office: 1-10-60/62, Ashoka Raghupathi Chambers, 5th Floor, Begumpet, Hyderabad, Telangana - 500 016.

Ph No: 040-4904 7777, Fax No: 4904 7744 | Email ID: enquiry@apollohl.com | www.apollohl.com

APOLLO CLINICS NETWORK KARNATAKA

NAME:	Mrs. VEENA H S
AGE / SEX:	38YRS/ FEMALE
DATE:	26/01/2024
REFERRED BY:	ARCOFEMI HEALTHCARE

ABDOMINAL ULTRASONOGRAPHY REPORT

LIVER: appear normal in size and increased echogenicity. No focal lesion seen. The intra hepatic biliary and portal venous radicals are normal. Portal vein and CBD is normal

GALL BLADDER: moderately distended and appears normal. No abnormal wall thickening / pericholecystic fluid seen.

Pancreas: normal to the extend visualized.

SPLEEN: Normal in size and echo texture. No focal lesion noted

KIDNEYS: Both kidneys are normal in position, size and echo texture. Normal cortico-medullary differentiation is maintained. No calculus/ hydronephrosis on both sides.

PELVIC ORGANS:

Urinary bladder well distended and appears normal in size, contour and wall thickness.

Uterus appear normal in size and echo texture . Myometrial echoes appear normal.
ET measures ~ 10.2 mm.

Bilateral ovaries are normal in size, shape and echo texture.

No free fluid in the abdomen and pelvis.

IMPRESSION:

- **Grade I fatty liver.**

*To correlate clinically & with other investigations.
Not for medico-legal purpose*



DR. VIGNESH K

CONSULTANT RADIOLOGIST

Apollo Health and Lifestyle Limited

(CIN - U85110TG2000PLC115819)

Regd. Office: 1-10-60/62, Ashoka Raghupathi Chambers, 5th Floor, Begumpet, Hyderabad, Telangana - 500 016.

Ph No: 040-4904 7777, Fax No: 4904 7744 | Email ID: enquiry@apollohl.com | www.apollohl.com

APOLLO CLINICS NETWORK KARNATAKA

Bangalore (Basavanagudi | Bellandur | Electronic City | Fraser Town | HSR Layout | Indira Nagar | JP Nagar | Kundalahalli | Koramangala | Sarjapur Road) **Mysore** (VV Mohalla)

Online appointments: www.apolloclinic.com

TO BOOK AN APPOINTMENT

 **1860 500 7788**





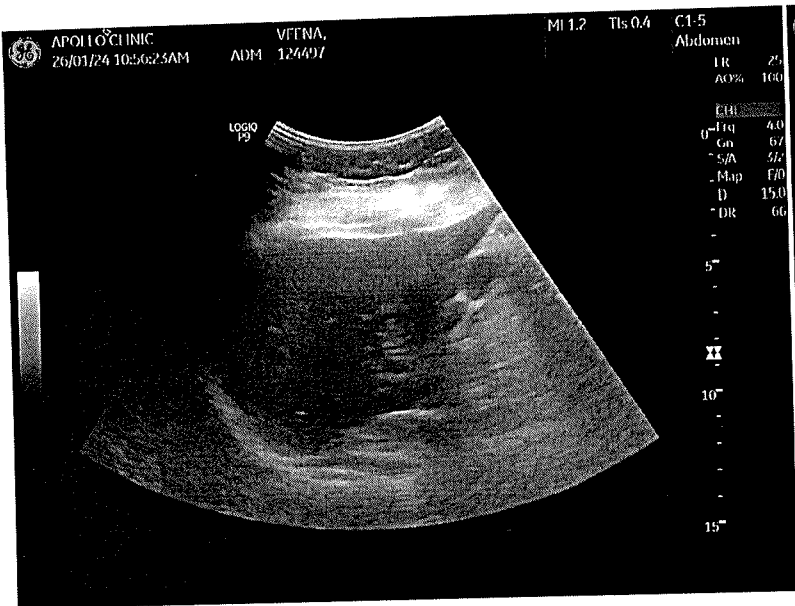

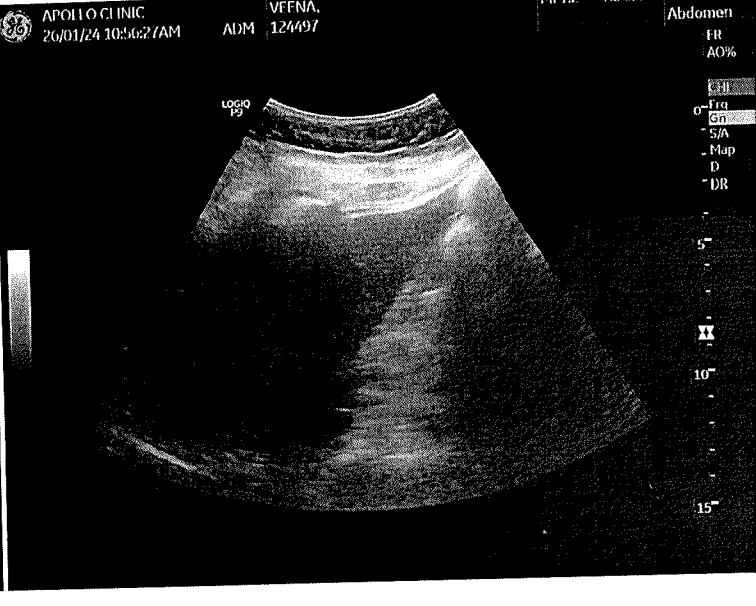

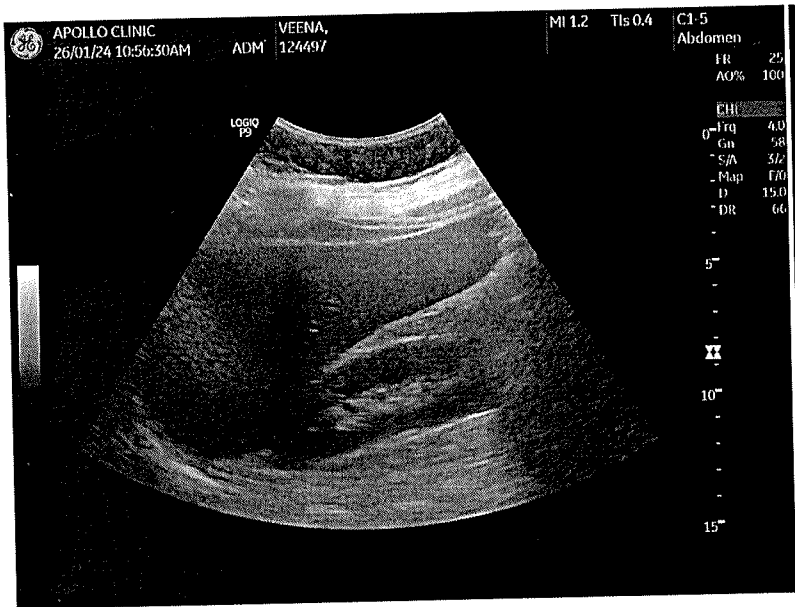

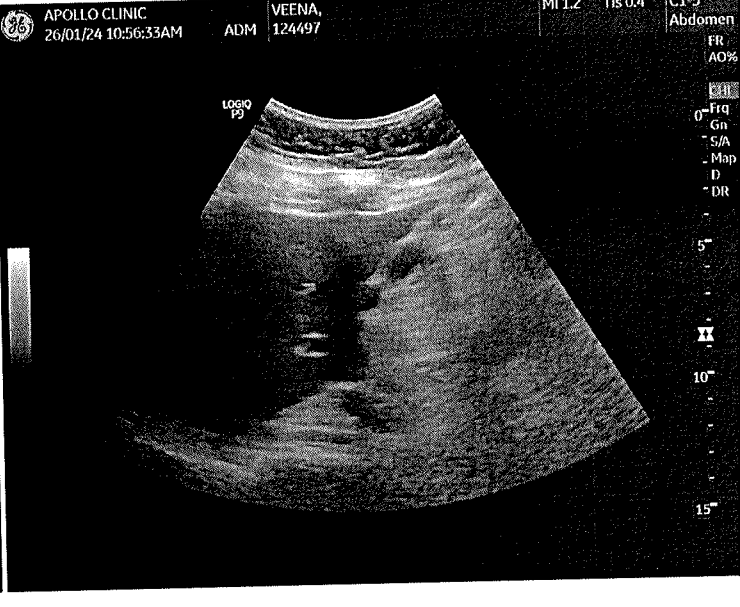

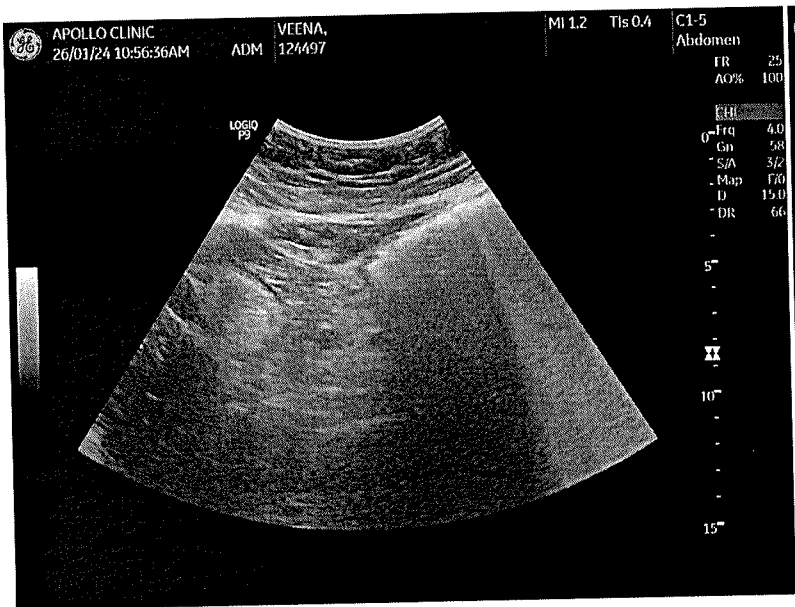

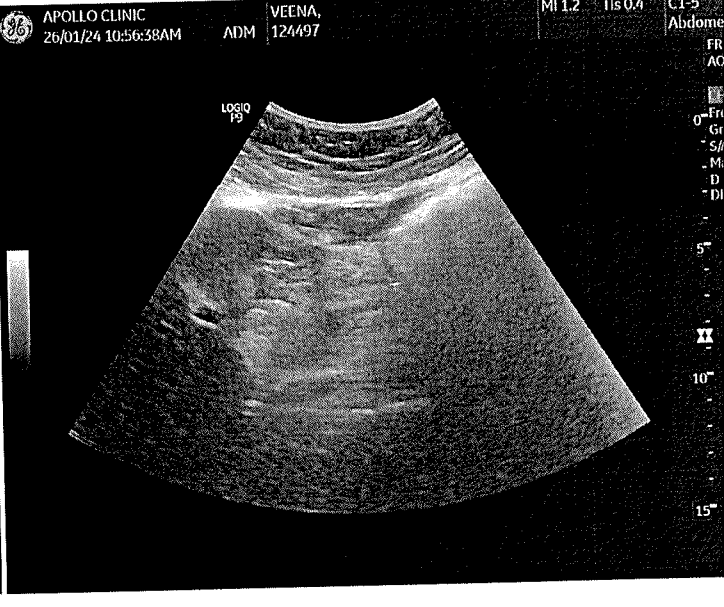

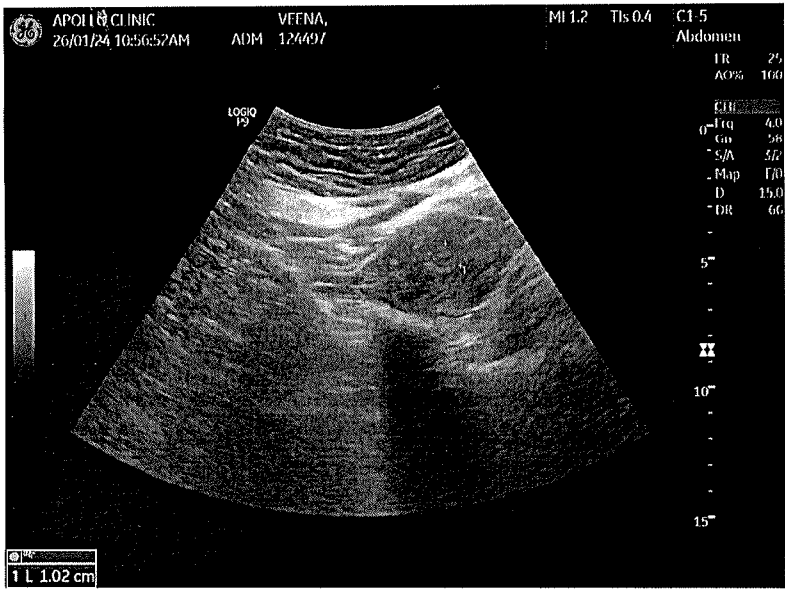

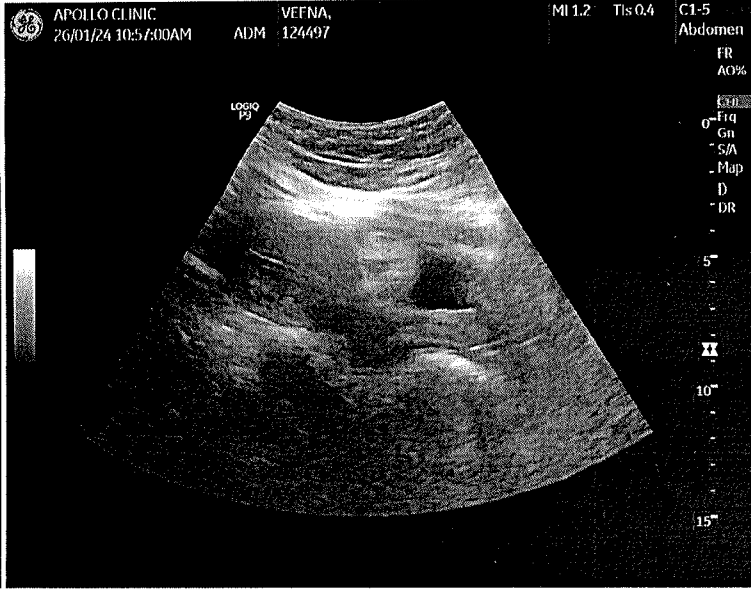

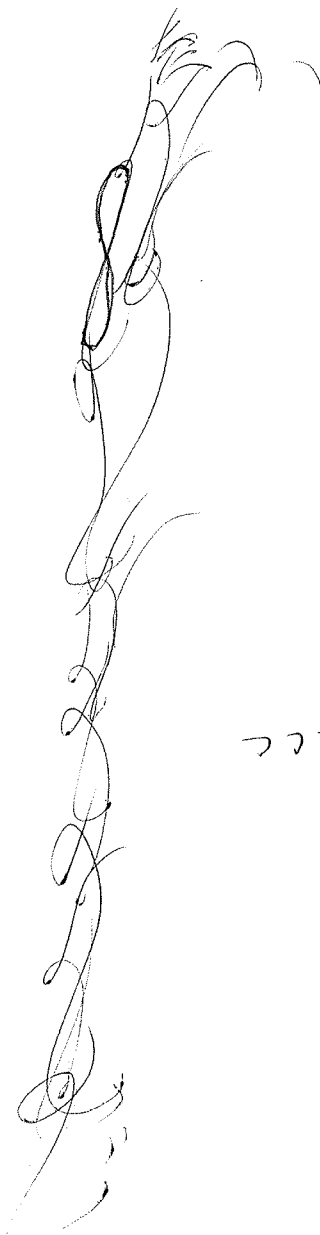

Ric 9.0x4.2
 L10 9.4x4.6
 Com st

R10 2.8 x 2.9 x 0.1 4.4cc
 L10 3.1 x 2.3 x 0.1 6cc
 R19 8.1 mm
 Uthm 5.4 x 3.8 x 2.3

2-D ECHO-CARDIOGRAPHY DOPPLER & COLOUR DOPPLER REPORT

NAME : MRS VEENA H S

DATE : 26/01/2024

AGE/SEX:38Y / F

REF ;ARCOFEMI

UHID:124497

*** MEASUREMENTS & FLOW VELOCITIES AS DEPICTED IN IMAGES OVERLEAF.

SUB OPTIMAL ECHO WINDOW

1. NORMAL VALVES.
2. NORMAL FLOW ACROSS ALL VALVES.
3. NO MR/ AR/ TR.
4. NORMAL GREAT VESSELS.
5. NORMAL SYSTEMIC VEINS & AT LEAST 3 PULMONARY VEINS SEEN DRAINING INTO LA.
6. NORMAL SIZED CHAMBERS.
7. NO REGIONAL WALL MOTION ABNORMALITIES.
8. INTACT SEPTAE (IVS & IAS).
9. GOOD LV & RV SYSTOLIC FUNCTION.LVEF 60%
10. PERICARDIUM : NORMAL
11. NO OBVIOUS VEGETATION / CLOTS.



DR. DAYANAND YALIGAR

Cardiologist

To correlate with clinical findings & other relevant investigations .

Apollo Health and Lifestyle Limited

(CIN - U85110TG2000PLC115819)

Regd. Office: 1-10-60/62, Ashoka Raghupathi Chambers, 5th Floor, Begumpet, Hyderabad, Telangana - 500 016.

Ph No: 040-4904 7777, Fax No: 4904 7744 | Email ID: enquiry@apollohl.com | www.apollohl.com

APOLLO CLINICS NETWORK KARNATAKA

Bangalore (Basavanagudi | Bellandur | Electronic City | Fraser Town | HSR Layout | Indira Nagar | JP Nagar | Kundalahalli | Koramangala | Sarjapur Road) **Mysore** (VV Mohalla)

Online appointments: www.apolloclinic.com

TO BOOK AN APPOINTMENT

 **1860 500 7788**



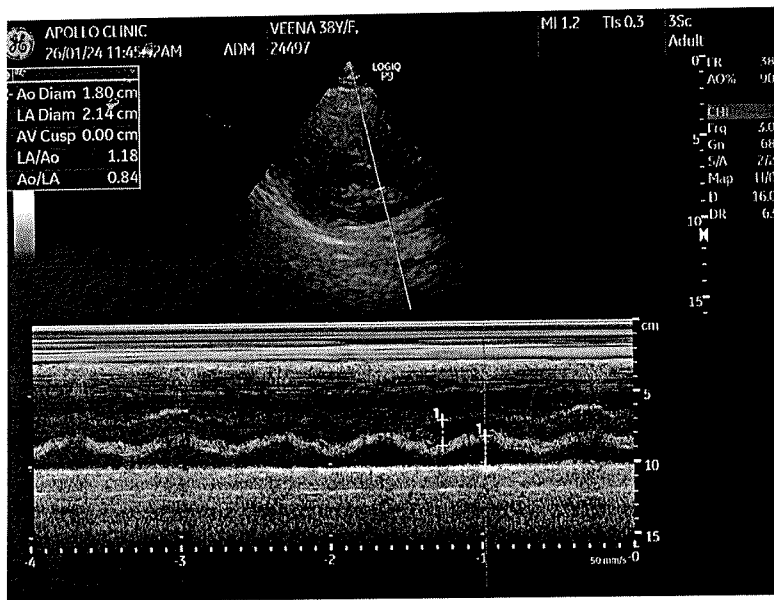

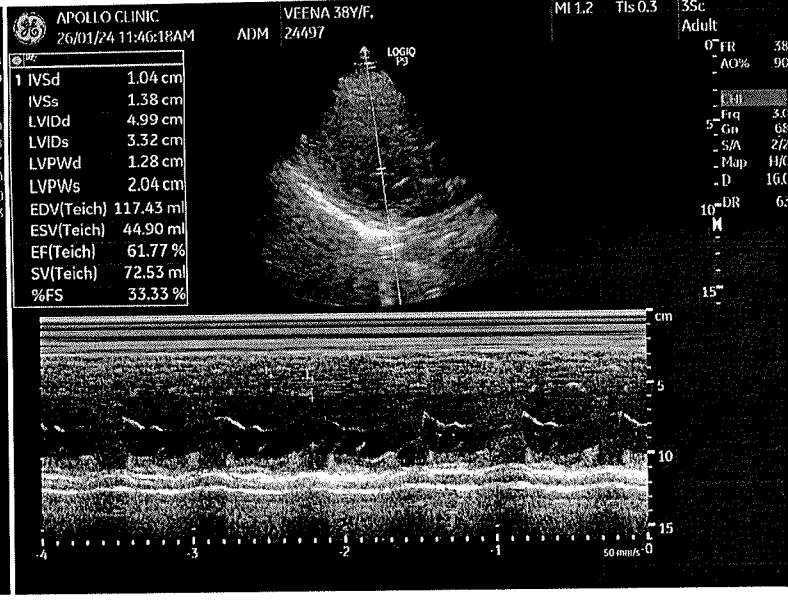

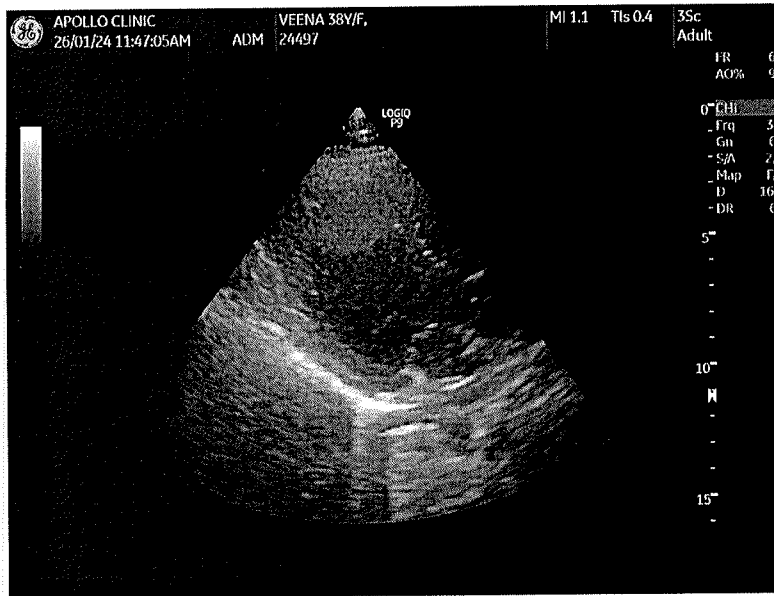

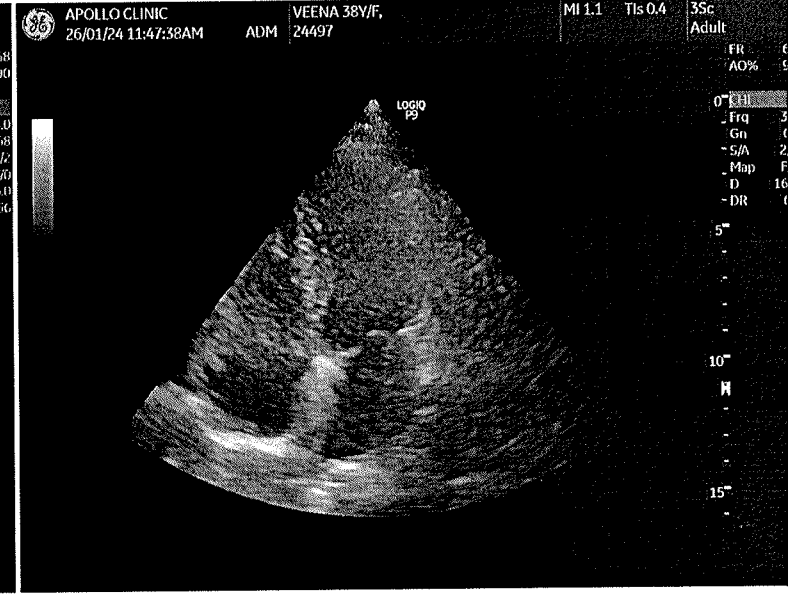

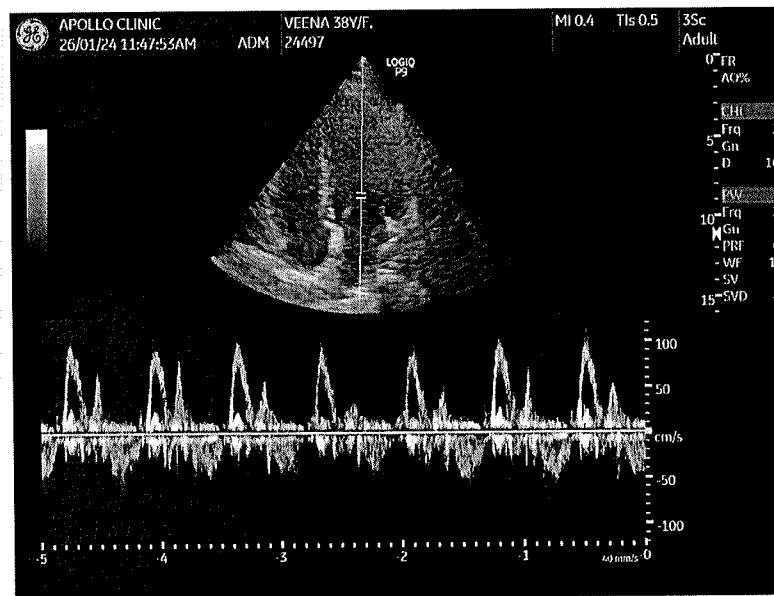

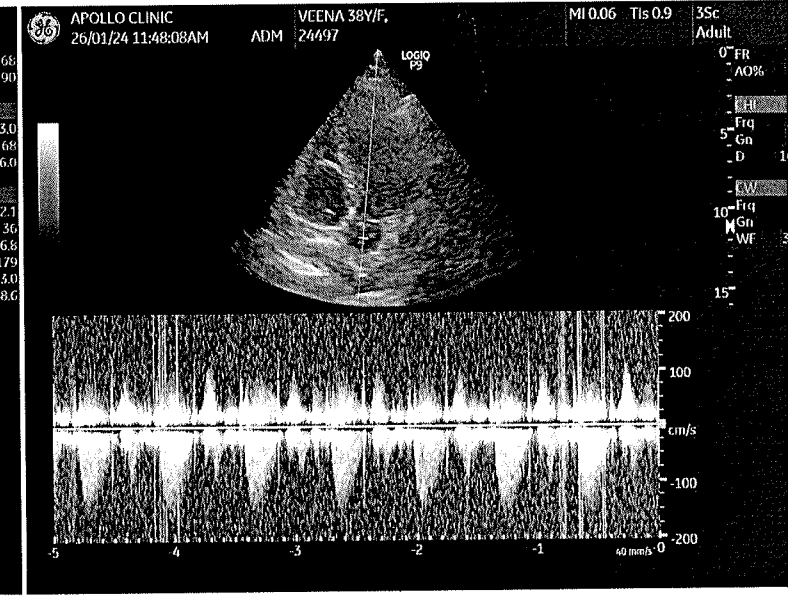

Patient Name	: Mrs. VEENA H S	Age	: 38 Y F
UHID	: CANN.0000124497	OP Visit No	: CELEOPV333752
Reported on	: 26-01-2024 16:28	Printed on	: 26-01-2024 16:29
Adm/Consult Doctor	:	Ref Doctor	: SELF

DEPARTMENT OF RADIOLOGY

X-RAY CHEST PA

Both lung fields and hila are normal .

No obvious active pleuro-parenchymal lesion seen .

Both costophrenic and cardiophrenic angles are clear .

Both diaphragms are normal in position and contour .

Thoracic wall and soft tissues appear normal.

CONCLUSION :

No obvious abnormality seen

Printed on:26-01-2024 16:28

---End of the Report---



Dr. VIGNESH K
MBBS, MD Radio-Diagnosis
Radiology

Apollo Health and Lifestyle Limited

(CIN - U85110TG2000PLC115819)

Regd. Office: 1-10-60/62, Ashoka Raghupathi Chambers, 5th Floor, Begumpet, Hyderabad, Telangana - 500 016.

Ph No: 040-4904 7777, Fax No: 4904 7744 | Email ID: enquiry@apollohl.com | www.apollohl.com

APOLLO CLINICS NETWORK KARNATAKA

Bangalore (Basavanagudi | Bellandur | Electronic City | Fraser Town | HSR Layout | Indira Nagar | JP Nagar | Kundalahalli | Koramangala | Sarjapur Road) **Mysore** (VV Mohalla)

Online appointments: www.apolloclinic.com

TO BOOK AN APPOINTMENT

 **1860 500 7788**

Personal Details

UHID: 00XHE1PU6S80V6A
PatientID: 124497
Name: Mrs Veena H S
Age: 38
Gender: Female
Mobile: 795779663

Pre-Existing Medical - Symptoms Conditions

Vitals

Measurements

HR: 86 BPM
PR: 122 ms
PD: 104 ms
QRS: 86 ms
QRS Axis: 45 deg
QT/QTc: 361/432 ms

Interpretation (Unconfirmed)
Normal Sinus Rhythm
Normal Axis

This trace is generated by Kardioscreen; Cloud-Connected, Formita, Digital, 6-12 Lead Scalable ECG Platform from IMEDRIX



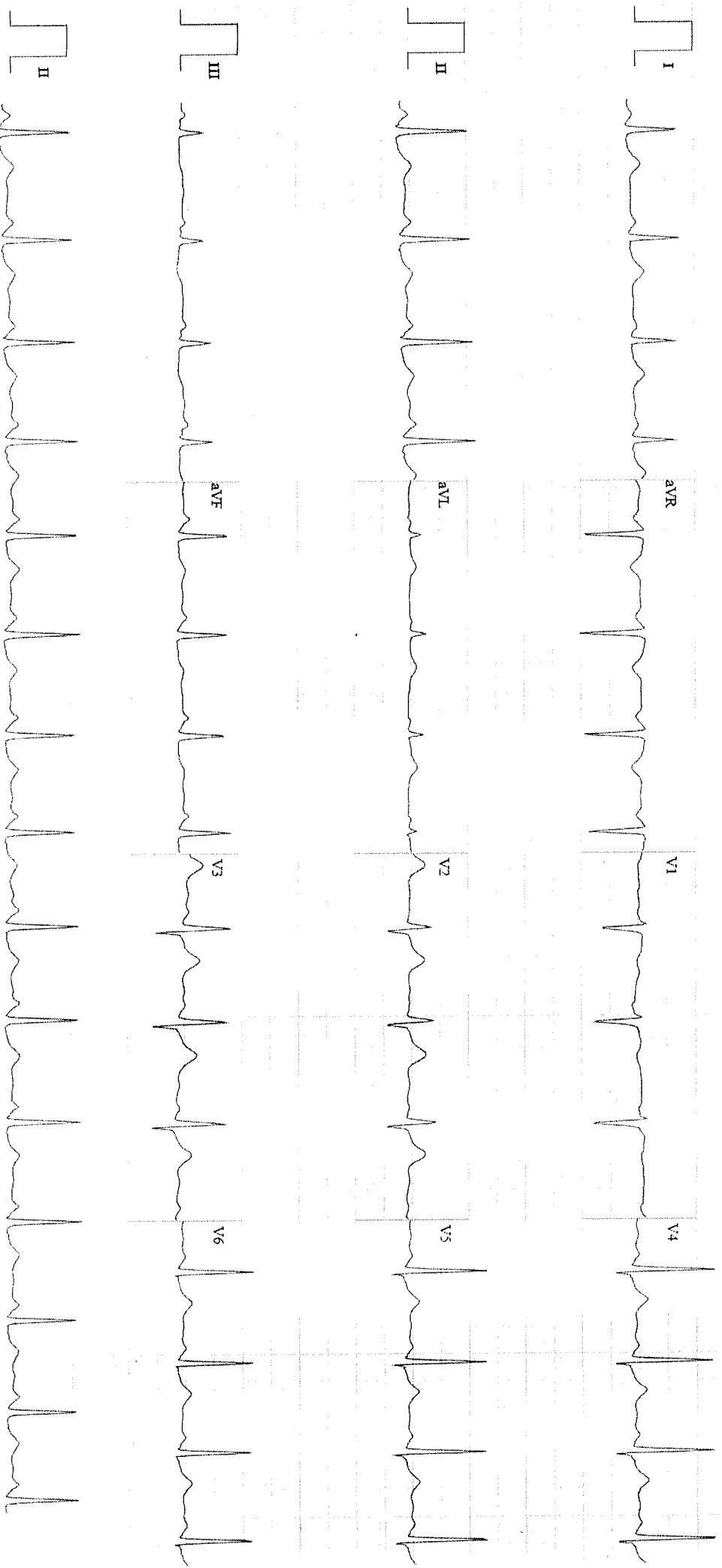

Speed: 25 mm/sec F: 0.05 - 40 Hz Limb: 10 mm/mV Chest: 10 mm/mV

Disclaimer: ECG plot for reference by qualified Medical Practitioner only





बैंक ऑफ बड़ोदा
Bank of Baroda

नाम : HARISHA D.K
Name

कर्मचारी कूट क्र : 171315
E.C. No.

जारीकर्ता प्राधिकारी
Issuing Authority

धारक के हस्ताक्षर
Signature of Holder



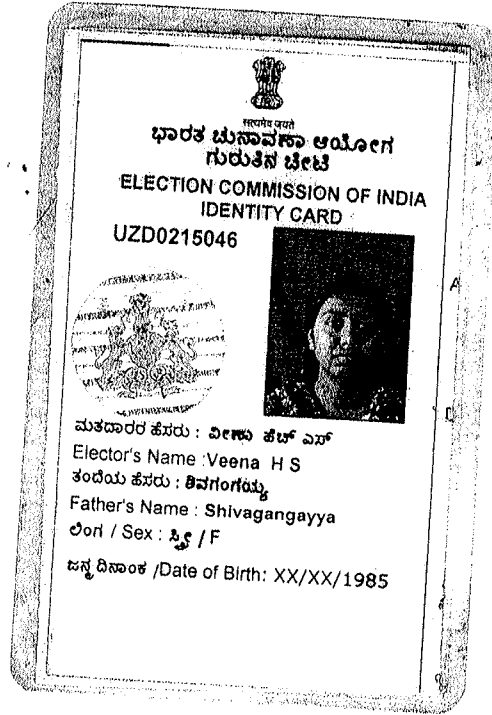

भारत चुनाव आयोग
ಭಾರತ ಚುನಾವಣಾ ಆಯೋಗ
गुरुतन धेड
ELECTION COMMISSION OF INDIA
IDENTITY CARD
UZD0215046



ಮತದಾರರ ಹೆಸರು : ವೀಣಾ ಹೆಚ್ ಎಸ್
Elector's Name : Veena H S
ಕಂದೆಯ ಹೆಸರು : ಶಿವಗಂಗಯ್ಯ
Father's Name : Shivagangayya
ಲಿಂಗ / Sex : ಸ್ತ್ರೀ / F
ಜನ್ಮ ದಿನಾಂಕ / Date of Birth: XX/XX/1985

Member Information		
Booked Member Name	Age	Gender
Veena h s	38 year	Female

Note - Please note to not pay any amount .

Instructions to undergo Health Check:

- Please ensure you are on complete fasting for 10-To-12-Hours prior to check.
- During fasting time do not take any kind of medication, alcohol, cigarettes, tobacco or any other liquids (except Water) in the morning.
- Bring urine sample in a container if possible (containers are available at the Health Check centre).
- Please bring all your medical prescriptions and previous health medical records with you.
- Kindly inform the health check reception in case if you have a history of diabetes and cardiac problems.

For Women:

- Pregnant Women or those suspecting are advised not to undergo any X-Ray test.
- It is advisable not to undergo any Health Check during menstrual cycle.

Request you to reach half an hour before the scheduled time.

In case of further assistance, Please reach out to Team Mediwheel.

Thanks,
Mediwheel Team

You have received this mail because your e-mail ID is registered with This is a system-generated e-mail Arcofemi Healthcare Limited, please don't reply to this message.

Please visit to our [Terms & Conditions](#) for more information. This email is recieved because you are register with us [Click here](#) to unsubscribe.

@ 2024 - 25, Arcofemi Healthcare Pvt Limited.(Mediwheel)