

**Patient Name :** TIKAMCHAND PRABHU DAYAL

**Age / Gender :** 39 years / Male

**Endo ID :** 178545

**Organization :** Goyal Diagnostics Profile

**Referral :** MEDIWHEEL



**Collected Date & Time :** Mar 23, 2024, 11:18 a.m.

**Reported Date & Time :** Mar 23, 2024, 12:43 p.m.

**Sample ID :**



240830035

Test Description	Value(s)	Unit(s)	Reference Range
<b>HAEMATOLOGY</b>			
Hemoglobin (HB)	11.7	gm/dl	13.5 - 18.0
Erythrocyte (RBC) Count	6.14	mil/cu.mm	4.7 - 6.0
Packed Cell Volume (PCV)	41.0	%	42 - 52
Mean Cell Volume (MCV)	66.8	FL	78 - 100
Mean Cell Haemoglobin (MCH)	19.0	Pg	27 - 31
Mean Corpuscular Hb Conc. (MCHC)	28.5	g/dl	32 - 36
Red Cell Distribution Width (RDW)	17.9	%	11.5 - 14.0
Total Leucocytes Count (WBC)	10930	Cell/cu.mm	4000 - 10000
Neutrophils	70	%	40 - 80
Lymphocytes	23	%	20 - 40
Monocytes	04	%	2 - 10
Eosinophils	03	%	1-6
Basophils	00	%	0-1
Mean Platelet Volume (MPV)	10.6	fL	7.2 - 11.7
PCT	0.32	%	0.2 - 0.5
Platelet Count	300	10 <sup>3</sup> /ul	150 - 450

\*\*END OF REPORT\*\*

**Dr. Kusum Heda**  
M.D.(Patho.)

**Dr. Nishi Prasad**  
M.D.(Patho.)

Consultant Radiologist & Sonologist

**Dr. Roopa Goyal**

MD (Radio-Diagnosis)



SHOP NO. 16-17, 1ST FLOOR SHOPPING CENTRE, OPP. JLN HOSPITAL, AJMER -305 001 PHONE : 2428948

**Patient Name :** TIKAMCHAND PRABHU DAYAL

**Age / Gender :** 39 years / Male

**Endo ID :** 178545

**Organization :** Goyal Diagnostics Profile

**Referral :** MEDIWHEEL



**Collected Date & Time :** Mar 23, 2024, 11:18 a.m.

**Reported Date & Time :** Mar 23, 2024, 01:03 p.m.

**Sample ID :**



Test Description	Value(s)	Unit(s)	Reference Range
------------------	----------	---------	-----------------

**HAEMATOLOGY**

ESR	10	mm	0 - 20
-----	----	----	--------

\*\*END OF REPORT\*\*

**Dr. Kusum Heda**  
M.D.(Patho.)

**Dr. Nishi Prasad**  
M.D.(Patho.)

**Patient Name :** TIKAMCHAND PRABHU DAYAL

**Age / Gender :** 39 years / Male

**Endo ID :** 178545

**Organization :** Goyal Diagnostics Profile

**Referral :** MEDIWHEEL



**Collected Date & Time :** Mar 23, 2024, 11:18 a.m.

**Reported Date & Time :** Mar 23, 2024, 12:54 p.m.

**Sample ID :**



240830035

Test Description	Value(s)	Unit(s)	Reference Range
------------------	----------	---------	-----------------

**CLINICAL PATHOLOGY**

**URINE ROUTINE**

**General Examination**

Colour	Yellow		Pale Yellow
Transparency (Appearance)	S.Turbid		Clear
Reaction (pH)	Acidic		Acidic / Alkaline
Specific gravity	1.015		1.005-1.030

**Chemical Examination**

Urine Protein (Albumin)	Trace		NIL
Urine Glucose (Sugar)	NIL		NIL

**Microscopic Examination**

Pus cells (WBCs)	1-2	/hpf	0-4
Epithelial cells	2-3	/hpf	0-5
Red blood cells	NIL	/hpf	NIL
Crystals	Absent		Absent
Cast	Absent		Absent
Amorphous deposits	Present		Absent
Bacteria	Absent		Absent
Yeast cells	Absent		Absent
Other	Absent		Absent

\*\*END OF REPORT\*\*

**Dr. Kusum Heda**  
M.D.(Patho.)

**Dr. Nishi Prasad**  
M.D.(Patho.)

Consultant Radiologist & Sonologist

**Dr. Roopa Goyal**

MD (Radio-Diagnosis)

**GOYAL**  
**DIAGNOSTICS**  
4-D ULTRASOUND • COLOUR DOPPLER

SHOP NO. 16-17, 1ST FLOOR SHOPPING CENTRE, OPP. JLN HOSPITAL, AJMER -305 001 PHONE : 2428948

**Patient Name :** TIKAMCHAND PRABHU DAYAL

**Age / Gender :** 39 years / Male

**Endo ID :** 178545

**Organization :** Goyal Diagnostics Profile

**Referral :** MEDIWHEEL

**Collected Date & Time :** Mar 23, 2024, 11:18 a.m.

**Reported Date & Time :** Mar 23, 2024, 12:26 p.m.

**Sample ID :**



Test Description	Value(s)	Unit(s)	Reference Range
------------------	----------	---------	-----------------

**HAEMATOLOGY**

BLOOD GROUP ABO AND RHTYPE

'B' POSITIVE

Method : Gel Technique & Tube Agglutination

Medical Remark :

The blood group done is forward blood group only. In case of any discrepancy kindly contact the lab

\*\*END OF REPORT\*\*

**Dr. Kusum Heda**  
M.D.(Patho.)

**Dr. Nishi Prasad**  
M.D.(Patho.)

**Patient Name :** TIKAMCHAND PRABHU DAYAL

**Age / Gender :** 39 years / Male

**Endo ID :** 178545

**Organization :** Goyal Diagnostics Profile

**Referral :** MEDIWHEEL



**Collected Date & Time :** Mar 23, 2024, 11:18 a.m.

**Reported Date & Time :** Mar 23, 2024, 12:43 p.m.

**Sample ID :**



240830035

Test Description	Value(s)	Unit(s)	Reference Range
<b>BIOCHEMISTRY</b>			
<b>LIPID PROFILE</b>			
Cholesterol Total Method : ENZYMETIC COLORIMETRIC METHOD CHOD - POD	154.0	mg/dL	130 -250
Triglycerides Method : ENZYMETIC COLORIMETRIC	98.0	mg/dL	60 -170
HDL Cholesterol Method : PHOSPHOTUNGSTIC ACID	48.0	mg/dL	Normal: 40-60 Major Risk for Heart: > 60
VLDL Cholesterol Method : Calculated	19.60	mg/dL	6 - 38
LDL Cholesterol Method : Calculated	86.40	mg/dL	Optimal < 100 Near / Above Optimal 100-129 Borderline High 130-159 High 160-189 Very High >or = 190
CHOL/HDL Ratio Method : Calculated	3.21		2.6-4.9
LDL/HDL Ratio Method : Calculated	1.80		0.5-3.4

\*\*END OF REPORT\*\*

**Dr. Kusum Heda**  
M.D.(Patho.)

**Dr. Nishi Prasad**  
M.D.(Patho.)

**Patient Name :** TIKAMCHAND PRABHU DAYAL

**Age / Gender :** 39 years / Male

**Endo ID :** 178545

**Organization :** Goyal Diagnostics Profile

**Referral :** MEDIWHEEL



**Collected Date & Time :** Mar 23, 2024, 11:18 a.m.

**Reported Date & Time :** Mar 23, 2024, 12:43 p.m.

**Sample ID :**



240830035

Test Description	Value(s)	Unit(s)	Reference Range
<b>BIOCHEMISTRY</b>			
<b>LIVER FUNCTION TEST</b>			
Bilirubin - Total	0.78	gm/dl	0.0 - 1.20
Bilirubin - Direct	0.14	mg/dL	0.00 - 0.30
Bilirubin - Indirect	0.64	mg/dL	0.1 - 1.0
Method : Calculated			
ASPARTATE AMINO TRANSFERASE (SGOT-AST)	22.4	U/L	5.0-40.0
Method : IFCC with Serum			
ALANINE AMINO TRANSFERASE (SGPT-ALT)	27.7	U/L	5.0 - 40.0
Method : IFCC with POD Serum			
Alkaline Phosphatase	162.3	U/L	<b>MALE &amp; FEMALE</b>
Method : IFCC with Serum			
4-19 YEAR: 54-369 U/L			
20-59 YEAR: 42-98 U/L			
>60 YEAR: 53-141 U/L			
Total Protein	7.15	g/dL	6.00 - 8.00
Method : Biuret, with Serum			
Albumin	4.67	g/dL	3.40 - 5.50
Method : Tech; BCG with Serum			
Globulin	2.48	g/dL	1.5 - 3.5
Method : Calculated			
A/G Ratio	1.88		1.5 - 2.5
Method : Calculated			

\*\*END OF REPORT\*\*

**Dr. Kusum Heda**  
M.D.(Patho.)

**Dr. Nishi Prasad**  
M.D.(Patho.)

**Patient Name :** TIKAMCHAND PRABHU DAYAL

**Age / Gender :** 39 years / Male

**Endo ID :** 178545

**Organization :** Goyal Diagnostics Profile

**Referral :** MEDIWHEEL



**Collected Date & Time :** Mar 23, 2024, 11:18 a.m.

**Reported Date & Time :** Mar 23, 2024, 12:23 p.m.

**Sample ID :**



240830035

Test Description	Value(s)	Unit(s)	Reference Range
------------------	----------	---------	-----------------

**HAEMATOLOGY**

**HbA1c (GLYCOSYLATED HEMOGLOBIN)**

5.2

%

> 8% Action Suggested

**BLOOD**

7 - 8 % Good Control

**Method : Nephelometry Methodology**

6 - 7 % Near Normal Glycemia

< 6% Normal level

**Instrument: Mispa i2**

**Clinical Information:**

Glycated hemoglobin measurement is not appropriate where there has been a change in diet or treatment within 6 weeks. Hence, people with recent blood loss, hemolytic anemia, or genetic differences in the hemoglobin molecule (hemoglobinopathy and Hb variants viz: HbS, HbC, HbE, HbD, elevated HbF, as well as those that have donated blood recently, are not suitable for this test. Conditions associated with false increased HbA1C values: HbF, Uremia, Lead Poisoning, Hypertriglyceridemia, Alcoholism, Opiate addiction, Iron deficiency state, Postsplenectomy, Hyperbilirubinemia, Chronic aspirin therapy. Conditions associated with false low HbA1C values: HbS, HbC, Hemolytic anemia, Pregnancy, Acute or chronic blood loss

**AVERAGE BLOOD GLUCOSE**

102.54

90 - 120 Very Good Control

121 - 150 Adequate Control

151 - 180 Sub-optimal Control

181 - 210 Poor Control

> 211 Very Poor Control

\*\*END OF REPORT\*\*

**Dr. Kusum Heda**  
M.D.(Patho.)

**Dr. Nishi Prasad**  
M.D.(Patho.)

**Patient Name :** TIKAMCHAND PRABHU DAYAL

**Age / Gender :** 39 years / Male

**Endo ID :** 178545

**Organization :** Goyal Diagnostics Profile

**Referral :** MEDIWHEEL



**Collected Date & Time :** Mar 23, 2024, 11:18 a.m.

**Reported Date & Time :** Mar 23, 2024, 12:33 p.m.

**Sample ID :**



240830035

Test Description	Value(s)	Unit(s)	Reference Range
<b>IMMUNOLOGY</b>			
T3-Triiodothyronine Method : CHEMILUMINOSCECE	1.46	ng/mL	0.60-1.81
T4-Thyroxine Method : CHEMILUMINOSCECE	10.0	ug/dL	4.5 - 10.9
TSH -ULTRA SENSITIVE Method : CHEMILUMINOSCECE	3.92	uIU/mL	0.35 - 5.50

**Interpretation:**

TSH measurement is useful in screening and diagnosis for euthyroidism, hyperthyroidism and hypothyroidism. TSH levels may be affected by acute illness and drugs like doapmine and glucocorticoids. Low or undetectable TSH is suggestive of graves disease TSH between 5.5 to 15.0 with normal T3 T4 indicates impaired thyroid hormone or subclinical hypothyroidism or normal T3 T4 with slightly low TSH suggests subclinical Hyperthyroidism. TSH suppression does not reflect severity of hyperthyroidism therefore , measurement of FT3 FT4 is important. FreeT3 is first hormone to increase in early Hyperthyroidism. Only TSH level can prove to be misleading in patients on treatment. Therefore FreeT3 , FreeT4 along with TSH should be checked.

\*\*END OF REPORT\*\*

**Dr. Kusum Heda**  
M.D.(Patho.)

**Dr. Nishi Prasad**  
M.D.(Patho.)



Consultant Radiologist & Sonologist

**Dr. Roopa Goyal**

MD (Radio-Diagnosis)

SHOP NO. 16-17, 1ST FLOOR SHOPPING CENTRE, OPP. JLN HOSPITAL, AJMER -305 001 PHONE : 2428948

**Patient Name :** TIKAMCHAND PRABHU DAYAL

**Age / Gender :** 39 years / Male

**Endo ID :** 178545

**Organization :** Goyal Diagnostics Profile

**Referral :** MEDIWHEEL

**Collected Date & Time :** Mar 23, 2024, 11:18 a.m.

**Reported Date & Time :** Mar 23, 2024, 12:43 p.m.

**Sample ID :**



Test Description	Value(s)	Unit(s)	Reference Range
------------------	----------	---------	-----------------

**BIOCHEMISTRY**

**Urea** 33.1 mg/dL 10.0 - 40.0

Method : Uricase

**CREATININE** 1.04 mg/dL 0.60 - 1.40

Method : Serum, Jaffe

\*\*END OF REPORT\*\*

**Dr. Kusum Heda**  
M.D.(Patho.)

**Dr. Nishi Prasad**  
M.D.(Patho.)

Consultant Radiologist & Sonologist

**Dr. Roopa Goyal**

MD (Radio-Diagnosis)

**GOYAL**  
**DIAGNOSTICS**  
4-D ULTRASOUND • COLOUR DOPPLER

SHOP NO. 16-17, 1ST FLOOR SHOPPING CENTRE, OPP. JLN HOSPITAL, AJMER -305 001 PHONE : 2428948

**Patient Name :** TIKAMCHAND PRABHU DAYAL

**Age / Gender :** 39 years / Male

**Endo ID :** 178545

**Organization :** Goyal Diagnostics Profile

**Referral :** MEDIWHEEL



**Collected Date & Time :** Mar 23, 2024, 11:18 a.m.

**Reported Date & Time :** Mar 23, 2024, 12:43 p.m.

**Sample ID :**



240830035

Test Description	Value(s)	Unit(s)	Reference Range
------------------	----------	---------	-----------------

**BIOCHEMISTRY**

**Uric Acid**

4.3

mg/dL

3.5-7.0

Method : Uricase, Colorimetric

\*\*END OF REPORT\*\*

**Dr. Kusum Heda**  
M.D.(Patho.)

**Dr. Nishi Prasad**  
M.D.(Patho.)

Consultant Radiologist & Sonologist

**Dr. Roopa Goyal**

MD (Radio-Diagnosis)

**GOYAL**  
**DIAGNOSTICS**  
4-D ULTRASOUND • COLOUR DOPPLER

SHOP NO. 16-17, 1ST FLOOR SHOPPING CENTRE, OPP. JLN HOSPITAL, AJMER -305 001 PHONE : 2428948

**Patient Name :** TIKAMCHAND PRABHU DAYAL

**Age / Gender :** 39 years / Male

**Endo ID :** 178545

**Organization :** Goyal Diagnostics Profile

**Referral :** MEDIWHEEL

**Collected Date & Time :** Mar 23, 2024, 11:18 a.m.

**Reported Date & Time :** Mar 23, 2024, 12:44 p.m.

**Sample ID :**



Test Description	Value(s)	Unit(s)	Reference Range
------------------	----------	---------	-----------------

**BIOCHEMISTRY**

Calcium	9.9	mg/dL	8.50 - 10.20
---------	-----	-------	--------------

Method : Arsenazo III

\*\*END OF REPORT\*\*

**Dr. Kusum Heda**  
M.D.(Patho.)

**Dr. Nishi Prasad**  
M.D.(Patho.)

Consultant Radiologist & Sonologist

**Dr. Roopa Goyal**

MD (Radio-Diagnosis)

**GOYAL**  
**DIAGNOSTICS**  
4-D ULTRASOUND • COLOUR DOPPLER

SHOP NO. 16-17, 1ST FLOOR SHOPPING CENTRE, OPP. JLN HOSPITAL, AJMER -305 001 PHONE : 2428948

**Patient Name :** TIKAMCHAND PRABHU DAYAL

**Age / Gender :** 39 years / Male

**Endo ID :** 178545

**Organization :** Goyal Diagnostics Profile

**Referral :** MEDIWHEEL



**Collected Date & Time :** Mar 23, 2024, 11:18 a.m.

**Reported Date & Time :** Mar 23, 2024, 12:43 p.m.

**Sample ID :**



240830035

Test Description	Value(s)	Unit(s)	Reference Range
------------------	----------	---------	-----------------

**BIOCHEMISTRY**

Glucose fasting	101.7	mg/dL	70.0-110.0
-----------------	-------	-------	------------

Method : Fluoride Plasma-F, Hexokinase

\*\*END OF REPORT\*\*

**Dr. Kusum Heda**  
M.D.(Patho.)

**Dr. Nishi Prasad**  
M.D.(Patho.)

Consultant Radiologist & Sonologist

**Dr. Roopa Goyal**

MD (Radio-Diagnosis)

**GOYAL**  
**DIAGNOSTICS**  
4-D ULTRASOUND • COLOUR DOPPLER

SHOP NO. 16-17, 1ST FLOOR SHOPPING CENTRE, OPP. JLN HOSPITAL, AJMER -305 001 PHONE : 2428948

**Patient Name :** TIKAMCHAND PRABHU DAYAL

**Age / Gender :** 39 years / Male

**Endo ID :** 178545

**Organization :** Goyal Diagnostics Profile

**Referral :** MEDIWHEEL



**Collected Date & Time :** Mar 23, 2024, 02:00 p.m.

**Reported Date & Time :** Mar 23, 2024, 02:27 p.m.

**Sample ID :**



240830099

Test Description	Value(s)	Unit(s)	Reference Range
------------------	----------	---------	-----------------

**BIOCHEMISTRY**

Blood Glucose-Post Prandial

122.6

mg/dL



70 - 140


Method : Hexokinase

\*\*END OF REPORT\*\*


**Dr. Kusum Heda**  
M.D.(Patho.)

**Dr. Nishi Prasad**  
M.D.(Patho.)





टीकम चंद उदय  
 Tikam Chand Udai  
 जन्म तिथि / DOB : 24/09/1984  
 पुरुष / Male



**3883 1563 8262**

मेरा आधार, मेरी पहचान

Dr. ROOPA GOYAL (M.B.B.S., M.D.)  
 Consultant Radiologist & Sonologist  
 RMC No. -004507/15600







राष्ट्रीय विशिष्ट पहचान प्राधिकरण  
 Unique Identification Authority of India

पता: आत्मज. प्रभु दयाल उदय, बी-17-ई, राधा  
 विहार कॉलोनी, हरीभाऊ उपाध्याय नगर(मुख्य),  
 वार्ड नं 1, अजमेर, अजमेर, राजस्थान, 305001  
 Address: S/O: Prabhu Dayal Udai, B-17-E,  
 Radha vihar colony, haribhau upadhyay  
 nagar(main), ward no 1, Ajmer, Ajmer,  
 Rajasthan, 305001



**3883 1563 8262**

 1947
  help@uidai.gov.in
  www.uidai.gov.in

*Consultant Radiologist & Sonologist*

**Dr. Roopa Goyal**

MD (Radio-Diagnosis)

**GOYAL**  
**DIAGNOSTICS**  
4-D ULTRASOUND + COLOUR DOPPLER

SHOP NO. 16-17, 1ST FLOOR SHOPPING CENTRE, OPP. JLN HOSPITAL, AJMER -305 001 PHONE : 2428948

NAME :- Tikhram Chand Udai      AGE :- 39 Yrs      Date:- 23-Mar-24

REF BY :- Medhishheel

**SKIAGRAM CHEST PA VIEW**

**BOTH CP ANGLES ARE CLEAR**

**CARDIAC SIZE IS WITHIN NORMAL LIMITS**

**LUNG FIELDS ARE CLEAR**

**NAD IN HEART AND Lungs**

Dr. ROOPA GOYAL (M.B.B.S., M.D.)  
Consultant Radiologist & Sonologist  
RMC No. 1004507115800





Patient Name: Mr. TIKAM CHAND UDAL 39M

March 23, 2024

Time 09:09:48

PR Interval: 0.14 sec

PR Interval: 0.73 sec

HR

22 bpm

BP 0/0 mmHg

P-QRS-T Axis (30)-(13)-(32) deg

QRS Duration: 0.072 Sec



INTERPRETATION

Sinus Rhythm, PR is normal, Normal QRS Width, Normal QT interval, QRS Axis is normal.

Normal ECG

Dr. ROOPA GOYAL (M.B.B.S., M.D.)

Consultant Radiologist & Sonologist

RMC No - 304507/15600

DR  
MD

Consultant Radiologist & Sonologist

**Dr. Roopa Goyal**

MD (Radio-Diagnosis)

**GOYAL**  
**DIAGNOSTICS**  
4-D ULTRASOUND \* COLOUR DOPPLER

SHOP NO. 16-17, 1ST FLOOR SHOPPING CENTRE, OPP. JLN HOSPITAL, AJMER -305 001 PHONE : 2428948

**USG ABDOMEN-PELVIS**

NAME - Mr Tikam Chand Udai

AGE-- 39 Yrs

Date --23-Mar-24

REF BY - Mediwheel

**LIVER :** is enlarged and bright 15.3 cm and shows homogeneous echotexture. No evidence of intrahepatic biliary radicles dilatation / focal space occupying lesion. The portal vein and common bile duct show normal caliber.

**GALL BLADDER :** distended and shows smooth walls. Wall thickness appears normal. No evidence of sludge/ calculus . No evidence of pericholecystic collection.

**SPLEEN:** normal in size and shows normal echopattern.

**PANCREAS:** Normal in size , shape and position. Parenchyma is homogenous.

**RT. KIDNEY-** Normal in size, shape and position . Measures :-- 10.5 x 4.6cm  
Cortex is homogeneous. Corticomedullary differentiation is maintained  
pelvicalyceal system is not dilated.  
No evidence of any calculus is Seen

**LT. KIDNEY-** Normal in size, shape and position. Measures :-- 9.6 x 4.8cm  
Cortex is homogeneous. Corticomedullary differentiation is maintained.  
pelvicalyceal system is not dilated.  
No evidence of any calculus is Seen

**URINARY BLADDER :** is distended with smooth walls .  
No evidence of diverticulum or calculus is Seen

**PROSTATE:** is enlarged in size 20.0 gms and shows normal homogeneous echotexture

**IMPRESSION:-**

Enlarged fatty liver

Enlarged Prostate.

Rest of the abdominal organs are within normal limits.

(Adv- clinical correlation , further evaluation)

Please note :- This is professional opinion only and not the final diagnosis as science of radiology is based on interpretation of various shadows produced by both normal and abnormal structures . Dissimilar diverse diseases may produce similar shadows and vice versa , hence no us finding is path genomic . All findings are only S/O , hence advise These findings are observations at the time of study . Findings can change any time in case of any disparity between clinical end sonography, X ray findings. Please send patient again for review free of Cost This report is not valid for medico-legal purpose subject to Ajmer and jurisdiction only .

Dr. ROOPA GOYAL (M.B.B.S., M.D.)  
Consultant Radiologist & Sonologist  
RMC No. -004567/15600



  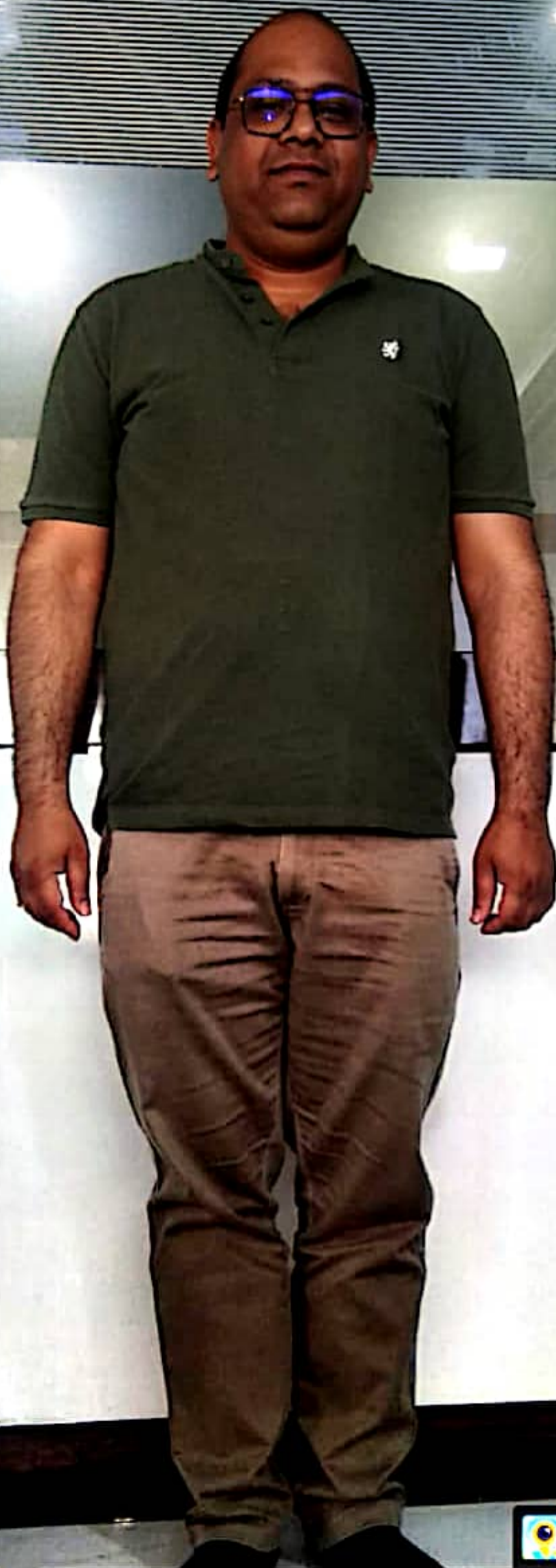 **GPS Map Camera**



**Ajmer, Rajasthan, India**

**8, Kala Bagh Gall, near Bajranggarh Chauraha, Kala Bagh,  
Ajmer, Rajasthan 305001, India**

**Lat 26.46986°**

**Long 74.633999°**

**23/03/24 01:25 PM GMT +05:30**