

Place Label Here
 Pt. Name : _____
 UMR : _____
 Age : _____ Sex : _____
 IP : _____
 If label not available, write Pt. Name, IP No., Sex, Date, Name of Treating Physician

OPD Nursing Assessment - Adult

Name: Shubham Kuvande Date of Birth : _____ Age/Sex: 26/m UMR No.: 22617

Assessment :

Height: 162 cms Weight: 74.9 kg. BMI: _____ Respiration: _____ /min Pulse H/R: 94 /min
 BP: 143/82 mmHG Temperature : _____ °F/°C SpO2 96 % BSL _____

Chief Complaints :

Health check up

Tick Appropriate :

Interpreter Needed

Yes No

Nutritional Status: Weight Loss/Gain in Last 3 Months

Yes No

If Weight Loss / Gain-Dietary Referral

Yes No

Psychological Assessment Agitated Anxious

Yes No Normal

(If Agitated, Inform Physician)

Irritable

Any Allergies Known Including Drugs : NO

Past History: Any Surgeries Explain : NO

Any Other illness: Explain : NO

Pain Score: Numerical Scales (1-10) _____ Location _____ Characteristics _____

Need to be seen immediately by the Doctor Yes No

Fall risk: Age 65Yrs. _____ Tremors _____ High Grade Fever _____ H/O Fall in last 3 months _____

Cardiac Medicines _____ Seizure Medications _____ Fall Prevention Education Done _____

Name of Nurse	ID No. of Nurse	Signature of Nurse	Date & Time
<u>Sushma</u>	<u>029987</u>	<u>A. Kuvande</u>	<u>10/5/24</u>



DEPARTMENT OF LABORATORY

Patient Name : Mr. SHUBHAM PANKAJ KARVANDE **Age / Gender** : 26 Y(s)/Male
Bill No/ UMR No : PUBC22679/PUU22617 **Referred By** : Dr. GENERAL MEDICINE CONSUL
Received Dt : 10-May-24 01:10 pm **Report Date** : 10-May-24 02:53 pm

FINAL REPORT

<u>Parameters</u>	<u>Specimen</u>	<u>Result</u>	<u>Biological Reference Intervals</u>
CUE (COMPLETE URINE EXAMINATION)			
<u>GENERAL EXAMINATION</u>			
VOLUME	Urine	25	10 ml to 25 ml
COLOUR		PALE YELLOW	PALE YELLOW
APPEARANCE		CLEAR	CLEAR
SPECIFIC GRAVITY		1.015	1.010 - 1.030
PH		7.5	4.5 - 8.0
<u>CHEMICAL EXAMINATION</u>			
PROTEIN	Urine	ABSENT	ABSENT
GLUCOSE		ABSENT	ABSENT
BLOOD		ABSENT	ABSENT
LEUCOCYTES		NEGATIVE	NEGATIVE
UROBILINOGEN		NORMAL	NORMAL
KETONE		ABSENT	ABSENT
BILIRUBIN		NEGATIVE	NEGATIVE
NITRITE		NEGATIVE	NEGATIVE
<u>MICROSCOPIC EXAMINATION</u>			
PUS CELLS	Urine	0-1	0 - 5 /hpf
RBC		NIL	0 - 2 /hpf
EPITHELIAL CELLS		0-1	0 - 5 /hpf
CRYSTALS		NIL	ABSENT
CASTS		ABSENT	ABSENT
OTHERS		ABSENT	ABSENT

*** End Of Report ***





DEPARTMENT OF LABORATORY

Patient Name : Mr. SHUBHAM PANKAJ KARVANDE	Age / Gender : 26 Y(s)/Male
Bill No/ UMR No : PUBC22679/PUU22617	Referred By : Dr. GENERAL MEDICINE CONSUL
Received Dt : 10-May-24 01:10 pm	Report Date : 10-May-24 02:02 pm

FINAL REPORT

<u>Parameter</u>	<u>Specimen</u>	<u>Result Values</u>	<u>Biological Reference</u>	<u>Method</u>
COMPLETE BLOOD COUNT				
COMPLETE BLOOD COUNT				
HAEMOGLOBIN	EDTA Blood	14.6	13.2 - 17.3 g/dL	Spectrophotometry
WHITE BLOOD CELLS (WBC)		7,070	4000 - 11000 Cells/cumm	Impedance, optical Absorbance, DHSS
PLATELET COUNT		300000	150000 - 450000 /cumm	Impedance
RED BLOOD CELLS		4.76	4.5 - 6 milli/cumm	Impedance
HEMATOCRIT/HCT (PCV)		42.1	40 - 50 %	Analogical integration
MCV		88.4	82 - 95 fl	Calculated
MCH		30.8	27 - 32 pg	Calculated
MCHC		34.8	32 - 36 g/dL	Calculated
RDW(cv)		10.3	11.5 - 14.0 %	Calculated
MPV		8.8	6 - 9.5 fl	Calculated
DIFFERENTIAL COUNT				
NEUTROPHILS	EDTA Blood	54.1	50 - 75 %	DHSS/Microscopy
LYMPHOCYTES		29.1	20 - 40 %	DHSS/Microscopy
EOSINOPHILS		7.5	00 - 06 %	DHSS/Microscopy
MONOCYTES		8.7	00 - 10 %	DHSS/Microscopy
BASOPHILS		0.6	00 - 01 %	DHSS/Microscopy
PERIPHERAL SMEAR EXAMINATION				
RBC morphology	EDTA Blood	Normocytic Normochromic		
WBC morphology		Mild Eosinophilia		
PLATELETS		Adequate On Smear		
BLOOD GROUPING AND RH				
BLOOD GROUP	Blood	" A "		SLIDE AGGLUTINATION
RH TYPE		NEGATIVE		
NOTE		Kindly confirm RH type with Du test.		
ESR		5	0 - 15 mm/1st hour	WESTERGREN'S METHOD

*** End Of Report ***





DEPARTMENT OF LABORATORY

Patient Name : Mr. SHUBHAM PANKAJ KARVANDE
Age / Gender : 26 Y(s)/Male
Bill No/ UMR No : PUBC22679/PUU22617
Referred By : Dr. GENERAL MEDICINE CONSUL
Received Dt : 10-May-24 01:11 pm
Report Date : 10-May-24 03:47 pm

Parameters Specimen Result Biological Reference In Method





DEPARTMENT OF LABORATORY

Patient Name : Mr. SHUBHAM PANKAJ KARVANDE
Age / Gender : 26 Y(s)/Male
Bill No/ UMR No : PUBC22679/PUU22617
Referred By : Dr. GENERAL MEDICINE CONSUL
Received Dt : 10-May-24 01:11 pm
Report Date : 10-May-24 02:53 pm

FINAL REPORT

<u>Parameters</u>	<u>Specimen</u>	<u>Result</u>	<u>Biological Reference Intervals</u>	<u>Method</u>
FBS (FASTING BLOOD SUGAR)				
FASTING BLOOD GLUCOSE		98.6	Normal Range : 70 - 99 mg/dL Impaired Glucose tolerance : 100 - 125 mg/dL Diabetes Mellitus : - > 126 mg/dL	Hexokinase
PPBS (POST PRANDIAL BLOOD SUGAR)				
PPBS (POST PRANDIAL BLOOD SUGAR)		115.7	Normal range : < 140 mg/dL Impaired glucose tolerance : <= 199 mg/dL Diabetes Mellitus : >= 200 mg/dL	Hexokinase
SERUM CREATININE				
SGPT (ALT)		0.89	0.8 - 1.3 mg/dL	Jaffe
SERUM BILIRUBIN TOTAL		25.0	<= 41 U/L	Enzymatic
DIRECT BILIRUBIN		0.55	0.1 - 1.2 mg/dL	Colorimetric Diazo Method
INDIRECT BILIRUBIN		0.23	<= 0.20 mg/dL	Method: Diazo Method
		0.32	<= 1.0 mg/dL	
BUN(BLOOD UREA NITROGEN)				
BUN (Blood Urea Nitrogen.)		8.9	7.0 - 21.0 mg/dL	Calculatead

*** End Of Report ***

Lab Incharge


Dr. PAWAR PRIYA VASANTRAO, MBBS, DNB
CONSULTANT PATHOLOGIST

Test results related only to the item tested.
 No part of the report can be reproduced without written permission of the laboratory.

System Name : m



Date:- 10/05/24.

Name:- Mr. Shubham Karvande

Age/Sex:- 26/M

S/B: Ophthalmologist: Dr. Kirti Mane.

Eye	UCVA	PGVA	Pinhole 6/6	NEAR	COLOR VISION
Right	6/24	6/6 (1.75 sph + 2.25 cyl x 180°)			
Left	6/24	6/6 (1.00 sph + 2.25 cyl x 180°)		> N ₆ E out glasses.	> WNL (16/16)

Other findings:-

Squint

Nystagmus

Night blindness:-

} no.

Impression:-

Eye exam is within normal limit.

for desired fitness for work.

Kirti
Dr. Kirti Mane
MBBS, DOMS, MMC
Reg. No. : 2005/05/2708



Patient ID:	PUU22617	Patient Name:	SHUBHAM KARVANDE
Age:	26 Years	Sex:	M
Accession Number:	100520240000021 AK	Modality:	DX
Referring Physician:	HC	Study:	CHEST
Study Date:	10-May-2024		

X RAY CHEST PA VIEW

FINDINGS : Chest PA view with no comparison study shows.

The visualized lung fields are clear.

No obvious consolidation is seen.

There is no pleural effusion or pneumothorax seen.

No pneumoperitoneum is seen.

The cardiac silhouette appears within normal limits.

The diaphragmatic shadow and mediastinal structures are within normal limits.

Visualized osseous structures demonstrate no obvious abnormality.

IMPRESSION :

No radiographically evident acute cardiopulmonary process in the present study.

Dr. Sunita Shewale (MBBS, DMRE)
Consulting Radiologist

 Dr. Sunita Shewale Consulting Radiologist MBBS, DMRE Date: 10-May-2024 10:34:39	
---	--

Age: 26 Years
Gender: Male

Vent rate 93 bpm
PR interval 136 ms
QRS Duration 92 ms
QT/QTc Interval 344/402 ms
P/QRS/T Axes 54/66/17 deg
QTc: Hodges

Sinus rhythm
Normal ECG

Unconfirmed Diagnosis

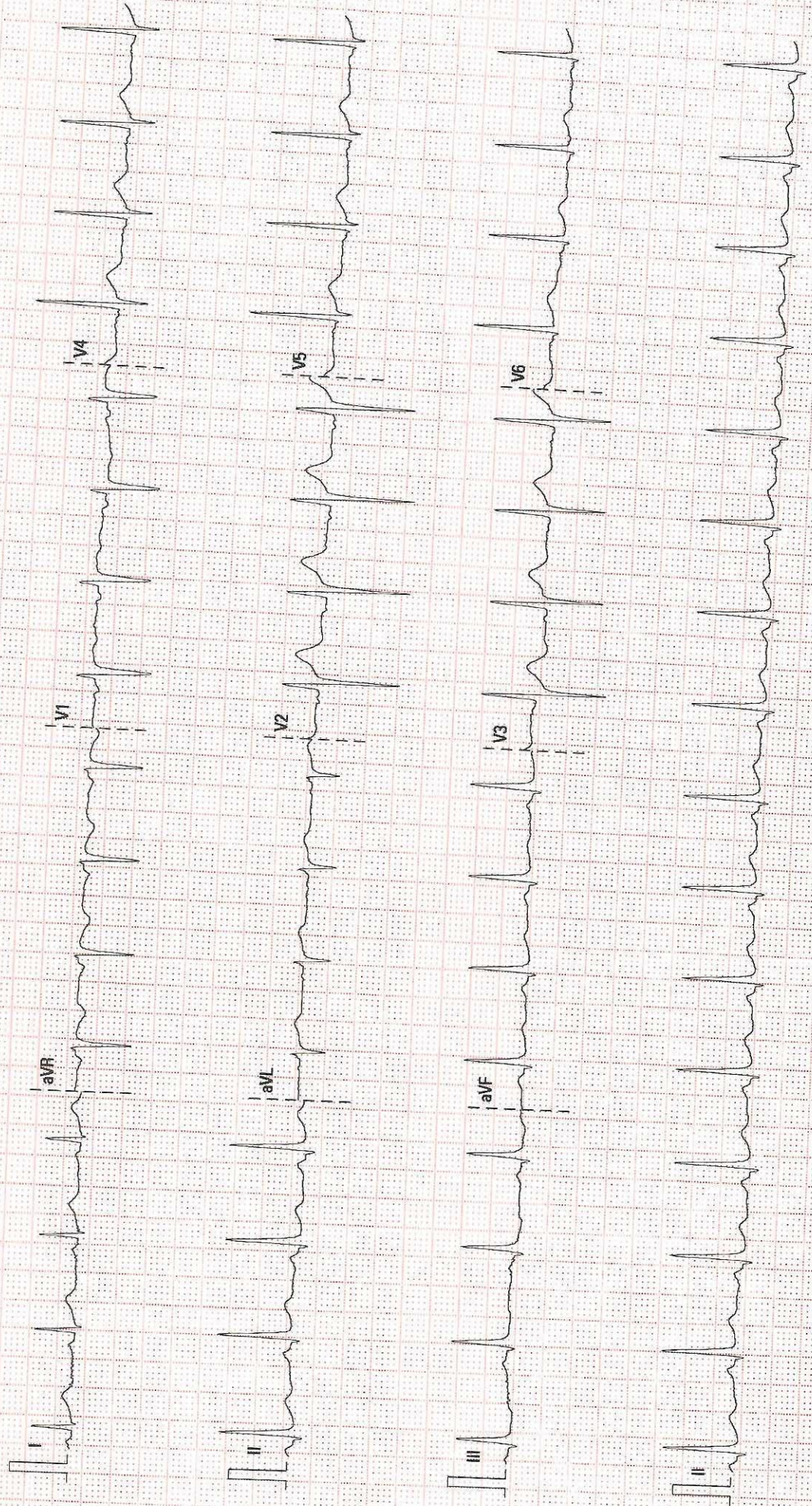

25 mm/s 10 mm/mV 50 Hz BDR 35 Hz



Mediwheel
...Your wellness partner

Arcofemi Healthcare Pvt Ltd

(Formerly known as Arcofemi Healthcare Ltd)

F-701A, Lado Sarai, Mehrauli, New Delhi - 110030

Email: wellness@mediwheel.in, Website: www.mediwheel.in

Tel: +91-11-41195959, Fax: +91-11-29523020

CIN: U24240DL2011PTC216307

MEDICAL FITNESS CERTIFICATE

(To be signed by a registered medical practitioner holding a Medical degree)

This is to certify that **Mr. Shubham Pankaj Karvande** aged, **26yr**. Based on the examination, I certify that he is in good mental and physical health and it is free from any physical defects such as deafness, colour blindness, and any chronic or contagious diseases.

Place: **Pune**

Date: 10/05/2024

Dr. Nitesh Kumar
MBBS

Nitesh BCMA 47093

Name & Signature of

Medical officer